

SRI SAI VIJAYA DIAGNOSTICS



Dr. S. Bharath Kumar
M.B.B.S., DMRD.
Radiologist & Sonologist

Tel. : 040-2720 7360

Cell : 9959945618

FACILITIES : DIGITAL X-RAY 300mA, X-RAY OPG | ULTRA SOUND COLOUR DOPPLER 2D ECHO | TMT | ENDOSCOPY PFT
COMPUTERISED ECG | COMPUTERISED LAB | PATHOLOGY | BIOCHEMISTRY | SEROLOGY | MICROBIOLOGY | HORMONAL ASSAYS

Patient Name MRS.AMARAVATHI..... Age 24 Years..... Sex female.....

Ref. by Dr. ANITHA NURSING HOME..... ID No. 8031..... Date 06-11-2020.....

ULTRA SOUND - ABDOMEN

20079321,



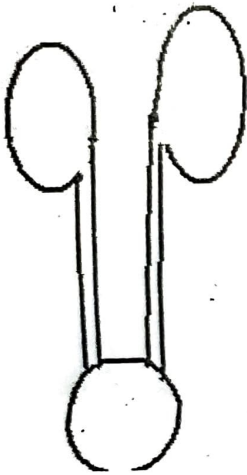

LIVER Normal in size and texture. No focal lesion.
No IHBD. PV and CBD is normal.
GALL BLADDER Well distended. No Gall Stones.
PANCREAS Normal in size and texture. No focal lesion.
SPLEEN Normal in size and texture. No focal lesion.
KIDNEYS R.K : 94 X 35 mm L.K : 97 X 38 mm Normal in size and texture.
No E/O Calculi. No E/O Hydronephrosis
URINARY BLADDER Well distended. No Calculi. No Mass lesion.
UTERUS & OVARIES INTRAUTERINE VIABLE FETUS OF CRL 87 mm
CORRESPONDING TO 14 WKS 5 DAYS, FHR 178 BPM,
PLACENTA ANT WELL AWAY, NASAL BONE +,
NUCHAL THICKNESS 1.2 mm, CERVIX NORMAL, NO
ADNEXAL PATHALOGY
NO ASCITIS
NO PLEURAL EFFUSION
NO BOWEL MASS.
NO LYMPHADENOPATHY

IMPRESSION : INTRAUTERINE VIABLE FETUS OF CRL 87 mm
CORRESPONDING TO 14 WKS 5 DAYS
EDD 02/05/2021, RESCAN BEFORE 6 WKS
IMAGES ON BACK SIDE

Please correlate Clinically and with further investigation. Only referring doctor should discuss. This is only our impression not for medicolegal purpose.

Dr.S.Bharath Kumar
M.B.B.S. D.M.R.D.

Consultant Sonologist & Radiologist

Note : This is only impression not a final diagnosis Please correlate clinically & with Further Investigations not for medico legal purpose.

Address : Monday Market Lane, Opp. BSNL Office, Berappagadda, Uppal, Hyderabad. T.S. Cell : 99599 45618 | Ph : 040-2720 7360
Email : ssvdiagnostics@gmail.com Website : www.ssvdiagnostics.com