

**GUPTA HOSPITALS**  
**SRI SRINIVASA SCAN CENTRE**  
**S.V. Deluxe Road, Piler. Phone: 240537,244433**

|                     |                        |                   |                   |
|---------------------|------------------------|-------------------|-------------------|
| <b>Patient name</b> | Mrs. L.LAKSHMI SUKANYA | <b>Age/Sex</b>    | 22 Years / Female |
| <b>Patient ID</b>   | VS8804767-21-03-20-10  | <b>Visit No</b>   | 1                 |
| <b>Referred by</b>  | Dr. MAMATHA LAKSHMI    | <b>Visit Date</b> | 20/03/2021        |
| <b>LMPDate</b>      | Unknown                | <b>C-EDD</b>      | 21/07/2021        |

**OB - 2/3 Trimester Scan Report**

Real time B-mode ultrasonography of gravid uterus done.

Route: Transabdominal

Single intrauterine gestation

**Fetus**

**Survey**

Presentation - Cephalic

Placenta - Posterior Uppерsegment

Liquor - Adequate

Single pocket = 6

Umbilical cord - Two arteries and one vein

Fetal activity present

Cardiac activity present

Fetal heart rate - 146 bpm

DOB → 01/12/1998  
 WF → 65 kg

**Fetal Biometry**



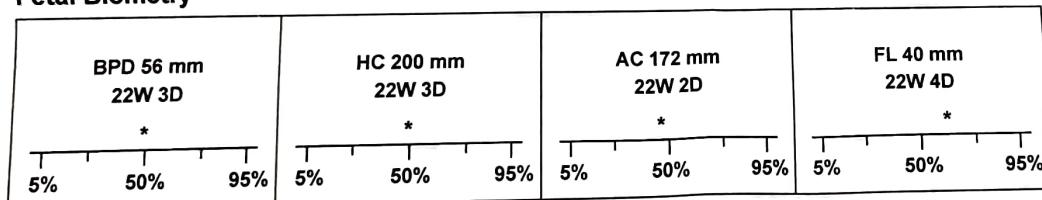

Estimated fetal weight according to BPД, AC :- 522 + / - 52.2 FL, AC :- 516 + / - 51.6 BPД, HC, AC, FL :- 508 + / - 50.8 gms.

**Fetal Anatomy**

**Head**

Midline falk seen.

Both lateral ventricles appeared normal.

Posterior fossa appeared normal.

No identifiable intracranial lesion seen.

7/10/26/25

**Neck**

Fetal neck appeared normal.

**Spine**

Entire spine visualised in longitudinal and transverse axis.

Vertebrae and spinal canal appeared normal.

**Face**

Fetal face seen in the coronal and profile views.

Both orbits, nose and mouth appeared normal.

**Thorax**

Both lungs seen.

No evidence of pleural or pericardial effusion.

No evidence of SOL in the thorax.