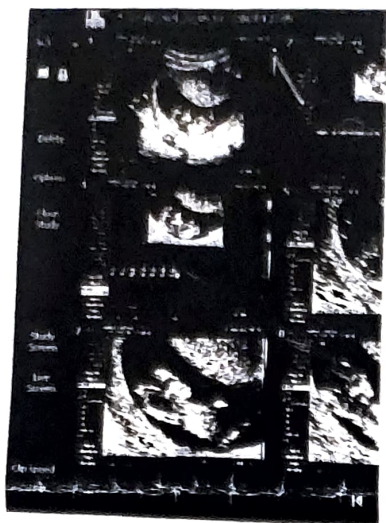




HOSPITAL

Depot, Hyderabad - 500 039 Phone : 27208000

Mamatha Age 30y Sex F
Date 22/2/202

ULTRASONOGRAPHY

s seen

Yolk sac seen ✓

Fetal node seen ✓

Cardiac activity seen, regular ✓

FHR- 160 BPM

CRL Corresponds to 11w6D
CRL - 45.5 mm

Bilateral adnexal regions appear normal

Corpus Luteum seen

N.T - 0.6 mm -

IMPRESSION:

Single live fetus of 11w6D ± 9D.

RADIOLOGIST

SONOLOGIST