

Patient Name	: Mr. T.NARASIAH	Reg. No.	: 00012107250014
Age and Sex	: 32 Yrs / Male	PCC Code	: PCL-AP-146
Referring Doctor	: DR.A.RAMA DEVI	Sample Drawn Date	: 24-Jul-2021 12:10 PM
Referring Customer	: N/A	Registration Date	: 25-Jul-2021 11:23 AM
Vial ID	: K1484922	Report Date	: 07-Aug-2021 01:18 PM
Sample Type	: WB-Sodium Heparin	Report Status	: Final Report
Client Address	: Santhapeta, Opp.Ratna Mahal theatre, Ongole		

CYTOGENETICS

Chromosomal Analysis- Blood

CYTOGENETICS NUMBER	PCL/CG/1852/2021
CLINICAL HISTORY	-
NO OF CELLS SCORED	20
NO OF METAPHASES ANALYZED	20
NO OF METAPHASES KARYOTYPED	05
BANDING METHOD	GTG Banding
BAND RESOLUTION	550
KARYOTYPE (ISCN-2016)	46,XY[20]
DIAGNOSIS	Normal Male Karyotype
INTERPRETATION	Cytogenetic analysis of PHA stimulated peripheral blood lymphocytes revealed a Normal Male Karyotype without any structural or numerical chromosome abnormalities.
	-

K. K. Durga

DR. KANAKADURGA K
Ph.D GENETICS

Patient Name	: Mr. T.NARASIAH	Reg. No.	: 00012107250014
Age and Sex	: 32 Yrs / Male	PCC Code	: PCL-AP-146
Referring Doctor	: DR.A.RAMA DEVI	Sample Drawn Date	: 24-Jul-2021 12:10 PM
Referring Customer	: N/A	Registration Date	: 25-Jul-2021 11:23 AM
Vial ID	: K1484922	Report Date	: 07-Aug-2021 01:18 PM
Sample Type	: WB-Sodium Heparin	Report Status	: Final Report
Client Address	: Santhapeta, Opp.Ratna Mahal theatre, Ongole		

CYTOGENETICS



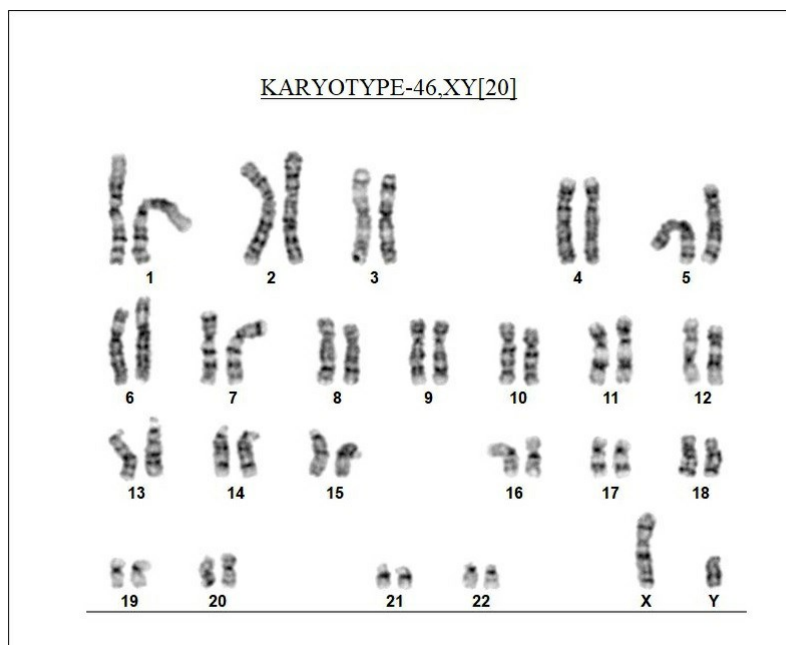

Correlate Clinically.

*** End Of Report ***



K. K. Durga

DR. KANAKADURGA K
PH.D GENETICS