

Patient name	Mrs. P.MADHURI	Age/Sex	26 Years / Female
Patient ID	GSS174	Visit No	2
Referred by	Dr. K.SOUMYA REDDY	Visit Date	08/11/2021
LMP Date	Unknown	ET Date: 16/08/2021	User EDD: 09/05/2022[14W]

Fetus B

Survey

Placenta : Anterior
Fetal activity : Fetal activity present
Cardiac activity : Cardiac activity present
Fetal heart rate - 151 bpm

Biometry(Mediscan)



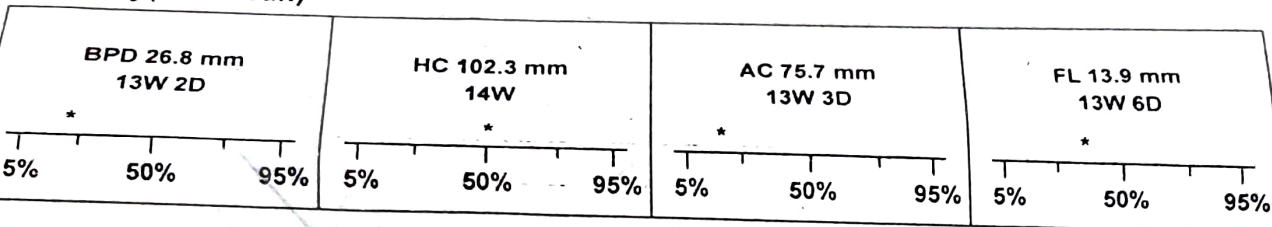

RL - 80.8 mm(13W 6D)

neuploidy Markers

nasal Bone : Present
Nuchal translucency : 1.3 mm Normal.
Ductus venosus : Normal flow.
Tricuspid regurgitation : NO TRICUSPID REGURGITATION.

22647313

Impression

Dichorionic Diamniotic Twin gestation corresponding to a gestational age of 14 Weeks

Fetus A,B - Intrauterine

Gestational age assigned by as per ET Date (16/08/2021)

User EDD 09/05/2022

Fetus - A

Placenta - Posterior

Fetus - B

Placenta - Anterior

CRL discordancy :

Fetus A - 8%

ADVISE:Double marker blood test

If FTS screening is positive, report to us at the earliest.

If FTS screening is negative suggested TIFFA SCAN at 18-19 weeks(8th dece to 15th dece)