

Dr. Varsha Sonkusare

M.B.B.S., M.D. (OBGY. & GYN.)

Consulting Gynaecologist & Obstetrician
Registration No. 88729

OPD Timings : Morning 10.00 to 01.00
Evening 06.00 to 08.00
Sunday : By Appointment Only

aadi clinic
exclusive mother care centre

- Pre Conceptional Counseling ● Menopause Counseling
- & Art of Living Family Planning ● Ante Natal Check-up
- Infertility Check-up

1/3/2022

Dear Pathologist,

Kindly do 'DOUBLE MARKER'

Test of MRS. NEHA PANKAJ KADU.

DOB : 06/4/1987

Ht : 157 cms.

Wt : 81.1 kgs

Δ - G4A2P1L

1st - FTCS male child 10 yrs old
A son

2 MTPs of 5 wks & 6 weeks gest.

IVth - P-P

Barcode - 23274118

Spontaneous conception

Singleton pregnancy.

Family H/o - NO H/o Down's

Syndrome.

No H/o consanguineous marriage

No H/o PKU / GDM / Sickle cell
disease

LMP - 4/12/2021

GA - 12.3 wks.

On USG - CRL - 53 mm
NT - 0.7 mm

Varsha
DR. VARSHA SONKUSARE
M.B.B.S., M.D
Reg. No. 88729

AADI CLINIC

G-3, GAJANAN APPT.-II PLOT NO. 1 WANJARI NAGAR NAGPUR.

1 Mar , 22

Name : MRS. NEHA PANKAJ KADU , Age : 33 Y / F
Ref.by : Dr. SELF

OBSTETRIC SONOGRAPHY

The real time, B mode, gray scale sonography of gravid uterus was performed with 3.5 Mhz Convex sector probes.

L.M.P. - 04/ 12/ 2021.

E.D.D - 09/09/ 2022.

Menst. age - 12.3 weeks .

A single intrauterine gestational sac seen .

The foetal cardiac pulsations are present, 168 b/m.

The C.R.L. is 53 mm. corresponding to 12 wks.

The nuchal thickness is 0.7 mm which is normal for the age.

Placenta anterior, low lying.

The internal os is closed.

No adnexal mass is seen.

**IMPRESSION : SINGLE, LIVE, INTRAUTERINE
GESTATION OF 12 WEEKS.
NT - 0.7 MM.**



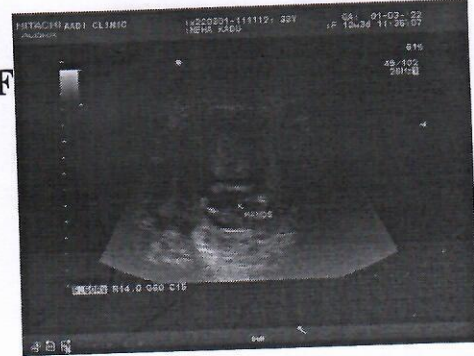

Varsha
DR. VARSHA SONKUSARE (M.D)

DR. VARSHA SONKUSARE
M.B.B.S., M.D
Reg. No. 88729

Barcode -

23274118