

SAI NEHA HOSPITAL

NEAR HERITAGE FRESH, HDFC BANK LANE, BOTANICAL GARDEN ROAD, KONDAPUR, HYD.

Name..... Mr. Tushara Age..... 27Y Sex..... F Date..... 23/2/22

Ref. By: Dr. Dr. Sridevi. A

EARLY PREGNANCY SCAN

Single intrauterine gestational sac measures 36 X 25 mm

Yolk sac measures 8 mm

Fetal node seen

CrownRumpLength (CRL) measure 5.3 mm at 6w 1d

Fetal Heart rate absent

EDD..... -

B/L Ovaries (2)

Impression : Mixed Abortion

Disclaimer: I, Dr.Sridevi Declare that while conducting ultrasound of Ms/Mrs.
Tushara neither detected nor disclosed the fetal gender
to anybody in any manner


Dr. Sridevi MS (OBG)
Reg No: 47841

SonoScape

S&I NEMO HEALTH CARE

ID:

00/MI:M.2/M.M

29-02-2022
17:54/5:11

FFC 64 FREQ 4.577.5
CSC 4 PERSISTA
GAIN 205 FNR 702
D1 : 30.2mm
D2 : 25.8mm



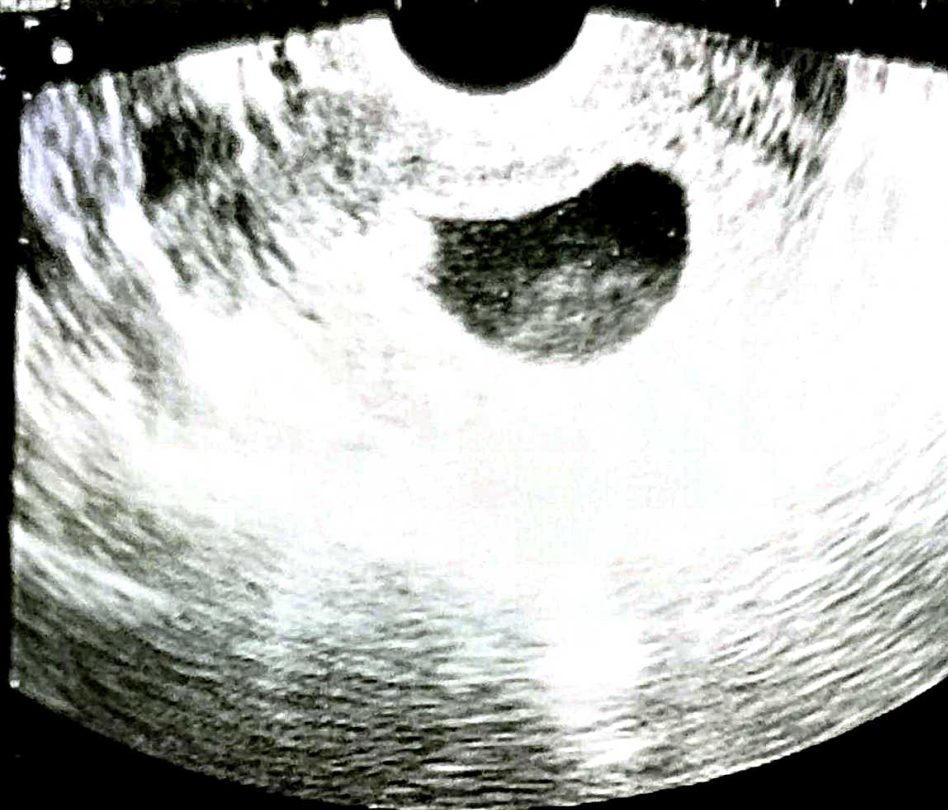

Depth 97mm

511/512

Distance: [Set] set START point



SonoScape

S&I NEMO HEALTH CARE

ID:

604 UNEVOYN 98.0°C 29-02-2022
00/MI:M.2/M.M 17:54/5:11

FFC 64 FREQ 4.577.5
CSC 4 PERSISTA
GAIN 205 FNR 702
D1 : 30.2mm



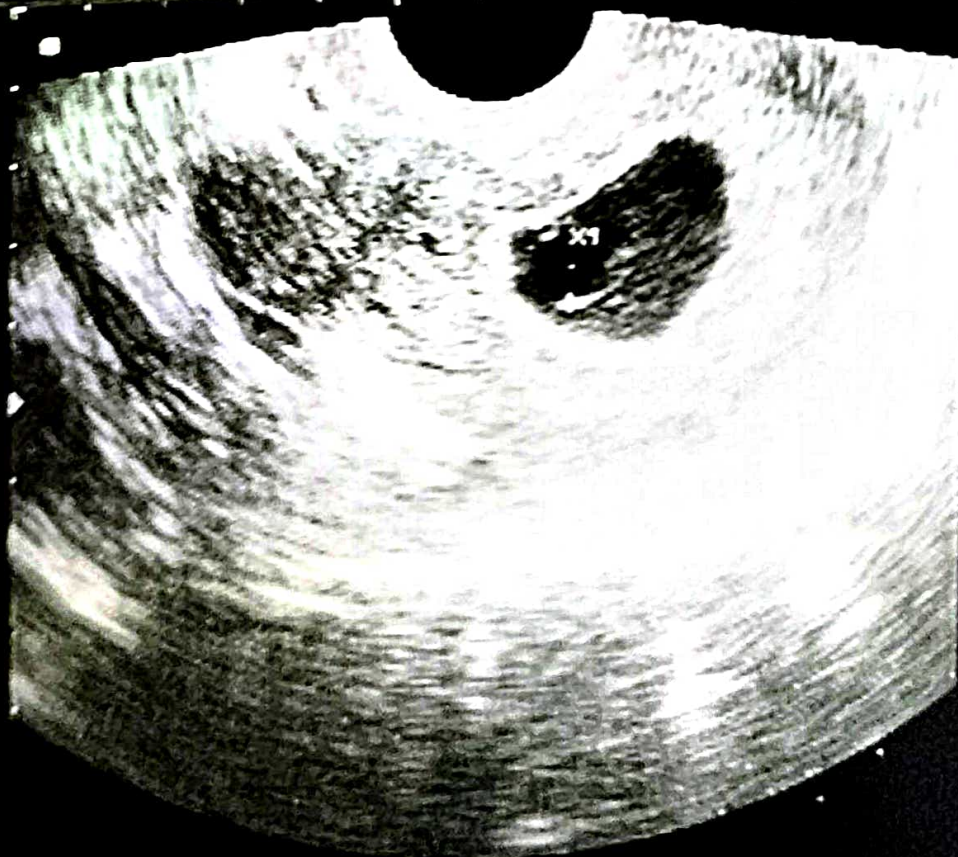

Depth 97mm

511/512

Distance: [Set] set START point



23/2/22

BP = 100/70 mmHg

wt = 61.1 Kgs

Temp = (N)

Ms. Tushara , 27/F

G₂ A₁

LMP - 17/12/21

POG - 9+5 w.

c/o confinement.

O/E :

palpable

P/A - soft.

ⓧ

USA - Mixed Abortion

APLA screening

Couple - Karyotyping

Advice -

5 & E.

O + Ve.

HIV

HBsAg

VDRL

HCV

BT, CT.

ⓧ