

NAJAM

Digital X-Ray & Sonography Center

Dr. Arshiya Ahmed

M.B.B.S., D.M.R.E. (Mumbai)
Consultant Radiologist & Sonologist
Mob. 7447447886

Name : MRS. ROZINA MUDASSIR ANSARI

Ref By: Dr. SONAL VASNIK

Age/Sex :22 YEARS/F

Date :12 Apr 2022

NT Scan Report

LMP:29 /12/2021

GA(LMP):14 WK 6D

EDD (LMP):05/10/2022

Single live intrauterine gestation.

Fetus Survey

Placenta - developing anteriorly.

Liquor - normal.

Fetal activity present.

Cardiac activity present. FHR=164bpm.

Foetal biometry:

CRL= 83mm = 14WKS 1D

BPD = 29mm = 14WKS 3D

HC = 10mm = 14WKS 4D

AC = 84mm = 14WKS 0D

FL = 15mm = 14WKS 2D

GA(USG):14 WK 2D

EDD(USG):09/10/2022

Aneuploidy Markers

Nasal Bone - seen, 3.9mm

Nuchal translucency - 1.5mm within normal limits.

Ductus venosus - normal flow (PI-0.98)

Maternal

Internal os closed. Cervix measured - 3.3cms

Right uterine PI: 1.4

Left uterine PI: 0.7

Mean PI: 1.1

Barcode - 23319691

IMPRESSION:

Single live intrauterine gestation corresponding to gestational age of 14wks 2days.

- Menstrual age is 14wks 6days.
- Nuchal translucency is normal.

Adv: anomaly scan.

All congenital anomalies may not be detected on USG.

I, Dr. Arshiya Ahmed declare that I have neither detected nor disclosed the sex of the fetus to anybody.

THIS REPORT IS NOT FOR MEDICO LEGAL PURPOSE.

Dr. Arshiya Ahmed
(CONSULTANT RADIOLOGIST)

Plot No. 5, Ground Floor, Beside Reliance Jio Digital, Opp. Kudrat Plaza, Jafar Nagar Square, Nagpur.
Timing : Mor. 10 a.m. to 3 p.m. Eve. 7 p.m. to 9 p.m. (On Call with Prior Appointment) Sunday : 11 a.m. to 1 p.m.

Azad Nagar, Nai Basti Road, Teka, Nagpur. Timing : Eve. 6 : 30 p.m. to 9 : 30 p.m. Sunday : Closed



VISION

DIAGNOSTIC IMAGING CLINIC

X-RAY, 4D SONOGRAPHY & 2D ECHO

**HIGH RESOLUTION PHILIPS HD 11 4D
COLOUR DOPPLER & SONOGRAPHY MACHINE**

PNDT Reg No.: 22/2012



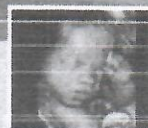

Dr. Avinash O. Kamble

M.B.B.S., D.M.R.D.
Consultant Radiologist & Sonologist
Ex. A. Lect., GMC. NAGPUR.
Reg. No.: 077611



FACILITY AVAILABLE

- ❖ Digital Colour Doppler
- ❖ 4D Ultrasonography
- ❖ Digital Ultrasonography
- ❖ All Part Sonography
- ❖ Trans Rectal Ultrasonography
- ❖ Fetal Echo
- ❖ Digital X-Ray
- ❖ HSG
- ❖ Urography
- ❖ Barium Studies
- ❖ USG Guided Biopsy/FNAC
- ❖ Trans Vaginal 4D Ultrasonography
- ❖ USG Guided Pleural Fluid aspiration
- ❖ USG Guided Ascitic Fluid aspiration
- ❖ USG Guided liver abscess aspiration

**4D / OBST USG
4D TVS USG**

Pt: Mrs.Rozina Tarannum Mohammad Mudassir.

Ref: Dr.Sonal Vasnik MBBS, DGO.

10/02/22

OBSTETRIC SONOGRAPHY REPORT

GA/LMP: 29/12/2021.

Single gestational sac is seen in the uterus.

Fetal pole is absent

Maturity: Gs: 0.9cm.

Corresponding to 05--06weeks.

Internal os is closed.

Opinion: Single Early Pregnancy of Maturity 05—06 weeks.

I, Dr. Sonal Vasnik declare that while undergoing Ultrasonography/image scanning on patient Mrs.Rozina Tarannum Mohammad Mudassir, I have neither detected nor disclosed the sex of her fetus to anybody in any manner.



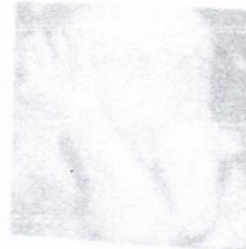

S. Vasnik

DR. SONAL VASNIK
MBBS, DGO
Obs & Gynaecologist
Reg.No.2007/0310330



Pt's name → Rozina Tanuam muddasion

5/1/22

Age 22y

wt - 60kgs

MB - 29/12/21

overdue by 6 days

MC 3 wks

primi

DOB - 16/04/1999

Pallon ⊕

f - ⊕

AF - 110/70 wks

f/A - soft



f

Tab Dg

100mg

Tab susten

100mg
1mm

- Mother's medicine's freedom
x 1 wks

- Tab Rوتين

x 3 d
1mm

UPT +ve

According to pt.

Adv -

CBC

Ⓟ

उपलब्ध सुविधाएँ । प्रसूती पूर्व जाँच । हायरिस्क प्रेगनन्सी व प्रसूती । सीझेरियन सर्जरी । सर्व गायनीक ऑपरेशन्स । हिस्टेरेक्टॉमी व अन्य ।
वैध्यत्व निवारण जाँच व उपचार । लेप्रोस्कोपिक सर्जरी । दुर्बल द्वारा सभी प्रकार की शस्त्रक्रिया । कुटुंब नियोजन सलाह ।
नरल सर्जरी । बवासिर, भंगदर Piles & Fishula । हर्निया/हायड्रोसिल । अपेंडीक्स व पित्ताशय की गांठ का आपरेशन ।
कैंसर निदान व उपचार । कीडनी, पथरी व प्रोस्टेट ग्रंथी का इलाज । एक्सरे, अक्सीडेंटल केअर, स्पाईनल शस्त्रक्रिया

भारतीय विशिष्ट ओळख प्राधिकरण
भारत सरकार
Unique Identification Authority of India
Government of India

नोंदविण्याचा क्रमांक / Enrollment No 1104/10039/02731

To,
रोज़ीना तरनुम अहमद हुसैन
Rozina Tarannum Ahmad Husain
W/O Ahmad Husain
NEAR KABRASTAN PLOT NO. 1577-C YOGI ARVIND
NAGAR SARVARABAD
Uppalwadi S.C
Nagpur
Maharashtra 440026
9021787913

Ref: 160 / 15E / 318110 / 319200 / P



UE472521917IN



आपला आधार क्रमांक / Your Aadhaar No. :

5657 9523 0024

आधार — सामान्य माणसाचा अधिकार



भारत सरकार
GOVERNMENT OF INDIA

रोज़ीना तरनुम अहमद हुसैन
Rozina Tarannum Ahmad Husain

वडील : अहमद हुसैन
Father : Ahmad Husain

जन्म वर्ष / Year of Birth : 1999

स्त्री / Female



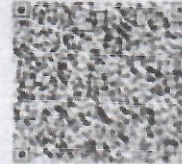

5657 9523 0024

आधार — सामान्य माणसाचा अधिकार