

Vaishali

Primi gwicdays - Pos.

out - 26/1/22

EM - 2/11/22

8

Adv

T. Polinate 100

- NT abs start
after a week
(10 days)

T. suspenSR

200mg BD

- oral Marker

Done ✓



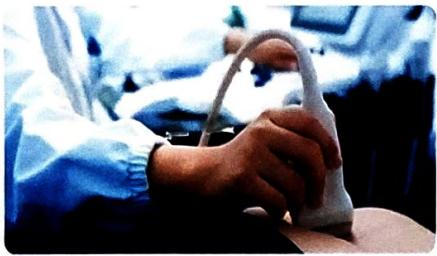

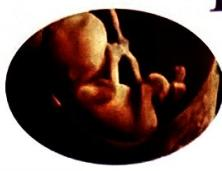

DR. RAHIL KUMAR SHARMA

MBBS, DMRD, DNB (Radiodiagnosis) Delhi
Consultant Radiologist
Reg. No. MPMC-13257

SPECIALIST IN - ♦ 3D, 4D, SONOGRAPHY ♦ COLOR DOPPLER ♦ CT SCAN ♦ MRI SCAN ♦ DIGITAL X-RAY

NAME	VAISHALI RAKESH	AGE / SEX	28 YRS/F
REFERRED BY	DR SHIKHA SONKER	DATE	25-04-2022

Thanks for the reference

USG OBSTETRICS SCAN

LMP- 26-01-2022

Gestational Age by LMP- 12W5D

EDD by LMP- 02-11-2022

EDD by USG- 28-10-2022

Gestational Age by USG- 13W3D

There is a single live foetus with normal cardiac activity. FHR= 154 beats per minute.

Placenta is posterior in location and shows grade 0 maturity.

Liquor is adequate for the gestational age.

Fetal parameters:

CRL 7.3 cms Corresponding to 13 weeks 3 days

No evidence of perigestational bleed seen.

Bilateral adnexae appears normal.

Internal OS is closed, with cervical length = 4.5 cms.

Nuchal translucency is visualized in the sagittal view and measures ~ 1.5 mm (within normal limits.)

No obvious evidence of cystic lesion noted in the neck region.

Nasal bone:- Visualised

Fetal anatomy: Skull/brain appears normal, spine appears normal, stomach visible, bladder visible.

IMPRESSION:

- SINGLE LIVE INTRA UTERINE FETUS OF GESTATIONAL AGE 13 WKS, 3 DAYS.**

(Needs clinical correlation and follow-up)

I have neither detected nor disclosed sex of the fetus to anyone

DR RAHIL KUMAR SHARMA
CONSULTANT RADIOLOGIST

Solitary Radiological Investigation Never Confirms the Final Diagnosis of a Disease, But is Meant to Assist Referring Doctor to Have an Idea of Disease process, if any. So this Report Should be Correlated Clinically and/or other Investigations.

DR RAHIL KUMAR SHARMA
MBBS, DMRD, DNB (Radiodiagnosis)
Reg. No. MPMC-13257

SHRIRAM ULTRASOUND, AASHIRWAD HOSPITAL

Near Kherapati Mata Mandir, Khari Phatak Road, Vidisha (M.P.) Ph. : 07592-406153, Mob. : 6268594825

