



# WADI SCAN

Advance Sonography center  
ULTRASOUND & COLOUR DOPPLER

Dr. Shipra Borkar (Katkar)

M.B.B.S., D.M.R.D., D.N.B.

Registration No. 2012/06/1943

Dr. Kamlesh Bagde

M.B.B.S., M.D.

Registration No. 2002/07/2629

Shop No.9, Near Pushpalata Jewellers, Nidhi Palace, Below IDBI & AXIS Bank ATM, Amravati Road, Datta Wadi, Nagpur. 9371590150 / 8237835833

## USG- OBSTETRIC CONGENITAL ANOMALY SCAN

NAME OF PATIENT : MRS. ASHWINI NIMBHORKAR

DATE : 03/05/2022

AGE : 26Y/F

REF. BY : DR. VIDYA SUTAONE

LMP	10/12/2021	MENTRUAL AGE	20 weeks 4 days
-----	------------	--------------	-----------------

Single live intrauterine fetus by **cephalic presentation at present.**

Fetal body movements & cardiac activity appear normal.

Fetal heart rate- 150 bpm regular and normal.

### FETAL BIOMETRY:

	BPD	HC	AC	FL
MM	45	172	147	31
WK/D	19W 5D	19W 5D	20W 0D	19W 5D
Sonic GA Age	19 weeks 5 days			
Sonic EDD	22/09/2022			
EDD (LMP)	16/09/2022			
Sonic foetal weight	338 gm			

DOB-12/11/1995  
Wt 55 kg.  
height- 5.2 feet

~~23369109~~

~~23369109~~

**LIMBS** - All four limbs appears to be normal no obvious demonstrable polydactyly/syndactyly.

### HEART -

Heart is four chambered.

LVOT and RVOT appear to be normal.

Suggested dedicated fetal echo for detail evaluation.

### BRAIN -

Brain parenchyma and ventricles appears normal.

Posterior fossa and cerebellum appears normal.

Thalamus appears normal.

Cisterna magna appears normal (3 mm). Cavum septum pellucidum is visualized.

Corpus callosum appears normal.

Cerebellum diameter appears normal.

**LUNG** - Lungs appear normal, no obvious solid lesion.

23369109

PTO

Dr. Kamlesh Bagde

M.B.B.S., M.D.

(Consultant Sonologist & Radiologist)

M.: 88306 54348



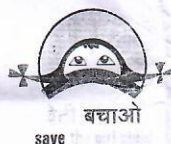

Dr. Shipra Borkar (Katkar)

M.B.B.S., D.M.R.D., D.N.B.

(Consultant Sonologist & Radiologist)

M.: 70834 02284

Radiological impressions are merely an opinion & not the final diagnosis, as they are based on available imaging findings. This report is not an evidence for medico-legal purpose.



# WADI SCAN

Advance Sonography center  
ULTRASOUND & COLOUR DOPPLER

Dr. Shipra Borkar (Katkar)

MBBS, DMRD, DNB

Registration No. 2012/06/1943

Dr. Kamlesh Bagde

MBBS, MD

Registration No. 2002/07/2629

Shop No.9, Near Pushpalata Jewellers, Nidhi Palace, Below IDBI & AXIS Bank ATM, Amravati Road, Datta Wadi, Nagpur. 9371590150 / 8237835833

## ABDOMEN -

Liver appears normal. Gall bladder visualized.  
Bilateral kidneys visualized. Urinary bladder is visualized.  
Fundic bubble visualized.  
Bowel loops are not dilated.  
Anterior abdominal wall appears normal.

23369109

## FACE -

Face is visualized in en face only due to unfavorable position.  
Lips visualized with no obvious cleft lip. Nasal bone visualized.  
Eyes with bilateral lens visualized.

## SPINE -

No obvious spinal abnormalities noted.

## DIAPHRAGM -

Diaphragm visualized and no obvious abnormality noted.

## UMBILICAL CORD -

Three vessel (two arteries one vein) umbilical cord seen with normal cord insertion.  
Overall fetal profile is satisfactory.

**Placenta** - anterior wall, grade I maturity, 4.3 cm from internal os. No focal lesion, no retro placental clot.

Liquor is adequate for gestational age

Cervical length 3.1 cm & internal OS is normal appearing.

## IMPRESSION: OBSTETRIC Sonography study reveals -

- Single live intrauterine fetus of sonic AGA 19 weeks 5 days near corresponding with menstrual age.
- Low lying placenta at present scan.
- No other sonographic abnormality noted at present scan for current fetal position and gestational age.
- Suggested clinical correlation, 4D scan and follow up.

I, Dr. Kamlesh Bagde declare that, while conducting ultrasonography, on above patient, have neither detected nor disclosed the sex of the foetus to anybody in any manner.

Thanks for referral.

Note: All measurements including estimated foetal weight are subject to statistical variations. The gray scale 2D ultrasonography has its limitations and hence all congenital anomalies cannot be ruled out on this report alone and further evaluation is desirable.

Dr. Kamlesh Bagde

M.B.B.S., M.D.

Consultant Sonologist & Radiologist

A: 88306 54348



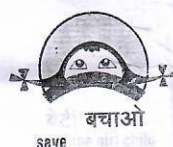

Dr. Shipra Borkar (Katkar)

M.B.B.S., D.M.R.D., D.N.B.

(Consultant Sonologist & Radiologist)

M.: 70834 02284