



Patient name	Mrs. DURGKAR SHWETA MRINAL	Age/Sex	24 Years / F
Patient ID	A2544/22	Visit No	1
Referred by	Dr. ADITI GULHANE	Visit Date	18/05/2022
LMP Date	19/02/2022	LMP EDD: 26/11/2022[12W 4D] | C-EDD: 05/12/2022[11W 2D]	

OB - First Trimester Scan Report

Indication(s)

NT SCAN

Real time B-mode ultrasonography of gravid uterus done.

Route: Transabdominal

Single intrauterine gestation

Maternal

Cervix measured 3.40 cms in length.

POLYCYSTIC OVARIES

Right uterine PI : 3.84.

Left uterine PI : 1.88.

Mean PI : 2.86 (above 99 centile)

Fetus

Survey

Placenta : ANTERIOR WALL, NOT LOW LYING
Liquor : ADEQUATE
Umbilical cord : Two arteries and one vein
Fetal activity : Fetal activity present
Cardiac activity : Cardiac activity present
Fetal heart rate - 169 bpm

23371715

Biometry(Hadlock)



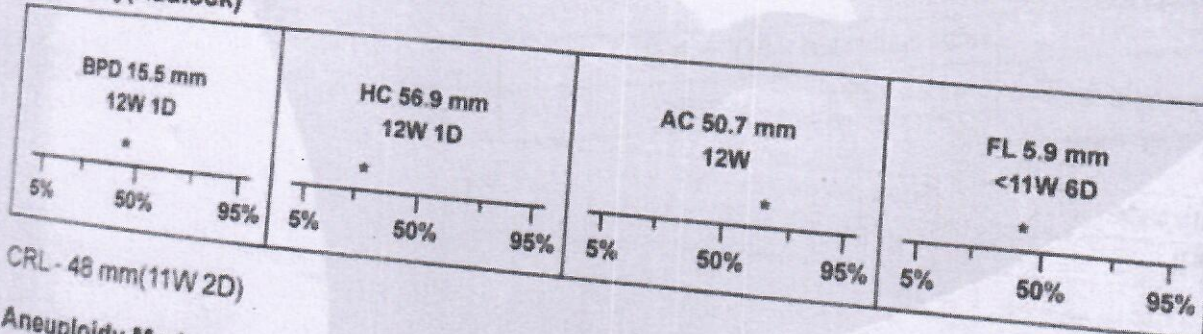

CRL - 48 mm (11W 2D)

Aneuploidy Markers

Nasal Bone : Seen
Nuchal translucency 0.8 mm (3RD CENTILE).
Ductus venosus : Normal flow.
Tricuspid regurgitation : No tricuspid regurgitation.

Please Turn over
(P.T.O).

Patient name	Mrs. DURGAKAR SHWETA	VISIT NO	1
Patient ID	A2544/22	Visit Date	18/05/20
Referred by	Dr. ADITI GULHANE		
LMP Date	19/02/2022	LMP EDD: 26/11/2022[12W 4D] | C-EDD: 05/12/2022[11W 2D]	

Fetal Anatomy

Head: normal, Neck: seen, Spine: seen, Face: seen, Heart: cardiac activity present, Abdomen: stomach seen, bladder visible, Extremities: visible

Head :Both lateral ventricles seen.

Face :Both orbits and premaxillary triangle seen.

Extremities :Both upper and lower limb seen.

Fetal doppler

Ductus Venosus PI : 0.95

Impression

Intrauterine gestation corresponding to a gestational age of 11 Weeks 2 Days

Gestational age assigned as per biometry (CRL)

Menstrual age 12 Weeks 4 Days

Corrected EDD 05-12-2022

Placenta - ANTERIOR WALL ,NOT LOW LYING

Liquor - ADEQUATE

DELAYED CONCEPTION

FETUS APPEARS APPROPRIATE FOR GESTATION

NO MAJOR ANOMALIES DETECTABLE BY ULTRASOUND ARE SEEN AT PRESENT.

MEAN UTERINE ARTERY PI IS ABOVE 95TH CENTILE - PREDICTOR OF PREECLAMPSIA

First trimester screening for Downs

Maternal age risk 1 in 1353

Fetus	Risk estimate - NT	Risk estimate - NT + NB
A	1 in 7959	1 in 26529


DR. UNNATI SHENDE
FETAL MEDICINE CONSULTANT

Disclaimer

I, DR UNNATI SHENDE, declare that while conducting ultrasonography on this patient, I have neither detected nor disclosed the sex of her fetus to anybody in any manner.
All congenital anomalies may not be detected due to technical difficulties related to position, fetal movements, reduced amniotic fluid, maternal factors.