



DR. JAPE'S

DIGITAL X-RAY, SONOGRAPHY & COLOUR DOPPLER CLINIC

1st Floor, Chavan Compound Opp. Dena Bank, WHC Road, Dharampeth, Nagpur.

|(0712) 2530305

Dr. Damodar M. Jape

M.B.B.S (G.M.C., Nagpur),
D.M.R.D, M.D (Radio-Diagnosis) (Tata Memorial Hosp. Mumbai)
Consultant Radiologist & Sonologist

Date : 07/06/2022

Case No. : 19

Patient's Name : MRS. ROHINI GAIKWAD

Referred By : DR. MRS. AMRUTA PENDHARKAR M.B.B.S, D.G.O.

SONOGRAPHY EXAMINATION IN PREGNANCY

Single, live, intrauterine pregnancy is seen.

The CRL of the fetal pole measures 5.66 cms corresponding to the gestational age of 12 weeks and 3 days.

Fetal cardiac activity is well visualised and fetal heart rate is 153 beats/min.

No evidence of any subchorionic haemorrhage is seen.

Fetal nasal bone is seen.

Fetal nuchal translucency thickness measures 1.1 mms.

Fetal ductus venosus flow pattern is normal.

Internal os is closed.

Cervical length measures 3.41 cms.

Placenta is anterior and reaches internal os and shows grade 0 maturation.

Amniotic fluid is adequate.

IMPRESSION:

SINGLE, LIVE, INTRAUTERINE PREGNANCY OF APPROX. 12 WEEKS AND 3 DAYS
GESTATION IS SEEN.
PLACENTA IS ANTERIOR AND REACHES INTERNAL OS AND SHOWS GRADE 0
MATURATION.
AMNIOTIC FLUID IS ADEQUATE.

DOB - 1/July/1995

Weight - 47 Kg

Height - 5'2

LMP - 9 Months.

23372063


Dr. Damodar M. Jape

D.M.R.D., M.D. (Mumbai)



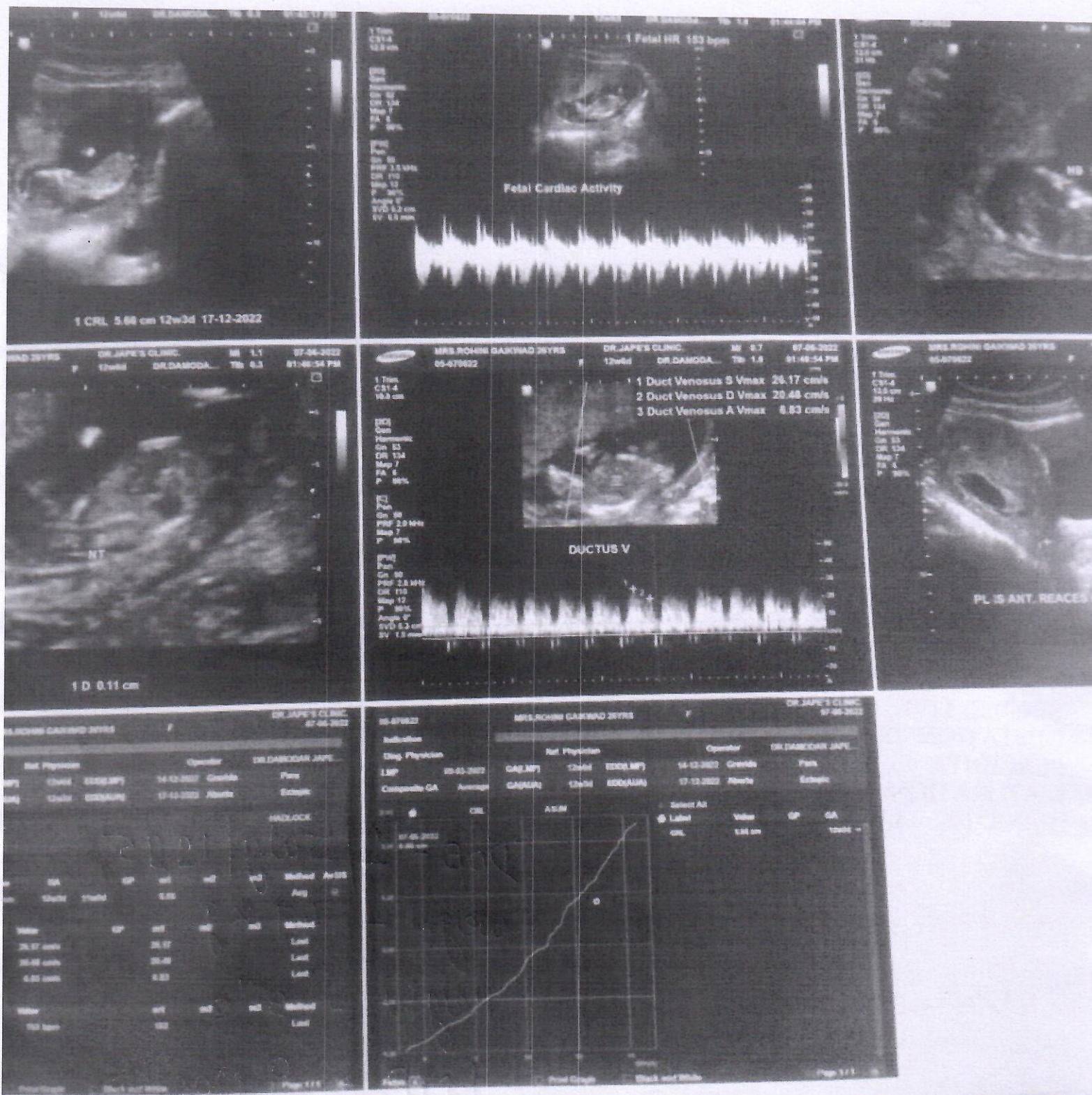

Edo.2022