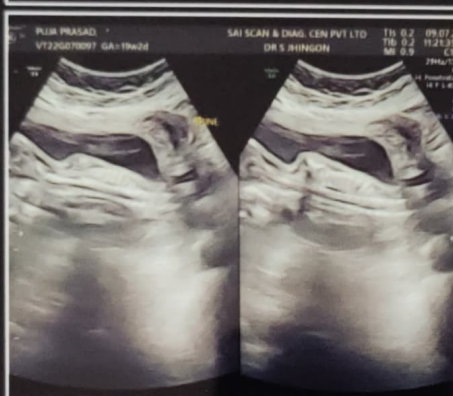
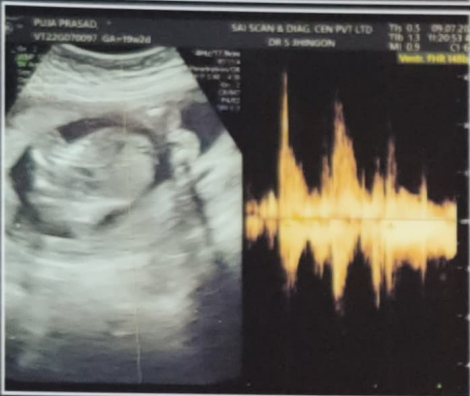
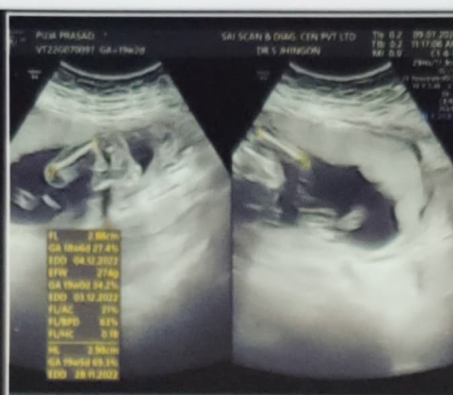




Regd. No. : VT22G070097



Regd. Date : 7-Jul-2022 6:10 pm

Patient : Mrs. PUJA PRASAD (202207070062)

Age/Sex : 31 Years/F

Address : D/O UMA SHANKAR PRASAD 43/44 ASHUTOSH MUKHERJEE L

Contact No. : 9038275906

Referred By : Dr. UMANG TRIPATHY

USG - PREGNANCY - FOETAL WELL BEING (ANOMALY SCAN)

GESTATIONAL AGE

L.M.P : 24-02-2022

GA (LMP) : 19 WEEKS 02 DAYS EDD : 01-12-2022

GA (USG) : 19 WEEKS 02 DAYS EDD : 01-12-2022

FETAL WEIGHT

274 GM

IMPRESSION :-

FETUS

Single

PRESENTATION

BREECH at the time of scan.

HEART

Cardiac pulsations normal. 4 chamber heart seen.

CRANIUM

Head appears normal.

Cerebellum and cisterns magna appear normal.

Ventricles are not dilated.

FACE

Both orbits are equidistant. Nasal bone and orbits appear normal..

Palate and Lips are normal.

ABDOMEN

Stomach bubble seen below the diaphragm on left .

Abdominal integrity intact. No echogenic bowel loops seen.

Three vessel cord seen.

Dr. DURGA CHARAN BESRA
MBBS, MD (RADIOLOGY)
CONSULTANT RADIOLOGIST



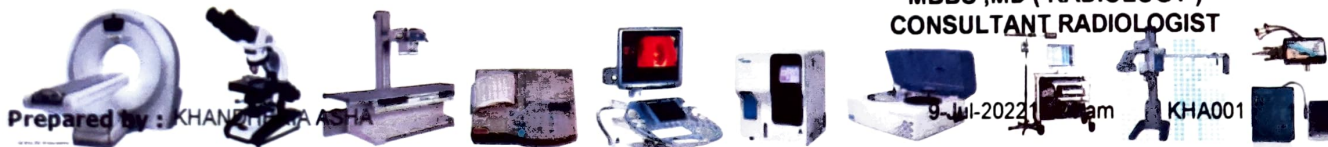

Prepared by : KHANDELIA ASHA

9-Jul-2022 11:04 am

KHA001



Sai Scan & Diagnostic Centre Pvt. Ltd.

(A Quality Trusted Centre)

E-mail : saiscanjsr@gmail.com // web:www.saiscan.com

Phone No. : 0657 2235667, 9102404804, 9102404810

Regd. No. : VT22G070097



Patient : Mrs. PUJA PRASAD (202207070062)

Regd. Date : 7-Jul-2022 6:10 pm

Address : D/O UMA SHANKAR PRASAD 43/44 ASHUTOSH MUKHERJEE L

Age/Sex : 31 Years/F

Referred By : Dr. UMANG TRIPATHY

Contact No. : 9038275906

KIDNEYS

Both kidneys are appear normal. No pyelectasis seen.

URINARY BLADDER

Appear normal.

SPINE

Appears normal. Overlying skin is intact. Nuchal fold is not thickened. (NF- 2.2 mm)

LIMBS

Fetal hands and arms are unremarkable.

Fetal limbs and feet do not show any abnormality.

LIQUOR

Adequate. AFI - 13.8 cm

PLACENTA

Anterior upper segment.

CERVICAL LENGTH

3.3 cm

Thanks for referral.

It is not valid for medico legal purpose. Images may change time to time. Every congenital anomaly cannot be detected on USG due to various technical difficulties and fetal positions.

Sex determination not done here.

Dr. DURGA CHARAN BESRA
MBBS, MD (RADIOLOGY)
CONSULTANT RADIOLOGIST



Prepared by : KHANDELIA ASHA

9-Jul-2022 6:10 pm

KHA001

160, Dhalbhum Road, Aambagan, Sakchi, Jamshedpur - 1

Obstetrics Report

Page 1/3

SAI SCAN & DIAG. CEN PVT LTI

Patient / Exam Information

Date of Exam: 09.07.2022

Patient ID: VT22G070097
Name: PUJA PRASAD
DOB, Age:
Sex: Female

Gravida:
Para:
AB:
Ectopic:
Fetus: 1

LMP: 24.02.2022 DOC:

EDD(LMP): 01.12.2022 GA(LMP): 19w2d

GA(AUA): 19w2d
EDD(AUA): 01.12.2022

Perf. Phys.: DR D C BESRA

Ref. Phys.:

DR UMANG
TRIPATHY

Sonographer

DR S JHINGTON

Comment: ANOMALY SCAN

Indication:

EFW (Hadlock)	Value	Range	Age	Range	GP (Hadlock)
AC/BPD/FL/HC	274g	± 40g	19w0d		34.2%

2D Measurements	AUA	Value	m1	m2	m3	Meth.	GP	GA
BPD (Hadlock)	☒	4.57 cm	4.57			last	72.6%	19w6d
OFD (HC)		5.54 cm	5.54			last		
HC (Hadlock)	☒	16.17 cm	16.17			last	27.2%	19w0d
AC (Hadlock)	☒	13.90 cm	13.90			last	45.9%	19w2d
FL (Hadlock)	☒	2.88 cm	2.88			last	27.4%	18w6d
HL (Jeanty)	☒	2.98 cm	2.98			last	69.3%	19w5d
Cereb (Hill)	☒	1.92 cm	1.92			last	24.2%	18w5d
NF		0.22 cm	0.22			last		

2D Measurements	Value	m1	m2	m3	m4	m5	m6	Meth.
AFI								
Q1	2.65 cm	2.65						last
Q2	3.19 cm	3.19						last
Q3	5.16 cm	5.16						last
Q4	2.85 cm	2.85						last
AFI	13.85 cm	13.85						

2D Calculations

Range

CI (BPD/OFD)	82%	(70 - 86%)
FL/AC	21%	(20 - 24%)
FL/BPD	63%	(GA: OOR)



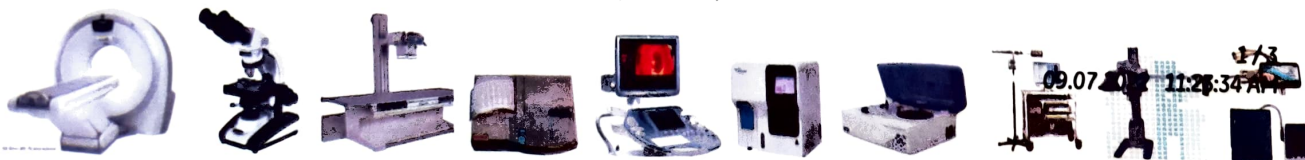

Range

FL/HC (Hadlock)	0.18	(0.16 - 0.19)
HC/AC (Campbell)	1.16	(1.09 - 1.26)

Doppler Measurements	Value	m1	m2	m3	m4	m5	m6	Meth.
Fetal Heart Rate								
Ventricular FHR	148 bpm	148						avg.

Graph

GA Reference: GA(LMP)



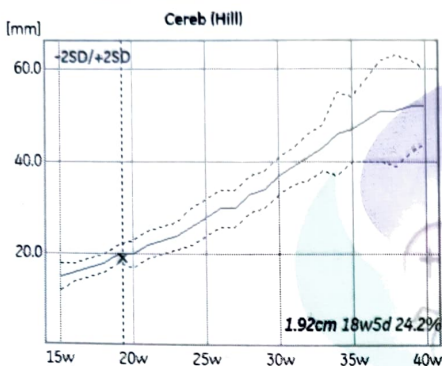

Bar Graph



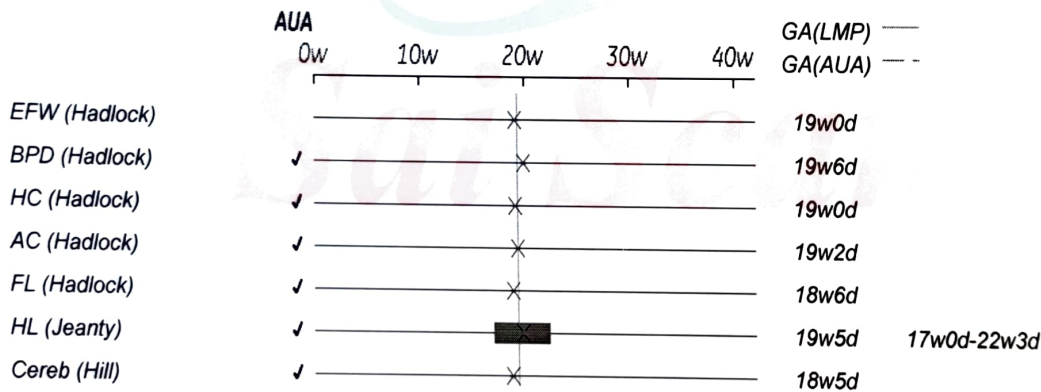

2D Generic	Value	m1	m2	m3	m4	m5	m6	Meth.
Dist.								
D	33.51 mm	33.51						avg.

