



मेधा डायग्नोरिटिक्स

अॅडवांस सोनोग्राफी डिजिटल एक्स-रे सेंटर

नगर परिषद गार्डनच्या बाजुला, दिवस्तानंद चौक जवळ,
नाशिंपूर रोड, ब्रह्मपुरी, जि. चंद्रपूर

Mob. 9307867598, 9665424695 Email : jiteshserkure@gmail.com

डॉ. जितेश के. शेरकुरे

Dr. Jitesh K. Serku

MBBS-GMC, Nagpur.

MD - Radiology, IGGMC Nagpur.

DNB - Radiology, NBE, Delhi.

(Reg No. 2016/12/4963)



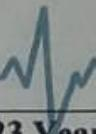

Name: Mrs. Shital Ravi Salve

Age: 23 Years

Sex: F

Ref: Dr. Sunita Lakde Mam

Dt.: 12 Jul 2022

REAL TIME ULTRASOUND - FIRST TRIMESTER (NT SCAN)

Parameters	Value	Parameters	Value
LMP	02/04/2022	EDD by LMP	07/01/2023
Menstrual Age	14 Weeks 3 days	EDD by present scan.	14/01/2023
Average GA by USG	13 Weeks 3 days	EDD by first dating scan	—

Single live intrauterine fetus with normal cardiac activity and fetal movements.

CRL : 7.3 cms = 13 weeks 3 day

FL : 1.1 cms = 13 weeks 3 day

Normal cardiac activity seen. Fetal heart rate - 150 bpm.

Nuchal translucency measures 1.4 mm. (5 centiles - within normal limits)

Nasal bone is well visualized and appears ossified.

Intracranial translucency is well visualized.

Ductus venous show normal flow in atrial systole.

No e/o tricuspid regurgitation.

Liquor is adequate.

Placenta is differentiated developing anteriorly with grade 0 maturity. No e/o previa.

Internal os is closed. **Cervix measures 3.7 cms.**

Fetal stomach, spine, limbs, four chamber heart are well visualized and appears normal.

HEIGHT:- 5.2

WEIGHT:- 60 KG

DOB:- 25/04/1999

LMB:- 02/04/2020

VIAL ID:- 23376508



मेधा डायग्नोरिटिक्स

अङ्गवांड सोनोग्राफी डिजिटल एक्स-रे सेंटर

नगर परिकर्तव्य गार्डनस्ट्री बाजुला, लिलानंद चौक जवळ,
नागपूर सोड, ब्रह्मपुरी, जि. चंद्रपूर

Mob. 9307867598, 9665424695 Email : jiteshserkure@gmail.com

डॉ. जितेश के. शेरकुरे

Dr. Jitesh K. Serkure

MBBS-GMC, Nagpur.

MD - Radiology, IGGMC Nagpur.

DNB - Radiology, NBE, Delhi.

(Reg No. 2016/12/4963)

COLOUR DOPPLER -

	RI	PI	S/D	Percentile of PI
Right Uterine Artery	0.8	2.2	6	72 Centiles
Left uterine Artery	0.7	1.4	3.6	within normal limits

Right uterine artery and left uterine artery reveal normal colour flow, trace and velocities.

CONCLUSION:

- Single live intrauterine pregnancy corresponding with 13 weeks 3 day.
(? Delayed conception)
- Nuchal scan is within normal limits.

Suggest- Dual marker and combined risk assessment.
Anomaly scan between 19-20 weeks.

All fetal measurements including fetal weight are subject to known statistical variations. Not all anomalies can be detected on ultrasound due to varying fetal position, amounts of liquor, fetal movements and abdominal wall thickness.

DECLARATION OF DOCTOR - I, Dr Jitesh Serkure declare that while conducting ultrasonography/image scanning, I have neither detected nor disclosed the sex of her foetus to anybody in any manner.

DR. JITESH K. SERKURE

MBBS, MD (Radiology)

DNB (Radiology)

Consultant radiologist.
Radiology