

डॉ. अंकिता विजयवर्गीय

एम. बी. बी. एस., डी. एम. आर. डी.
एम. आर. आई. फेलोशिप :
नानावटी हॉस्पिटल, मुंबई
हिंदुजा हॉस्पिटल, मुंबई
पूर्व रेडियोलॉजिस्ट :
फोर्टिस हॉस्पिटल, नोएडा
जी. टी. बी. हॉस्पिटल, दिल्ली
रेजेंसी हॉस्पिटल लिमिटेड, कानपुर
जवाहर लाल नेहरू कैंसर हॉस्पिटल, भोपाल

DR. ANKITA VIJAYVARGIYA MBBS, DMRD

MRD FELLOWSHIPS :
• NANA VATI HOSPITAL, MUMBAI
• HINDUJA HOSPITAL, MUMBAI
FORMER RADIOLOGIST AT
• FORTIS HOSPITAL, NOIDA
• G.T.B HOSPITAL, DELHI
• REGENCY HOSPITAL LTD, KANPUR
• JAWAHAR LAL NEHRU CANCER HOSPITAL, BHOPAL

FMF Certified from
Fetal Medicine Foundation
Reg. No. MP-8932

PATIENT'S NAME : MRS. SAMRIDDHI

REF. BY : DR. PUJA SINGH (MBBS, DGO)

AGE/SEX : 27Y/ F

DATE : 16.07.2022

OBSTETRIC SONOGRAPHY WITH TARGETED FETAL SCAN

Sittings - 1

Total examination time - 35 Min.

LMP : 18.02.2022

GA (LMP) : 21 wk 1 d

EDD : 25.11.2022

Single live fetus seen in the intrauterine cavity in breech presentation.

Spontaneous fetal movements are seen. Fetal cardiac activity is regular and normal & is 160 beats/min.

FETAL GROWTH PARAMETERS

BPD	51.8	mm	~	21	wks	5 days of gestation.
HC	193.4	mm	~	21	wks	4 days of gestation.
AC	162.6	mm	~	21	wks	2 days of gestation.
FL	35.2	mm	~	21	wks	1 days of gestation.
HL	34.4	mm	~	21	wks	5 days of gestation.
TCD	23.0	mm	~	21	wks	3 days of gestation.
BOD	35.1	mm	~	22	wks	2 days of gestation.
NF	4.5	mm	--	--	--	--
LV(atria)	7.5	mm	--	--	--	--

Quantity of liquor is adequate. Placenta is placed high posterior (grade I). Cervical length is normal 3.4 cms.
Internal OS is closed at present. EDD by USG - 22.11.2022. EFW - 413 gm +/- 62 gm.

- Baseline screening of both uterine arteries was done & reveals normal flow & spectrum with mean PI ~ 0.98 (WNL for gestation)

IMPRESSION:

- Single, live, intrauterine fetus.
- Fetal size corresponds to 21 weeks 4 days +/- 1 week 4 days.
- Mild dilatation of left renal pelvis - needs follow up correlation. Rest of fetal gross morphology examination within normal limits.

P.T.O

अकिता विजयवर्गीय

डी. बी. एस., डी. एम. आर. डी.
आर. आई. फेलोशिप :
नानावटी हॉस्पिटल, मुंबई
हिंदुजा हॉस्पिटल, मुंबई
पूर्व रेडियोलॉजिस्ट :
फोर्टिस हॉस्पिटल, नोएडा
डी. टी. सी. हॉस्पिटल, दिल्ली
सेज हॉस्पिटल लिमिटेड, कानपुर
जवाहर लाल नेहरू कैंसर हॉस्पिटल, भोपाल

DR. ANKITA VIJAYVARGIYA MBBS, DMRD

MRI FELLOWSHIPS :

- NANAVALI HOSPITAL, MUMBAI
- HINDUJA HOSPITAL, MUMBAI

FMF Certified from

Fetal Medicine Foundation

Reg No. MP-8932

FORMER RADIOLOGIST AT:

- FORTIS HOSPITAL, NOIDA
- G.T.B HOSPITAL, DELHI
- REGENCY HOSPITAL LTD, KANPUR
- JAWAHAR LAL NEHRU CANCER HOSPITAL, BHOPAL

MRS. SAMRIDDHI

Head:

- Head appears normal in size and shape.
- Cerebral structure appears normal.
- Both Lateral ventricles appear normal. TD at atrium (LVa) measured 7.5 mm. Cavum Septum Pellucidum is seen.
- Cerebellum appears normal. Transverse cerebellar diameter (TCD) measures 23.0 mm.
- Cisterna Magana is Normal in size (3.9 mm) and shape.
- No SOL is seen.

Spine:

- Full length of the vertebral column is visualized in Sagittal, Coronal and transverse planes. Normal alignment of vertebrae was recorded. No obvious defect was visualized.

Neck:

- No cystic lesion is visible around the fetal neck.
- Nuchal skin fold thickness (NF) measured 4.5 mms.

Face:

- Fetal face was visualized in profile and coronal scans.
- Both eyeballs, nose and lips appear normal.
- Nasal bone was well visualized. Nasal bone length & prenasal thickness ratio is 1.56 (WNL).
- Pre-maxillary triangle appears intact.

Thorax:

- Normal cardiac situs and position.
- Four chambers view and outflow tracts view appear normal. All cardiac anomalies are out of preview of this study, dedicated Echo is not done & may be suggested for the same.
- Both lungs were visualized.
- No evidence of pleural or pericardial effusion.
- NO SOL seen in thorax.

P.T.O.

अंकिता विजयवर्गीय

बी. बी. एस., डी. एम. आर. बी.
एम. आर. आई. फेलोशिप :
नानावटी हॉस्पिटल, मुंबई
हिंदुजा हॉस्पिटल, मुंबई
पूर्व रेडियोलॉजिस्ट :
फोर्टिस हॉस्पिटल, नोएडा
जी. टी. बी. हॉस्पिटल, दिल्ली
रीजेंसी हॉस्पिटल लिमिटेड, कानपुर
जवाहर लाल नेहरू कैंसर हॉस्पिटल, भोपाल
MRS. SAMRIDDHI

DR. ANKITA VIJAYVARGIYA

MBBS, DMRD

MRI FELLOWSHIPS :

- NANAVATI HOSPITAL, MUMBAI
- HINDUJA HOSPITAL, MUMBAI

FORMER RADIOLOGIST AT:

- FORTIS HOSPITAL, NOIDA
- G.T.B HOSPITAL, DELHI
- REGENCY HOSPITAL LTD, KANPUR
- JAWAHAR LAL NEHRU CANCER HOSPITAL, BHOPAL

FMF Certified from

Fetal Medicine Foundation

Reg. No. MP-8932

Abdomen :

- Anterior abdominal wall appears intact. Umbilical cord insertion was visualized.
- Normal abdominal situs.
- Fetal liver, gall bladder, stomach and bowel loops appear normal.
- No ascitis.

Urinary Tract :

- Both kidneys appear normal in size. Mild dilatation of left renal pelvis with AP diameter ~ 5.4 mm
- Urinary bladder appears normal.

Limbs :

- All the four limbs are seen. The long bones appear normal for the period of gestation.
- Both the hands and feet appeared normal. Foot length measured 37.5 mm.

Umb. Cord :

- Cord appears normal and reveals two arteries and one vein.

(It must be noted that detailed fetal anatomy may not always be visible due to technical difficulties related to fetal position, amniotic fluid volume, fetal movements, maternal abdominal wall thickness & tissue ecogenicity. Therefore all fetal anomalies may not be detected at every examination. Patient has been counselled about the capabilities & limitations of this examination.)

(I Dr. Ankita Vijayvargiya, declare that while conducting Sonography I have neither detected nor disclosed the sex of the fetus to anybody in any manner.)

(DR. ANKITA VIJAYVARGIYA)





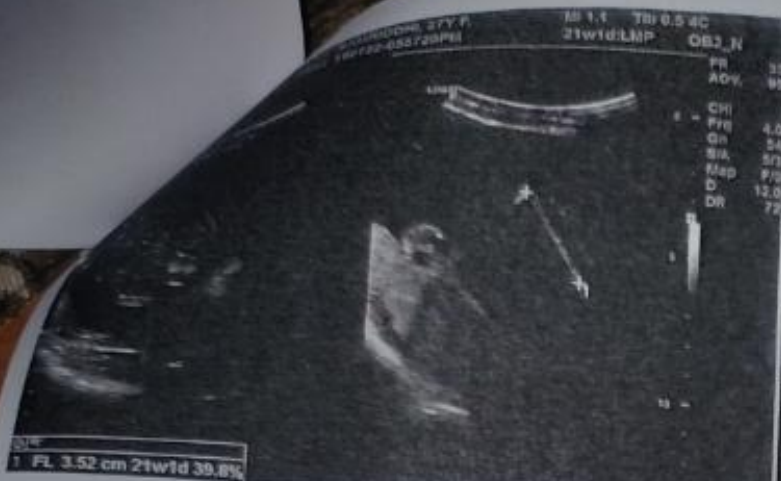

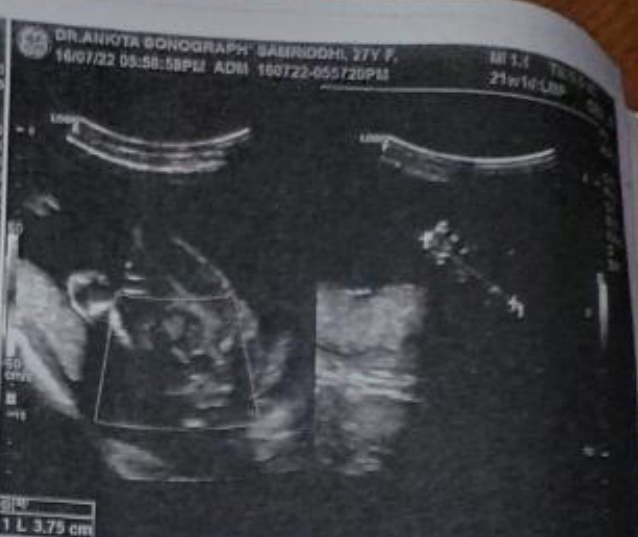

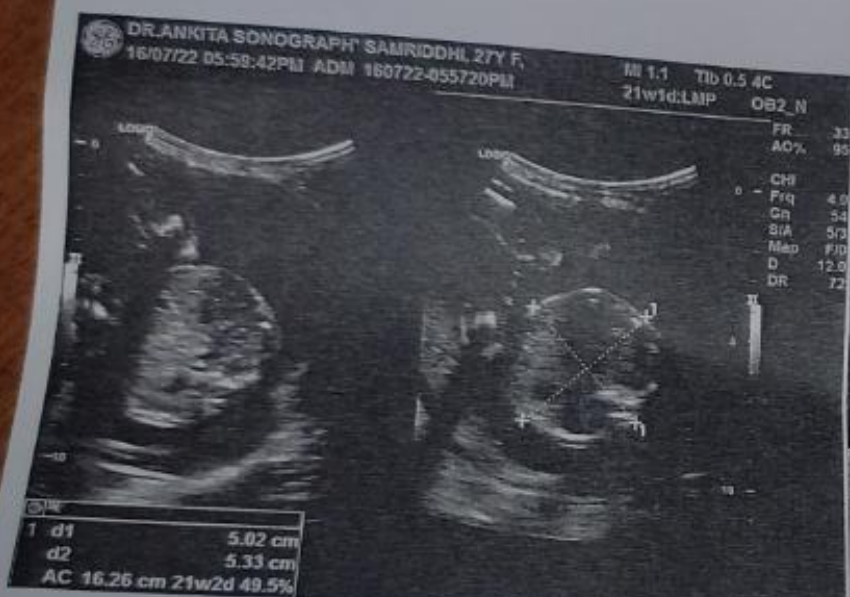

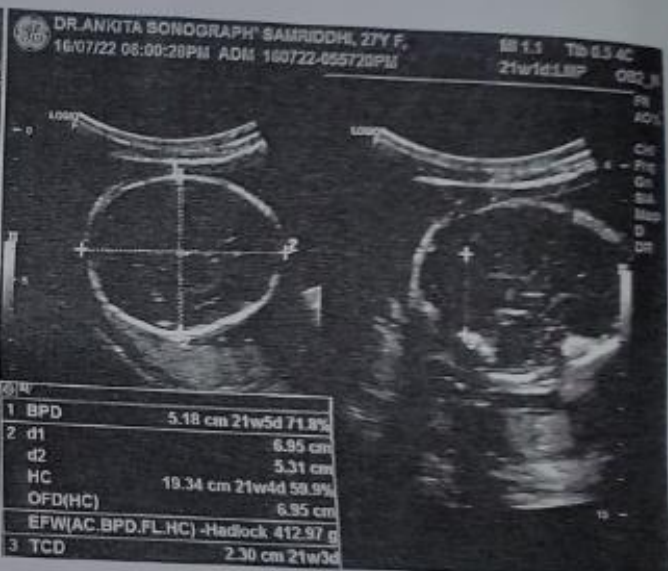

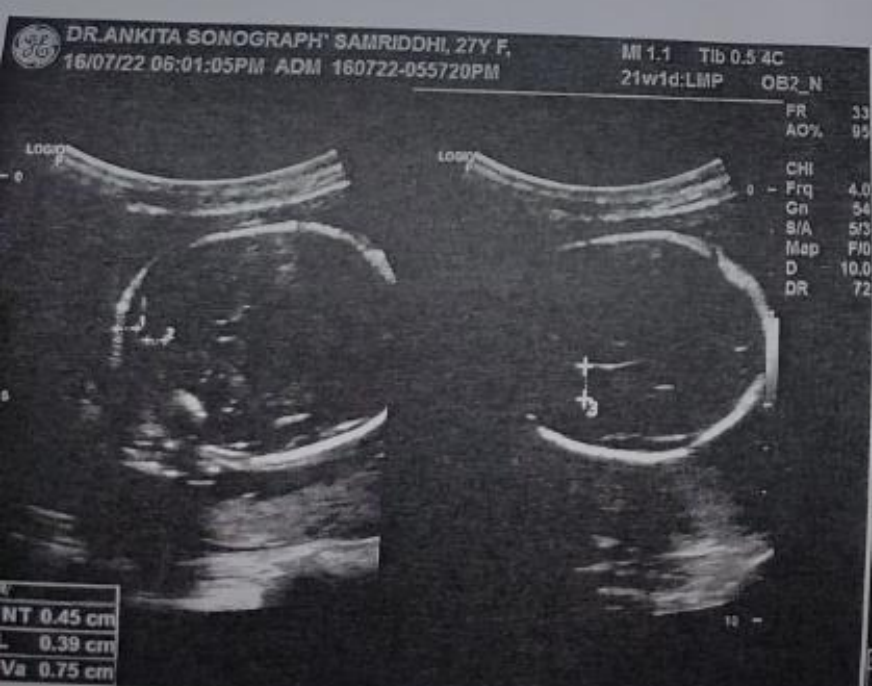

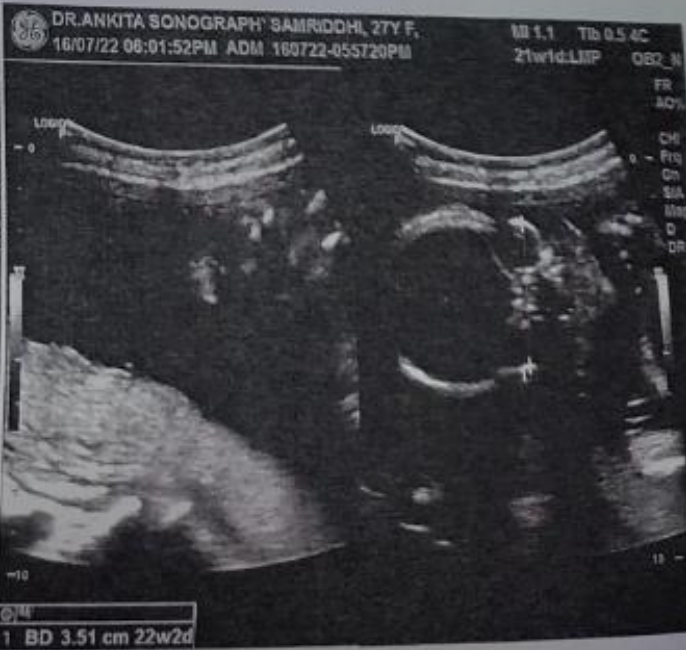

भारतीय विशिष्ट पहचान प्राधिकरण

भारत सरकार

Unique Identification Authority of India
Government of India



E-Aadhaar Letter

*नामांकन क्रमांक/Enrolment No.: 1018/27052/02814

Samruddhi Pande (समृद्धि पांडे)

D/O: Sanjay Laxmikant Pande, House- 17 N/ 3, sector- C
Kailash Nagar, Govindpura, Huzur, Govindpura, Bhopal
Madhya Pradesh, 462023

सूचना

- आधार पहचान का प्रमाण है, नागरिकता का नहीं।
- पहचान का प्रमाण ऑनलाइन ऑथेंटिकेशन द्वारा प्राप्त करें।
- यह एक इलेक्ट्रॉनिक प्रक्रिया द्वारा बना हुआ पत्र है।

आपका आधार क्रमांक/ Your Aadhaar No.:

5378 9684 5845



INFORMATION

- Aadhaar is proof of identity, not of citizenship.
- To establish identity, authenticate online.
- This is electronically generated letter.

आधार - आम आदमी का अधिकार

1947
1800 300 1947

help@uidai.gov.in

www.uidai.gov.in

Digitally signed by
Sandeep Bhardwaj
Date: 24/09/2013

- आधार देश भर में मान्य है।
- आधार के लिए आपको एक ही बार नामांकन दर्ज करवाने की आवश्यकता है।
- कृपया अपना नवीनतम मोबाइल नंबर तथा ई-मेल पता दर्ज कराएं। इससे आपको विभिन्न सुविधाएं प्राप्त करने में सहायित होगी।

- Aadhaar is valid throughout the country.
- You need to enrol only once for Aadhaar.
- Please update your mobile number and e-mail address. This will help you to avail various services in future.



भारत सरकार
GOVERNMENT OF INDIA



भारतीय विशिष्ट पहचान प्राधिकरण
UNIQUE IDENTIFICATION AUTHORITY OF INDIA



समृद्धि पांडे
Samruddhi Pande
जन्म वर्ष/YoB: 1994
महिला Female



पता:
D/O: संजय लक्ष्मीकान्त पांडे,
हाउस- 17 एन/ 3, सेक्टर- सी
कैलाश नगर, गोविन्दपुरा,
हुजुर, गोविन्दपुरा, भोपाल
मध्य प्रदेश, 462023

Address:
D/O: Sanjay Laxmikant Pande,
House- 17 N/ 3, sector- C
Kailash Nagar, Govindpura,
Huzur, Govindpura, Bhopal
Madhya Pradesh, 462023

5378 9684 5845

आधार - आम आदमी का अधिकार

Aadhaar - Aam Aadmi ka Adhikar