

Dr. Gyanchandani

Dr. T.K. Gyanchandani
M.B.B.S., D.M.R.E.

COLOUR DOPPLER & ULTRASOUND CENTRE

Reg. No. : MP/PCPNDT/BPL/17/131 MCR:5395

NEAR GIRLS H.S. SCHOOL, ONE TREE HILL ROAD, SANT HIRDARAM NAGAR
(BAIRAGARH) BHOPAL - 462030 TEL.: 0755-4230200

MRS. TEENA RAJANI

DATE: 17/07/2022

DR. (MRS) MANYA KUSHWAHA :MBBS:DGO:

ULTRASONOGRAPHY OF GRAVID UTERUS REVEALS

LMP: 04/03/2022 EDD: 09/12/2022 GA: 19 WKS 2 DAYS.

1. Number	Single
2. Lie	Unstable lie
3. Presentation	<u>UNSTABLE</u>
4. Heart Rate	140 Per/mint
5. Fetal Spine	Normal
6. Fetal Movements	Normal

PLACENTA: Placenta ANTERIOR grade - I. NO PREVIA

AMNIOTIC FLUID: Adequate for gestational age,

PARAMETER:

BPD= 4.73 CM 20 WKS 2 DAY.

GA = 20 WKS, 2 DAYS + (-) 1 WEEK

HC = 17.32 CM 19 WKS 6 DAYS.

EDD = 02TH DEC. 2022

AC = 15.73 CM 20 WKS 6 DAYS.

EFW = 360 GM + (-) 13 %

FML= 3.31 CM 20 WKS 2 DAYS.

**IMPRESSION:- SINGLE LIVE INTRAUTERINE FETUS WITH UNSTABLE LIE
PRESENTATION CORRESPONDING TO GESTATIONAL AGE 20 WEEKS, 2
DAYS + (-) 1 WEEK.**

- > CERVIX LENGTH (3.5 CM)
- > INT OS IS COMPEYTENT

**I DR.T.K.GYANCHANDANI DECLARE THAT I HAVE NOT DISCLOSED SEX OF
FETUS TO MRS. TEENA RAJANI.**

REPORT WITH REGARDS.


DR. T.K. GYANCHANDANI,
:MBBS:DMRE:
(SONOLOGIST)

Gyanchandani

Dr. T.K. Gyanchandani
M.B.B.S., D.M.R.E.

COLOUR DOPPLER & ULTRASOUND CENTRE

Reg. No. : MP/PCPNDT/BPL/17/131 MCR:5395

NEAR GIRLS H.S. SCHOOL, ONE TREE HILL ROAD, SANT HIRDARAM NAGAR
(BAIRAGARH) BHOPAL - 462030 TEL.: 0755-4230200

MRS. TEENA RAJANI

DATE:- 17/07/2022

DR. (MRS) MANYA KUSHWAHA :MBBS:DGO:

TARGET SCAN

REAL TIME B-MODE ULTRASONOGRAPHY OF GRAVID UTERUS DONE

ROUTE: TRASABDOMINAL
SINGLE: INTRAUTERINE GESTATION
FETUS SURVEY
PALCENTA-ANTERIOR GR-I NO PREVIA
LIQUOR: - ADEQUATE FOR GESTATIONAL AGE.
UMBILICAL CORD- THREE VESSEL CORD
FETAL ACTIVITY PRESENT
FETAL HEART RATE: 140 PER/MINT

➤ FETAL ANATOMY

FETAL FACE, ORBITS HEAD & NECK APPEARED ARE NORMAL
SPINE APPEARED NORMAL. NO EVIDENCE OF SIGNIFICANT OPEN NEURALTUBE DEFECT.
BOTH LUNGS APPEARED NORMAL
HEART -FOUR CHAMBER VIEW APPEARES NORMAL
OUTFLOW TRACTS APPEARED NORMAL
STOMACH AND BOWEL APPEARED NORMAL
NO DILATATION OF CALYCEAL SYSTEM SEEN IN BOTH KIDNEYS
URETER NOT DILATED ON BOTH SIDES. BLADDER APPEARED NORMAL
ALL LONGS BONES APPEARED NORMAL FOR THE PERIOD OF GESTATION.

➤ IMPRASSION: NORMAL TARGET STUDY

➤ However please note that is not possible to demonstrate anomalies like hydrocephalus and bowel astresia developing after the present period of gestation regarding number of fingers in fetal hands and toes in fetal feet cannot be given. Fetal congenital anomalies can not be completely excluded

I DR. T. K. GYANCHANDANI DECLARE THAT I HAVE NOT DISCLOSED SEX OF FETUS TO MRS. TEENA RAJANI.

REPORT WITH REGARDS

DR.T.K. GYANCHANDANI
:MBBS:DMRE
(SONOLOGIST)







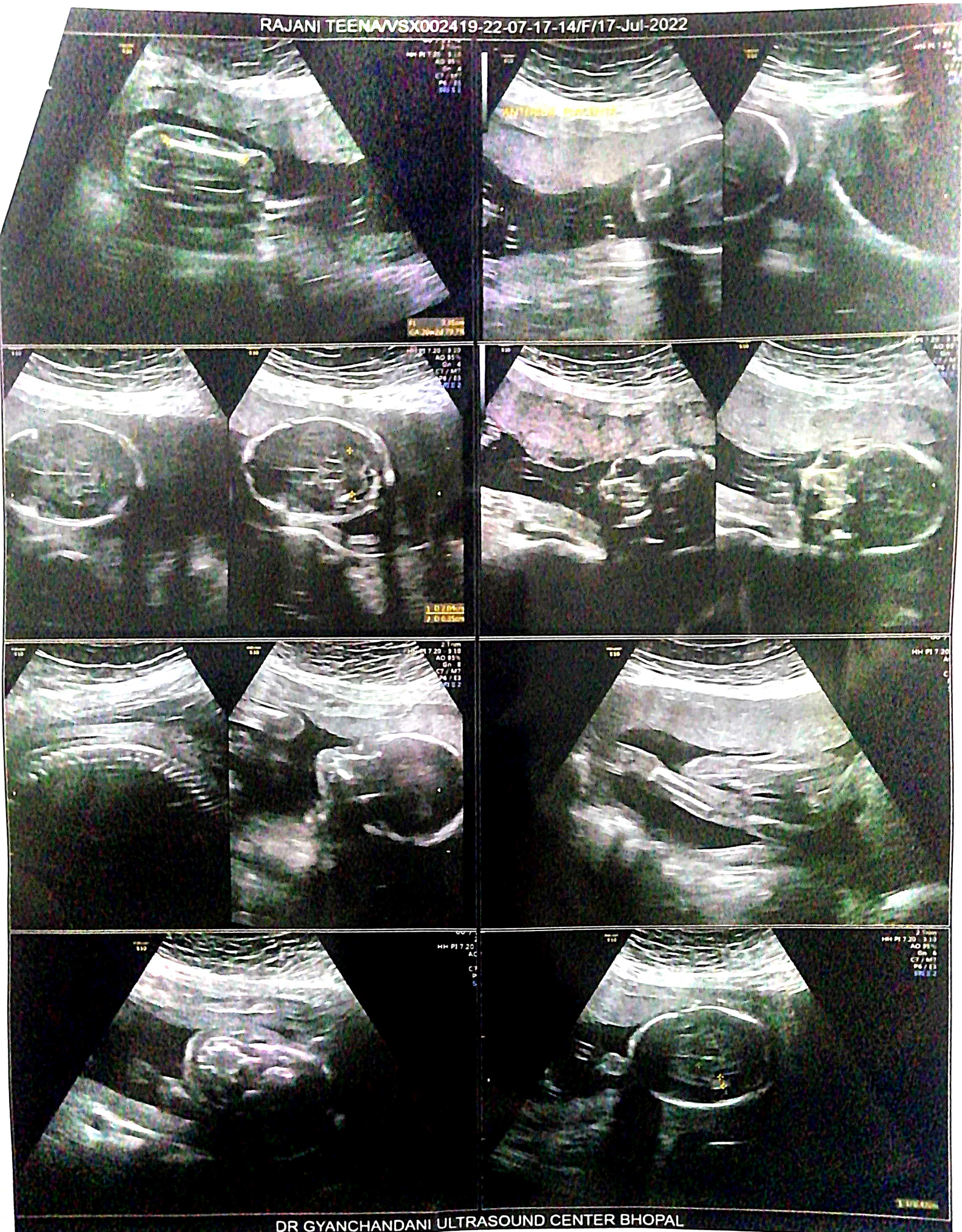

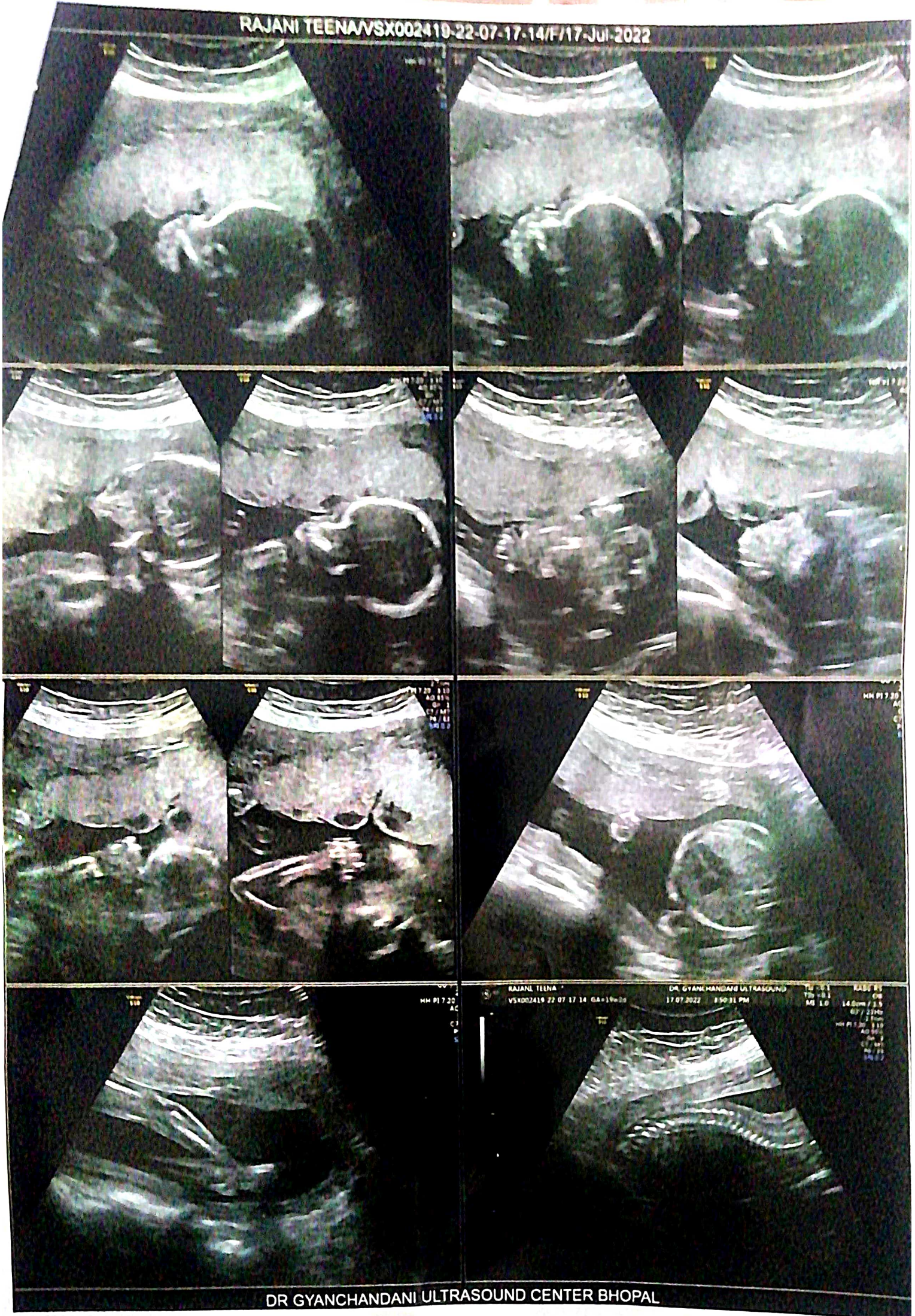

1.7cm
MH P17.20
AC
C7
FF
SRJ B 1.7



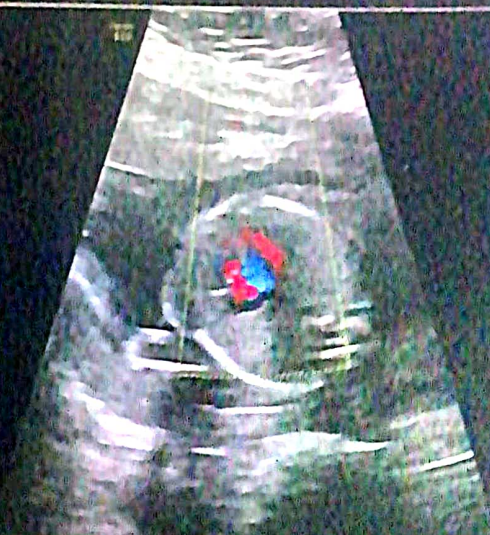

1.7cm
MH P17.20
AC
C7
FF
SRJ B 1.7



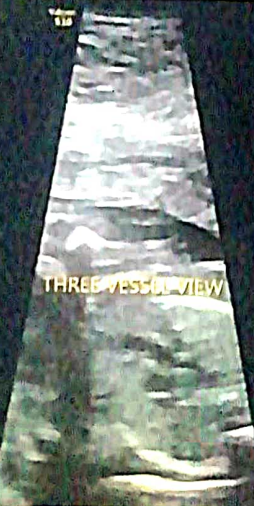

THREE VESSEL VIEW

1.7cm
MH P17.20
AC
C7
FF
SRJ B 1.7



1.7cm

1.7cm
MH P17.20
AC
C7
FF
SRJ B 1.7



LVOT

1.7cm
MH P17.20
AC
C7
FF
SRJ B 1.7



1.7cm
MH P17.20
AC
C7
FF
SRJ B 1.7



1.7cm
MH P17.20
AC
C7
FF
SRJ B 1.7



1.7cm
MH P17.20
AC
C7
FF
SRJ B 1.7







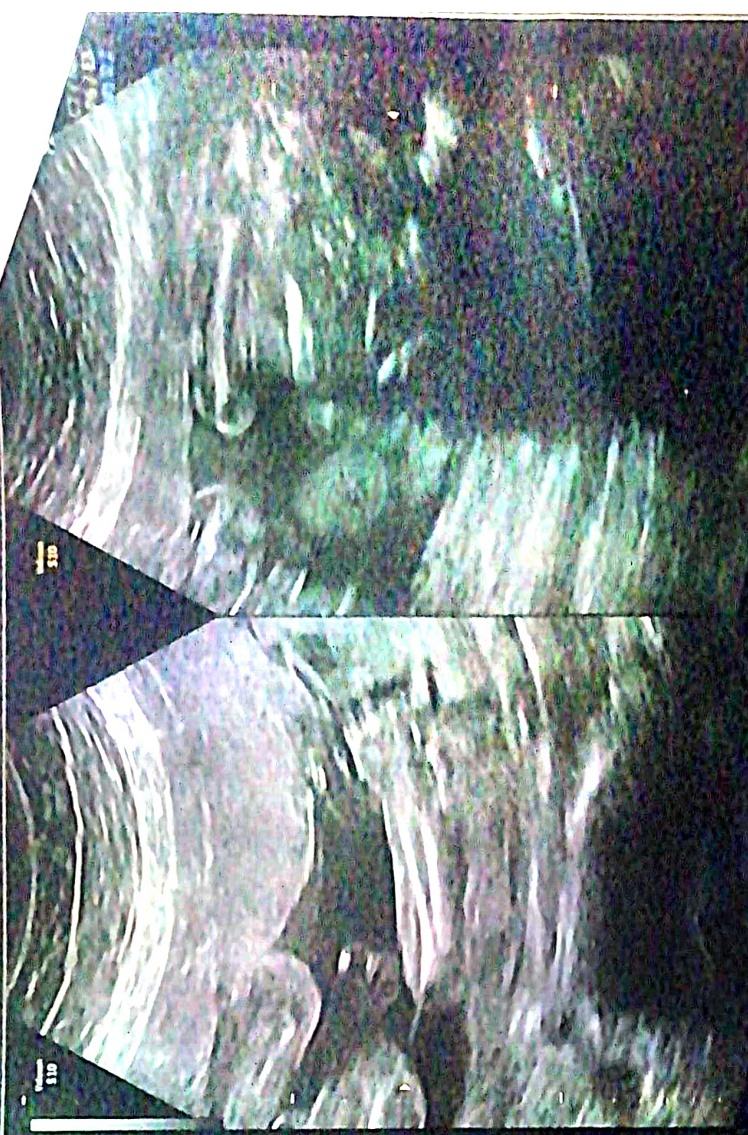

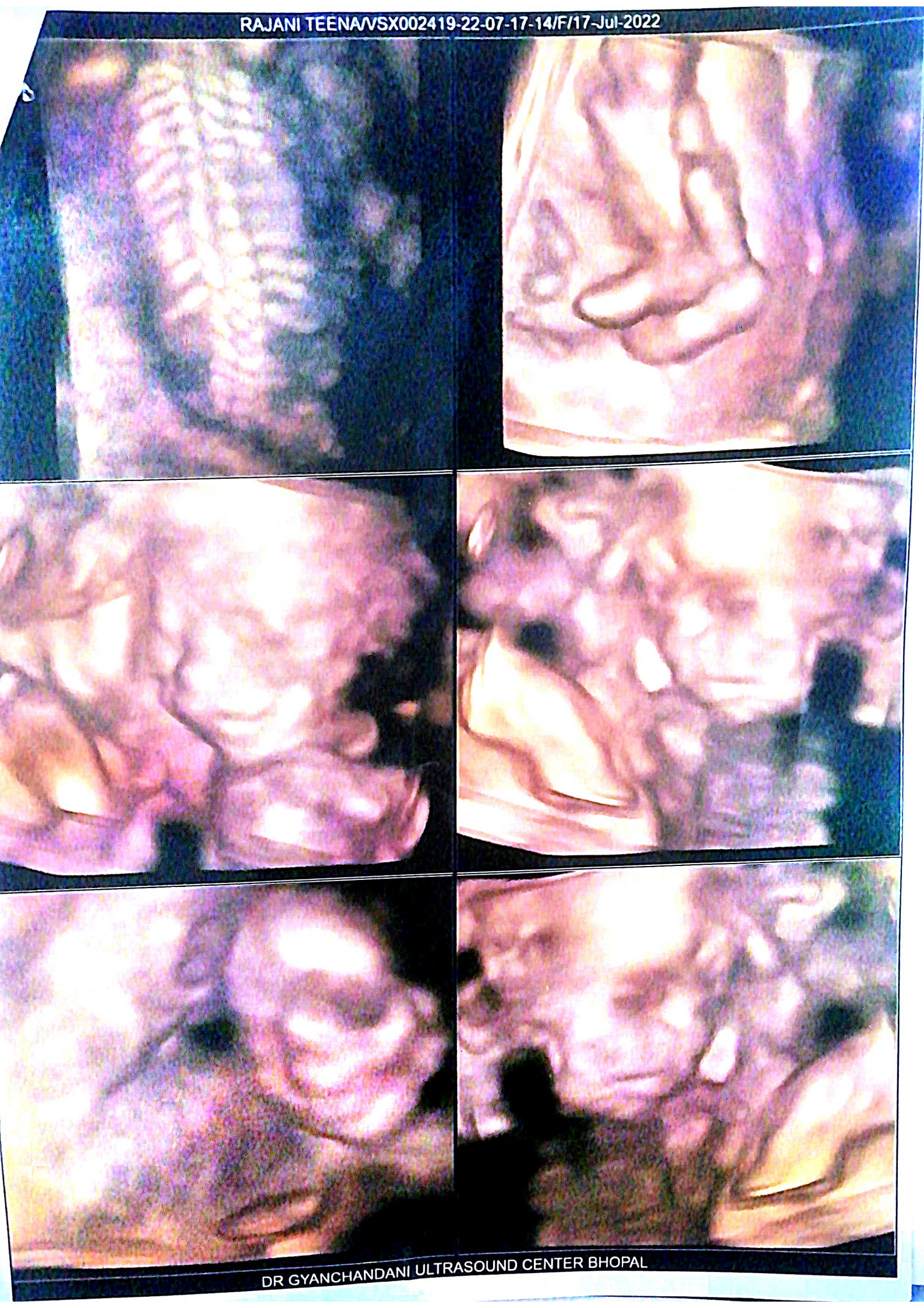

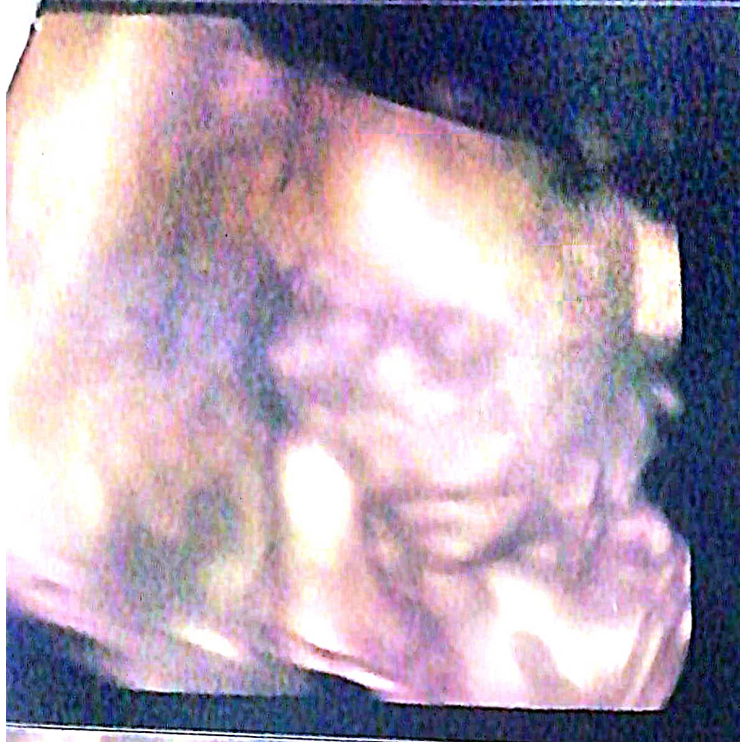

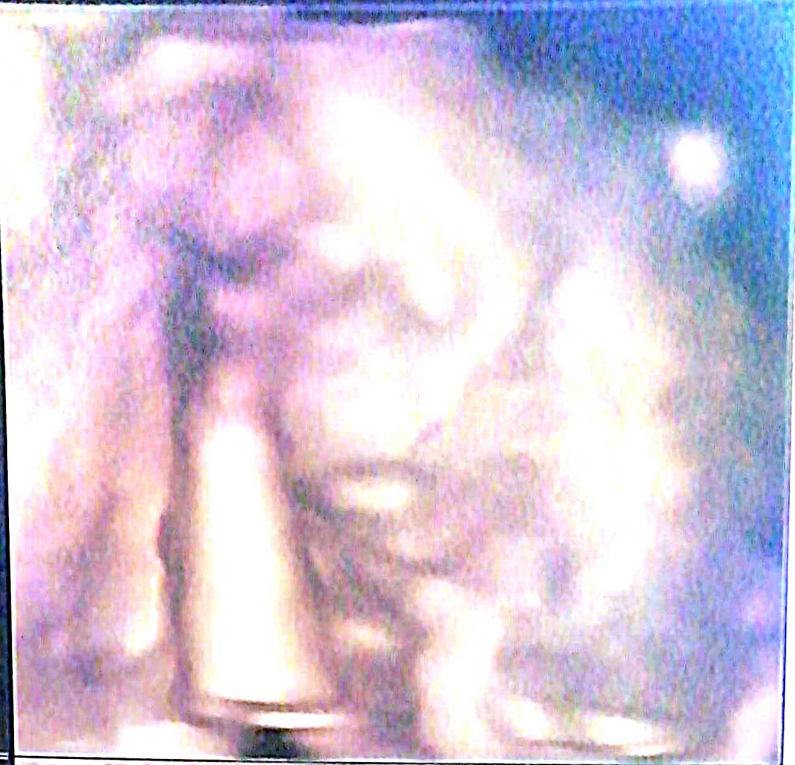

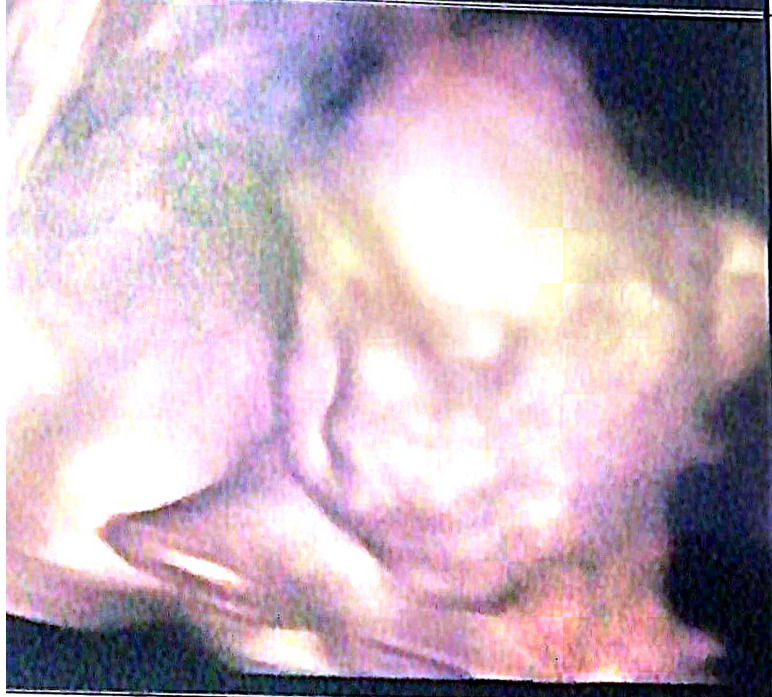

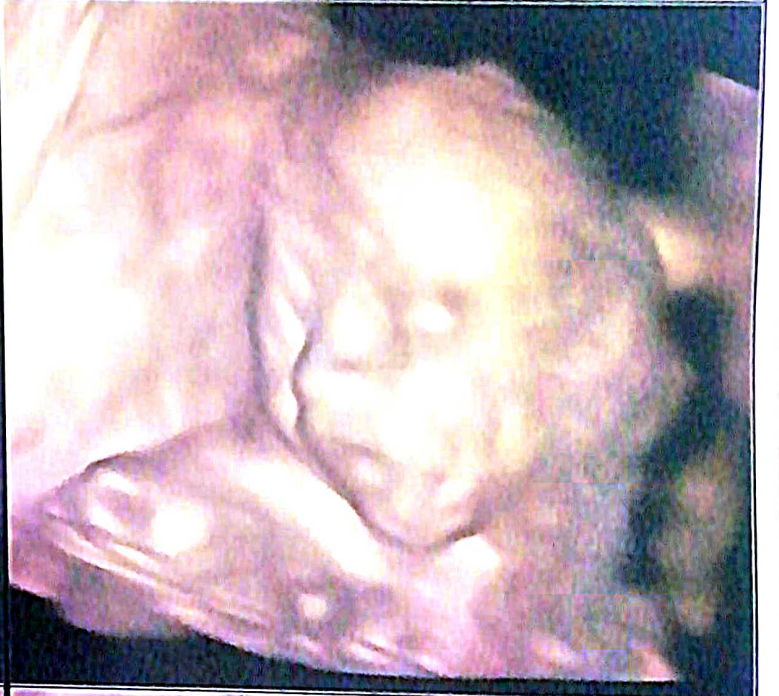

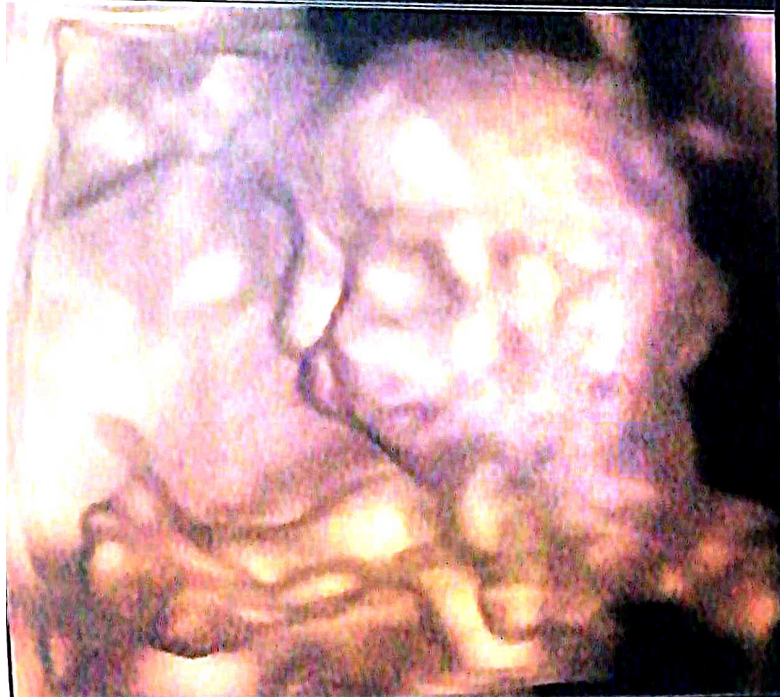

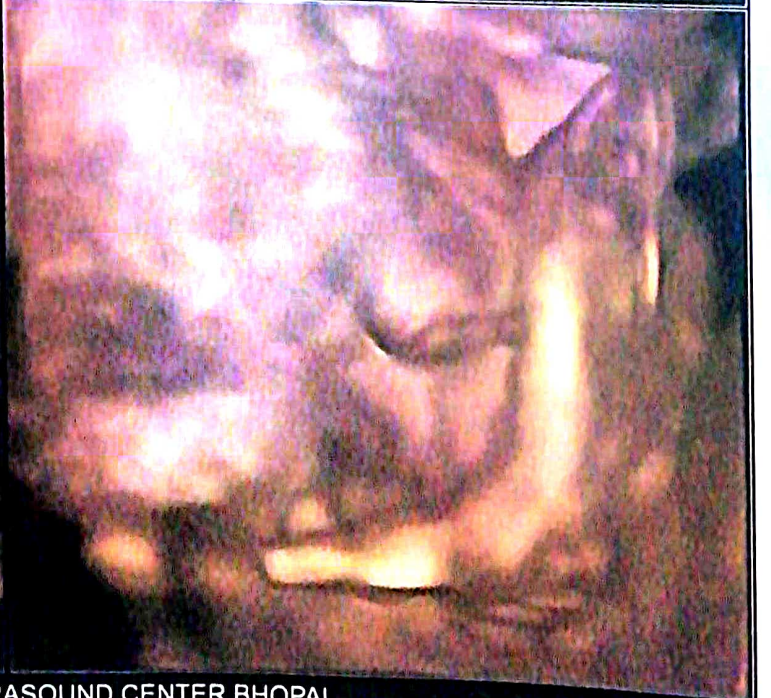

NEAR GIRLS H.S. SCHOOL, ONE TREE HILL ROAD, SANT HIRDARAM NAGAR
(BAIRAGARH) BHOPAL - 462030 TEL.: 0755-4230200

MRS. TEENA RAJANI

DATE: 04/05/2022

CIVIL HOSPITAL BAIRAGARH

ULTRASONOGRAPHY OF PELVIS

LMP: 04/03/2022 GA: 8 WKS 5 DAYS EDD: 09/12/2022

UTERUS: - Uterus is enlarged in size & anteverted. It reavels

Intrauterine Single gestational sac. With normal trphoblastic activity.

- Single live fetal embryo Seen.
- NORMAL CARDIAC ACTIVITY SEEN.
- CRL = 2.89 CM, 9 WKS, 5 DAYS
- EDD: 02/12/2022
- HEART RATE = 161 PER/MIN
- ANTERIOR PLACENTA
- Cervical canal & os closed.
- BOTH OVARIES ARE NORMAL

IMPRESSION: SINGLE LIVE FETAL EMBRYO CORRESPONDING WITH GEST AGE 9 WEEKS, 5 DAYS OF GESTATIONAL AGE.

I DR T.K. GYANCHANDANI DECLARE THAT I HAVE NOT DISCLOSED SEX OF FETUS TO MRS. TEENA RAJANI

REPORT WITH REGARDS

DR T.K.GYANCHANDANI
:MBBS:DMRE:

डॉ. टी.के. ग्यान्चंदानी

Dr. T.K. Gyancha

M.B.B.S.,

Reg. No. : MP/PCPNDT/BPL/17/131



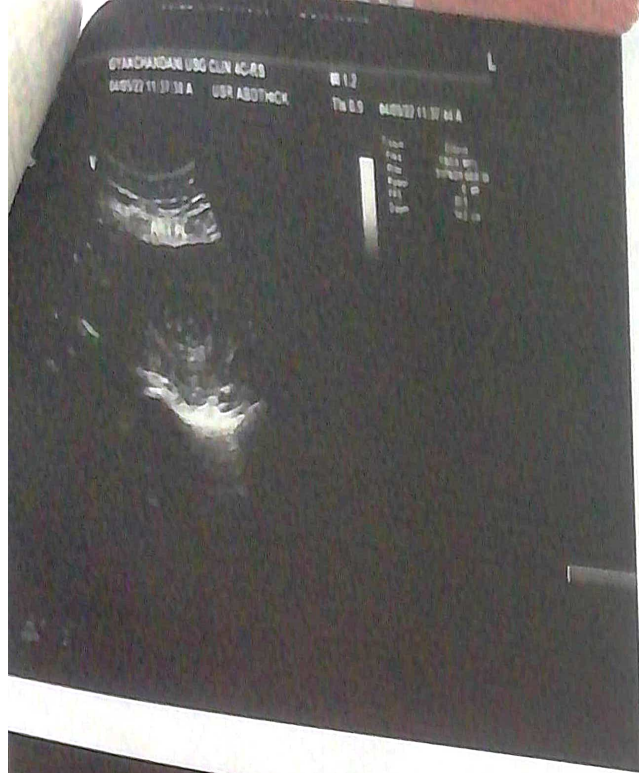

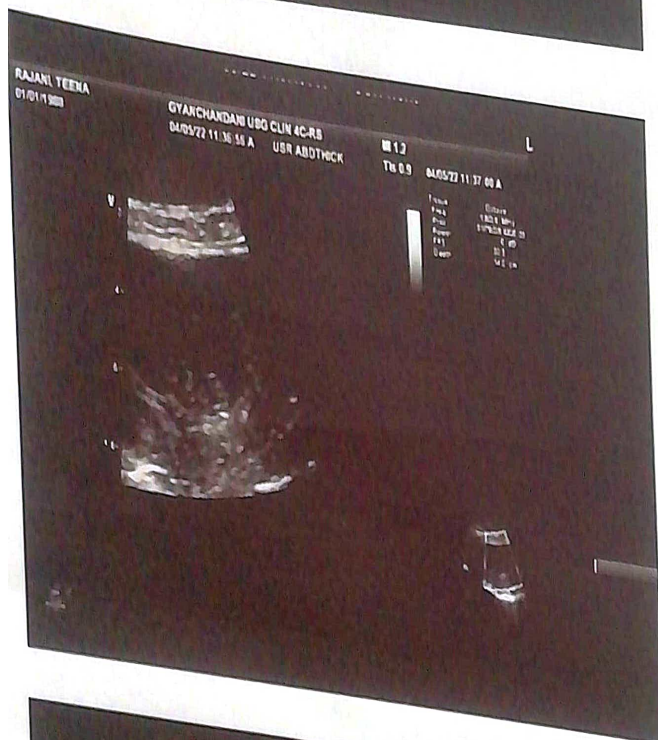

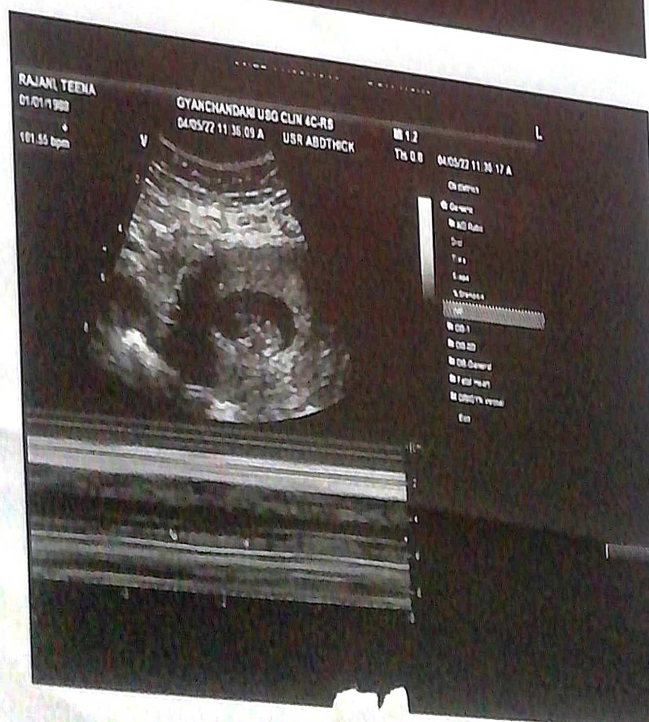

9754802261

डॉ. मानिया कुशवाह

एम.बी.बी.एस., डी.जी.ओ.

स्त्री एवं प्रसूती रोग विशेषज्ञ

Dr. Smt. Mania Kushwah

M.B.B.S., D.G.O.

Obstetrician and Gynaecologist

Reg.No. 2535



O+3

दिनांक 34.1

Mobile: 9926217797

11/5/22



0800.
6.94

Rs

LMP 4 March.

- Pas Polax sup x 10th
an
vitel & powder

OHG2PLI-14

LL- 3yr.

SSS for NPOL.

- Pas aden no SSS

c. profile

7 TSH

- Pas Quatin plus SSS

- Pas Ubirent d SSS

653 (4/5/22)

SC Iofg ins

H3 10.5
R28 818

Signature

TSH 0.784

परामर्श का समय:

दोपहर 12.00 से 2.00 बजे तक

वन ट्री हिल रोड, बैरागढ़

(डॉ. ज्ञानचंदानी सोनोग्राफी सेंटर के सामने)

परामर्श का समय:

शाम 7.00 से 9.00 बजे तक

HIG-A-2, मुंशी प्रेमचंद परिसर, बी.डी.ए. कालोनी,

नयापुरा (लालघाटी चौराहे के पास)

रविवार अवकाश

16/5/22x

10/6/22



Am-3mth.

TP given

P/A with

118/70

68.44.

- Tas Glomax

- Tas Caldicare

x 1mth.

Mother's Horlicks.

Vital Z powder.

20 July

Target scan

Quadruple test

19/7/22



Am 4 1/2 mth.

90% caught & cold.

P/A with

112/70

69.24.

- Tas Calpol

Tas Devocet

Cop Zoclar

Tas Ranidom

x 3 day

Ayp Carex MS = 1/2/2

चेट दे

- Tas Dostin ph

Cap Pantajoy. R



भारत सरकार

Government of India

टीना राजानी

Teena Rajani

जन्म तिथि/DOB: 30/03/1989

महिला/ FEMALE



2797 8730 4022

VID: 9148 4156 2826 1407

मेरा **आधार**, मेरी पहचान



एकलुकीय वलकललत पहचलन प्रलधलकरण

Unique Identification Authority of India

पतल:

W/O कमलेश रलजलनी, 223, सेकेंड फ्लोर, पलर्क-3,
पंचवटी कोलोनी, एयरपोर्ट रोड, लललघलटी, हुजुर, भोपल,
मधुय प्रदेश - 462030

Address:

W/O Kamlesh Rajani, 223, Second Floor,
Park-3, Panchwati Colony, Airport
Road, Lalghati, Huzur, Bhopal,
Madhya Pradesh - 462030



QR Code with Photograph

2797 8730 4022

VID : 9148 4156 2826 1407



   mail@uidai.gov.in

  www.uidai.gov.in