

20 JUL 2022

Abd - 116/76
P-92-44

Primi 14+1

No fresh complaints.

b
Plenty of fluids.
Small frequent meals.

P/A:
14-16 wk
EB ⊕

Tb followup OD

Tb. Perin 1 OD

Tb. Calcineph

Pd. protein lts of BSE milk

R/E reports

beeping
ER.

Q Ins

level II / Target scan.

@ 18-20 wk

Quadrant marker

4 wk



DEPARTMENT OF RADIODIAGNOSIS
ALL INDIA INSTITUTE OF MEDICAL SCIENCES BHOPAL
Saket Nagar, Bhopal M P India - 462 020



Limited evaluation with unfavorable fetal positions.
ULTRASONOGRAPHY REPORT

OBSTETRICS

Patient's Name: Sheetal

Age: 29 yr.

Date: 23/08/22

OPD Registration No: 2900071262

Referred By:

USG No.:

LMP -- GA by LMP - 19w0d EDD by LMP - 17/01/23

Number of fetuses - Twin (Twin A - towards internal os) Monochorionic
Twin B - towards maternal right Monoamniotic

Fetal Position - Unfavorable

Fetal Heart - seen / Heart Rate - Twin A 168 bpm
Twin B 153 bpm

Placenta Position - Posterior wall away from OS

Amniotic fluid - Adequate

Fetal Biometry - All measurements are in wks.

BPD = Twin A 19w0d
FL = 19w1d
HC = 18w4d
AC = 20w4d

Twin B
19w2d
20w3d
18w2d
20w0
19w2d
321 gm

Effective gestational age by USG = 19w1d

Fetal Weight = 310 gm

Screening of Body Parts:

HEAD:

Skull - Normal / dolicocephalic

Nuchal fold thickness - 1.2 mm

Orbital diameter - 10 mm

Inter orbital distance - 10 mm

Palate, Lips & Nose appear normal

Twin B
1 mm
9 mm
9 mm



DEPARTMENT OF RADIO DIAGNOSIS
ALL INDIA INSTITUTE OF MEDICAL SCIENCES BHOPAL
Saket Nagar, Bhopal M P India - 462 020



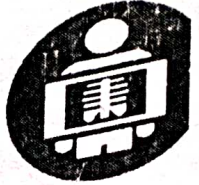

71
Limited evaluation due to unfavourable fetal positions -
ULTRASONOGRAPHY REPORT

OBSTETRICS

Patient's Name: Sheetal

Age: 29 yr.

Date: 23/08/22

OPD Registration No: 2200071262

Referred By:

USG No.:

LMP -- GA by LMP - 19w0d EDD by LMP - 17/01/23

Number of fetuses -

Fetal Position -

Fetal Heart -

Placenta Position -

Amniotic fluid -

Fetal Biometry -

All measurements are in wks.

BPD =

FL =

HC =

AC =

Effective gestational age by USG =

Fetal Weight

Screening of Body Parts:

HEAD:

Skull - Normal / dolicocephalic

Nuchal fold thickness - 1.2 mm

Orbital diameter - 10 mm

Inter orbital distance - 10 mm

Palate, Lips & Nose appear normal

Twin B

1 mm

9 mm

9 mm

Monochorionic
Monoamniotic

Twin (Twin A - towards internal os)
Twin B - towards maternal right

Unstable
Twin A 168 bpm
Twin B 153 bpm

Posterior wall away from os

Adequate

Twin A
19w0d

19w1d

18w4d

20w4d

19w1d

310 gm

Twin B

19w2d

20w3d

18w2d

20w0

19w2d

321 gm



DEPARTMENT OF RADIODIAGNOSIS
ALL INDIA INSTITUTE OF MEDICAL SCIENCES BHOPAL
Saket Nagar, Bhopal M P India – 462 020



Brain - Cerebellar diameter (TS) - 20 mm

Cisterna magna - 2.7 mm

Atria of lateral ventricle - 5.7 mm

19 mm

2.5

4.6

All the above measurements are within Normal limits.

Fetal Spine : Appears normal (Parallelism of anterior and posterior laminae is well maintained)

Chest: Bilateral Lung appear normal in morphology and parenchymal echogenicity.
Diaphragm appears normal

Heart: 4 chambers views suggest normal sizes of all cardiac chambers

- Normal situs
- Normal outflow tracts

Abdomen:

- Cord insertion - Normal
- 3 Vessel cord is noted

Stomach: Bubble well visualized, normal in position.

Normal distribution, diameter and echogenicity of bowel loops.

Kidney: Bilateral kidneys are normal in size and echogenicity.

No evidence of hydronephrosis.

Urinary Bladder: appears normal.

Limbs:

Humerus length: 26 mm

Tibial length: 24 mm

Foot length: 27 mm

29

27

30

Above screening suggest absence of any apparent congenital anomaly.

*Not all the fetal anomalies can be detected by sonography, especially Cardiac anomalies.

IMPRESSION:-

A ^{Twtn} ~~single~~ live Intrauterine fetus of MCMA Monochorionic.
Diamniotic & corresponding to Twtn A. 19w1d Twtn B 19w2d
with ^{gross} longitudinal anomaly.

DECLARATION

I, Dr. Vikram ^{Senior Resident} declare that while performing sonography/ Image scanning of
Sheela I have neither detected nor disclosed sex of the fetus to her or anybody in any manner.

SONOLOGIST:

Department of Radiodiagnosis
All India Institute of Medical Sciences
Saket Nagar, Bhopal (M.P.)