

Ex. Lecturer - Grant Medical College & JJ Group of Hospitals, Mumbai
Ex. Lecturer - Shri. V.N.Govt. Medical College, Yavatmal
Research Fellow Ultrasound - Thomas Jefferson University, Philadelphia, USA

Dr. Sunil Kabra
M.B.B.S, M.D. (Radiology)
Fellowship Ultrasound (USA)
Reg. No. 78306

Name:- Mrs. Sharda Vikas Waghmare	Date:- 19 September 2022
Ref.By.Dr. Abhay Belsare MBBS DGO FCPS	Age :- 27 Yrs.

ULTRASOUND OBSTETRICALS

MP:- 02/05/2022 MENSTRUAL AGE:- 20 W 0 D EDD:- 06/02/2023

- Single live fetus with changing presentation.
- Fetal parameters:

		cm
Biparietal diameter	BPD	4.69
Head circumference	HC	16.99
Abdominal circumference	AC	14.05
Femur length	FL	2.93
Tibial length	TL	2.56
Humerus length	HL	2.92

- Fetal maturity :- 19 Weeks 3 Days...EDD:- 10/02/2023
- Placenta is - Fundal, more on left.
 - Grade 0 maturity.
 - Thickness is normal.
 - No retroplacental or subchorionic collection.
- Amniotic fluid index 12.9 cm. (Four quadrant method), adequate for the gestational age.
- Estimated fetal weight 285 gm.
- Cervix is 3.2 cm in length. Internal os is closed.
- No evidence of cervical incompetence.
- Fetal Heart - Normal in axis and position.
 - Heartbeats 151 per minute.
 - Four-chamber view appears normal.

- Fetal stomach appears normal in size and position.
- Fetal kidneys are normal in size and position.
- Evidence of left sided mild pelviectasis with renal pelvis in transverse measures 4.0 mm... Insignificant... Adv:- Regular follow up..
- Fetal Neurosonography:-
Cerebellum measures 20.4 mm is normal. Vermis normal in size. Cisterna magna normal.. Cavum septum pellucidum normal. Atrium of the lateral ventricle measures 5.7 mm, normal. Choroid plexus normal... Thalami normal. Interhemispheric fissure normal... Fetal brain screening :- normal study...
- No obvious major sonographically detected fetal anomalies.

Conclusion :-

- Single live fetus with changing presentation of maturity
19 Weeks 3 Days...
- Placenta - Fundal, more on left, grade 0 maturity.
- Amniotic fluid adequate for gestational age, AFI- 12.9 cm.
- LMP- 02/05/2022 Menstrual age:- 20 Weeks 0 Days.
- Gestational age corresponds with the menstrual age,
- Minor fetal -face and all musculoskeletal anomalies cannot be rule out by ultrasound.
- I Dr. Sunil S. Kabra declare that while conducting ultrasonography I have neither detected nor disclosed the sex of fetus. Adv:- Anomaly scan at 22 - 24 weeks.



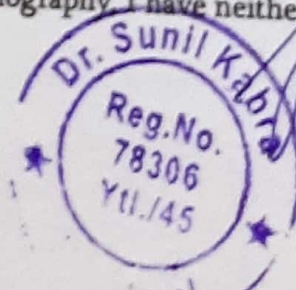

Dr. Sunil Kabra.

