

VISION
DIAGNOSTIC IMAGING CLINIC

X-RAY, 4D SONOGRAPHY & 2D ECHO

HIGH RESOLUTION PHILIPS HD 11 4D
COLOUR DOPPLER & SONOGRAPHY MACHINE

INDT Reg No.: 22/2012



Dr. Avinash O. Kamble

M.B.B.S., D.M.R.D.
Consultant Radiologist & Sonologist
Ex. A. Lect., GMC, NAGPUR.
Reg. No.: 077611



FACILITY AVAILABLE

• Digital Colour Doppler

• 4D Ultrasonography

• Digital Ultrasonography

• Small Part Sonography

• Trans Rectal Ultrasonography

• Fetal Echo

• Digital X-Ray

• HSG

• Urography

• Barium Studies

• USG Guided Biopsy/FNAC

• Trans Vaginal 4D Ultrasonography

• USG Guided Pleural Fluid aspiration

• USG Guided Ascitic Fluid aspiration

• USG Guided liver abscess aspiration

Pt: Mrs. Shubhangi Anupam Ramteke.
Ref: Dr. Sonal Vasnik MBBS, DGO.

Date: 29/09/2022

OBSTETRIC SONOGRAPHY REPORT (NT SCAN)

LMP: 26/06/2022.

GA/LMP: 13 weeks 4 days.

Single live fetus is seen in the uterus.
Cardiac activity is regular. FHR --- 147 b/min.
Fetal movements are seen.
Maturity: CRL: 6.1 cm

Corresponds to 12--13 weeks.

EDD: 11/04/2023

Placenta is located anteriorly.

NT thickness: 0.17 cm.

No e/o Tricuspid regurgitation.

Ductus waveform is normal.

Liquor is adequate for gestation.

Internal os is closed.



Opinion: Single live fetus of maturity 12--13 weeks.

I Dr. Avinash Kamble declare that while undergoing ultrasonography on patient Mrs. Shubhangi Anupam Ramteke, I have neither detected nor disclosed the sex of her foetus to anybody in any manner.

Avinash Kamble

DR. AVINASH KAMBLE
MBBS, DMRD
Consulting Radiologist
Reg. No. 077611

4D / OBST USG
4D TVS USG




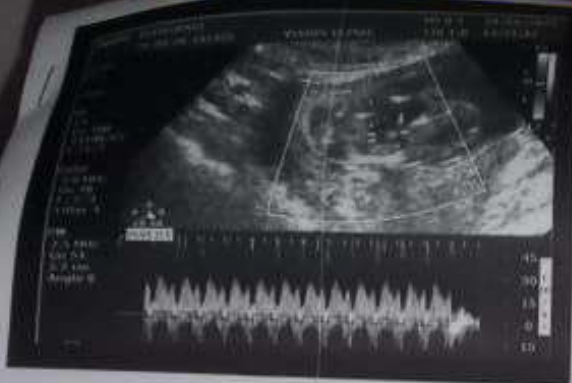

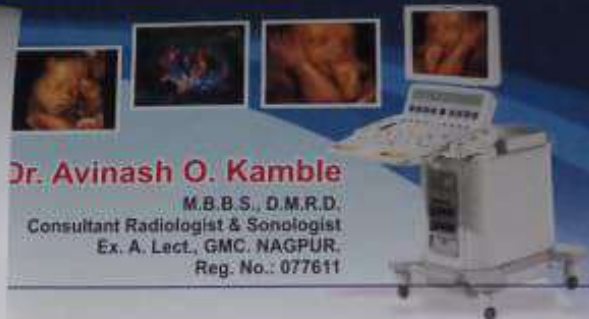

Dr. Avinash O. Kamble
 M.B.B.S., D.M.R.D.
 Consultant Radiologist & Sonologist
 Ex. A. Lect., GMC. NAGPUR.
 Reg. No.: 077611

Ramteke,
 DGO.

Date: 29/09/2022

IV REPORT (NT SCAN).

uterus.
 147 b/min.

3 weeks.



of maturity 12--13 weeks.

at while undergoing ultrasonography on
 im Ramteke, I have neither detected
 is to anybody in any manner.

