



త్రివేణి హాస్పిటల్

TRIVENI HOSPITAL



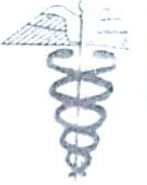

గ్రీన్లాండ్ హాస్పిటల్ గేటు ఎదురుగా, డాక్టర్స్ కాలనీ, నల్లగొండ.

Dr. G. TRIVENI

M.B.B.S., M.S.(Obgy.)

Obstetrician & Gynaecologist

Infertility Specialist

Regd. No. 52814

సంప్రదింపు నెట్లు :

ప్రతిరోజు టా. గం. 10-00 నుండి రాత్రి గం. 7-00 వరకు
ఆదివారం టా. గం. 10-00 నుండి మొ. గం. 2-00 వరకు

డా॥ జి. త్రివేణి

M.B.B.S., M.S.(Obgy.)

ప్రసూతి మరియు స్త్రీల వ్యాధి నిపుణులు

Regd. No. 52814

Cell: 7569550452, 6302900950

faxed: 23287784

Pt.'s Name: K. Sona w/o. Unprakash Vill. Nellore Age 30 Sex F

GPLAD

UNA

Date: 12/10/22

Valid Upto: 26/10/22

Wt : 56 kg

Temp : (N)

PR : 72mt

BP : 100/80mmHg

Heart : S1S2

Lungs : NAD

C/O G. wealun

O/G. G. C. far

PR 80mt

P/A. set fruit per

P/A. set Beek

LMP :

EDD :

S.EDD :

ML :

Consanguinity Yes/No

Menstrual Periods :

Reg/Irregular

DOB 24/04/2002

LMP: 14/07/2022

Adv

Doublemark

TSH

26/10/22/20

T. Post-SR 200cm

15d

T. Vanilla

15d

Syp Goodic
10ml 28mmHg
with

R

1. T. Pan-f

2. T. Bifol

3. T. Benz

+ 15



A Symbol of Amazing Health Care

Aparna Hospital

Scan Centre

Beside Greenland Hospital, Doctors Lane, Ansari Colony, Nalgonda.

Your Trust is Our Strength

Mob : 888 666 87 87

: 888 666 57 57

: 888 666 97 97

: 08682-234555

అపర్ణ హాస్పిటల్

స్కానింగ్ సెంటర్

గ్రీన్ ల్యాండ్ హాస్పిటల్ ప్రక్కన, డాక్టర్స్ లేన్, అన్సారి కాలనీ, నల్గొండ.

డా॥ మూల అపర్ణ రెడ్డి

Reg. No. 51278

Dr. Moola Aparna Reddy

Reg. No. 51278

PT'S NAME : SONIYA AGE : 20Y/F DATE: 12.10.2022

REF BY DR : THIRIVENI MS OBG

EARLY OBG SCAN WITH NT

Uterus bulky with single regular gestational sac

Yolk sac present.

Fetal pole present.

Fetal movements present.

Fetal cardiac activity present FHR : 162 BPM.

Placenta left lateral grade 0 lower segment,

CRL : 5.46 cm 12 weeks 0 days.

EDD : 26/04/2023

NT : 1.70 mm

Nasal bone : 0.16 cm

CX : 3.0 cm

Visualised fetal parts appear normal

Ductus venous doppler show normal forward wave form with spectral pattern without reversal.

Tricuspid shows normal forward flow no regurgitation

Both uterine arteries show normal colour flow & spectral pattern.

E/o end diastolic notches seen ? physiological

Impression : Early gestation of 12 weeks 0 days gestational age with normal NT and normal DV,TV, Uterine arteries spectral forms

advised double marker

DR. RAPARNA
RADIOLOGIST

I Dr.RAPARNA declare that while conducting USG on SONIYA 20Y/F.

I have neither detected nor disclosed the sex of the fetus to anybody in any manner.

Note: all anomalies cannot be ruled out by ultra sound, since assessment of fetal anomalies depends on fetal position, liquor volume and period of gestation at the time of scan. USG has its own limitations. Please correlate clinically. Thanks for referral

Note : The science of the radiological diagnosis is based on the interpretation of various shadows produced by both normal & abnormal tissue. Dissimilar diverse diseases produce similar shadows, hence this report is not for confirmation for the diagnosis and only represents part of professional opinion in some of the various possibilities and number of variables known & unknown does exist.