



అవేణి హాస్పిటల్

TRIVENI HOSPITAL



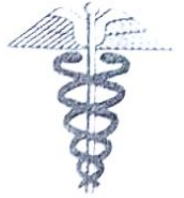

గ్రీన్లాండ్ హాస్పిటల్ గేటు ఎదురుగా, డాక్టర్స్ కాలనీ, నల్లగొండ.

Dr. G. TRIVENI

M.B.B.S., M.S.(Obgy.)
Obstetrician & Gynaecologist
Infertility Specialist
Regd. No. 52814

సంప్రదింపు చేసేటప్పుడు :
ప్రతిరోజు ఉదా. గం. 10-00 నుండి రాత్రి గం. 7-00 వరకు
ఆదివారం ఉదా. గం. 10-00 నుండి మే. గం. 2-00 వరకు

Cell: 7569550452, 6302900950

మొ. 23287851

డా॥ జి. త్రివేణి

M.B.B.S., M.S.(Obgy.)
ప్రసూతి మరియు స్త్రీల వ్యాధి నిపుణులు
Regd. No. 52814

Pt's Name Mrs. Aruna Bellu W/O. G. V. Ravi Kumar Age 20 Sex F

G PLAD

Wt : 56 Kgs

Temp : 98

PR : 82mt

BP : 100/70 mm/Hg

Heart : SIS 2+

Lungs : NAD

16/11/2005

Adv

DM

ANCL

CHP

LMP: 21/07/2002

DOB: 05/01/2002

3MA EB04

CLC LRA

OK GC-Fan
Aglen

PR80lu

PIA. Sqt
Neunb

Pro ut Bulky

Date: 17/10/12

Valid Upto: 21/10/12

LMP : 21/07/12

EDD : 28/04/12

S.EDD :

ML : 1.5 Yr

Consanguinity Yes/No

Menstrual Periods : Reg

3 1/2 - 4 months

3 1/2 - 4 months

3 1/2 - 4 months

P.P

R

1. T. Pan-D
1 - 30

2. T. Shalcey
+ 30

3. T. Folvite
1 30

4. T. Pelt-gr
1 - 30

Moie post Powder
Emul

Kalpana

First Trimester Screening Report

Perinatal Medicine and Scan Center

Protecting the Precious...

MRS ANUSHA BEGUM

Date of birth : 05 January 2003, Examination date: 17 October 2022

Address: NALGONDA

Hospital no.: KFC4551

Mobile phone: 9573531672

Referring doctor: TRIVENI

Maternal / Pregnancy Characteristics:

Racial origin: South Asian (Indian, Pakistani, Bangladeshi).

Parity: 0.

Maternal weight: 56.0 kg; Height: 152.0 cm.

Smoking in this pregnancy: no; Diabetes Mellitus: no; Chronic hypertension: no; Systemic lupus erythematosus: no; Antiphospholipid syndrome: no; Patient's mother had preeclampsia: no.

Method of conception: Spontaneous;

Last period: 21 July 2022

EDD by dates: 27 April 2023

First Trimester Ultrasound:

US machine: E 6. Visualisation: good.

Gestational age: 12 weeks + 4 days from dates

EDD by scan: 27 April 2023

Findings
Fetal heart activity
Fetal heart rate
Crown-rump length (CRL)
Nuchal translucency (NT)
Biparietal diameter (BPD)
Ductus Venosus PI
Placenta
Amniotic fluid

Alive fetus
visualised
153 bpm
60.0 mm
1.5 mm
20.0 mm
0.800
posterior low
normal

Chromosomal markers:

Nasal bone: present; Tricuspid Doppler: normal.

Fetal anatomy:

Skull/brain: appears normal; Spine: appears normal; Heart: Appears normal; Abdominal wall: appears normal; Stomach: visible; Bladder / Kidneys: visible; Hands: both visible; Feet: both visible.

Uterine artery PI: 0.50 equivalent to 0.300 MoM
Endocervical length: 36.0 mm

Risks / Counselling:

Patient counselled and consent given.

Operator: Lekkala Kalpana, FMF Id: 173593

Condition	Background risk	Adjusted risk
Trisomy 21	1: 1090	<1: 20000
Trisomy 18	1: 2613	1: 13654
Trisomy 13	1: 8209	<1: 20000
Preeclampsia before 34 weeks		1: 2249
Fetal growth restriction before 37 weeks		1: 158

Page 1 of 2 printed on 17 October 2022 - MRS ANUSHA BEGUM examined on 17 October 2022.
8-2-71/1/1, గ్రేస్ లాండ్ హాస్పిటల్ ఎదురుగా, డాక్టర్స్ కాలనీ, నల్లగొండ - 508 001. తెలంగాణ

For Appointment : ☎ +91 8522 856 854 | +91 9704 234 016