

SAI HOSPITAL. SINDEWAHI
SAI HOSPITAL. NEAR POLICE STATION SINDEWAHI
DIST.-CHANDRAPUR 13 OCT 2022

OB Report

Patient ID:

Name: SAMBODHI BORKAR
Weight: 0
LMP: 18/07/2022

Age: 24
Patient ID:
GA: 12W3D

Height: 0
One Fetus
EDD: 24/04/2023

Date - 13-10-22

US Picked & Impressions
OBSTETRICS II

1. Single viable preg. in CHANGING LIE
2. Placenta LOWER. NOT PREVIA segment, POSTERIOR Gr. 0-1
3. Amniotic Fluid is ADEQUATE for gestational age
4. Foetal nasal bone, heart [ADV FOETAL ECHO]; brain, limbs buds and spine well seen. I.O-CLOSED.
NT-1.7 CM. CX- 2.35 CM
- FHR- 192 BPM
5. Mean gestational age 12W1D wks. CRL- 5 CM
6. Expected foetal weight 33 gms.
7. sonic EDD- 26-04-2022

OPINION:-

Single live intrauterine pregnancy of G.A.- 12W1D .by- CHANGING LIE presentation.

placenta- POSTERIOR. LOW LYING .AFI- ADEQUATE . NO Cord around neck in present scan.

This is not a medicolegal document

Not all congenital anomalies get detected by USG.

(Adv. Anomaly Scan - 19-22wks)

In this screening Scan all foetal anomalies may not necessarily be detected at every Examination due to technical difficulties or fetal position not valid for medicolegal purpose. I have neither detected nor disclosed the sex of the fetus to anybody.

Referral Doctor: DR. SHWETAL
ADGUDWAR (BANDAWAR)

Reported by Dr.: DR. SHWETAL
ADGUDWAR (BANDAWAR)

13/10/2022

Dr. Mrs. Shwetal Bandawar
M.B.B.S., Dip. G.O.
R. No. 2002/052274
CONSULTING OBST & GYNAECOLOGIST
F.C.P.N.D.T. No.

SAI HOSPITAL. SINDEWAHI

SAI HOSPITAL. NEAR POLICE STATION SINDEWAHI

DIST.-CHANDRAPUR

OB Report

Name: SAMBODHI BORKAR
Weight: 0
LMP: 18/07/2022

Age: 24
Patient ID:
GA 12W3D

Height: 0
One Fetus
EDD: 24/04/2023

73 OCT 2022 Patient ID:
Date: 13-10-22



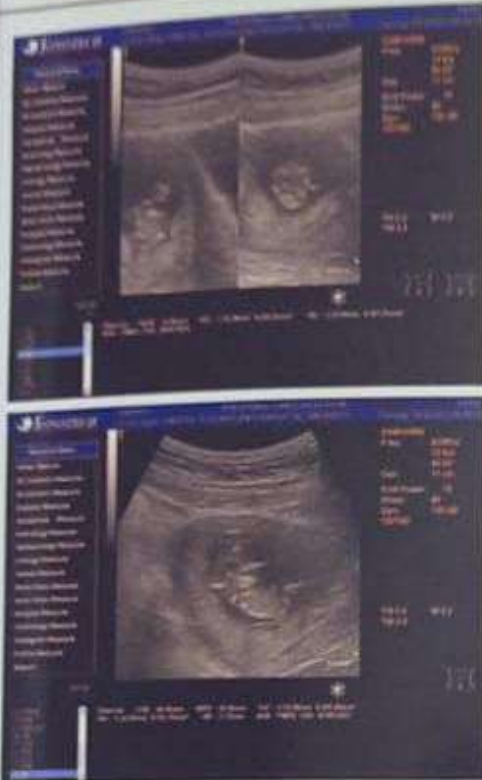

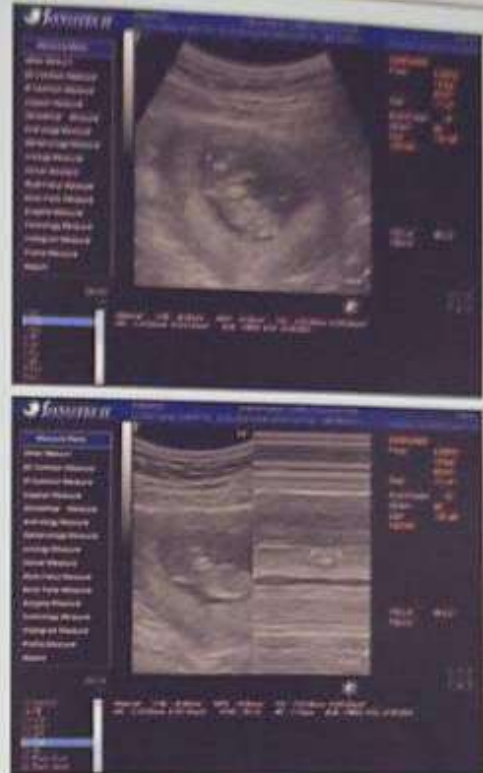

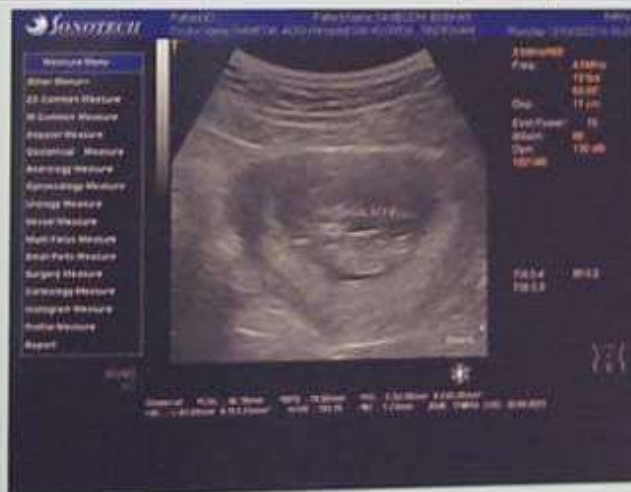

US Picked & Impressions

Referral Doctor: DR. SHWETAL
ADGUDWAR (BANDAWAR)

Reported by Dr.: DR. SHWETAL
ADGUDWAR (BANDAWAR)
13/10/2022

Dr. Mrs. Shwetal Bandawar
MBBS, D.G.O.
R. No. 3802/052274
CONSULTING GYN & ULTRASOUND
PCPDT No. 12