

త్రివేణి హాస్పిటల్

TRIVENI HOSPITAL



గ్రీన్లాండ్ హాస్పిటల్ గేటు ఎదురుగా, డాక్టర్స్ కాలనీ, నల్లగొండ.

Dr. G. TRIVENI
M.B.B.S., M.S.(Obgy.)
Obstetrician & Gynaecologist
Infertility Specialist
Regd. No. 52814

సంప్రదించు వేళలు :
ప్రతిరోజు ఉ. గం. 10-00 నుండి రాత్రి గం. 7-00 వరకు
ఆదివారం ఉ. గం. 10-00 నుండి మ. గం. 2-00 వరకు

Cell: 7569550452, 6302900950

23595467

డా॥ జి. త్రివేణి

M.B.B.S., M.S.(Obgy.)
ప్రసూతి మరియు స్త్రీల వ్యాధి నిపుణులు
Regd. No. 52814

Pt.'s Name Ms Deepika W. S. S. Vill. N. Kondra Age 26 Sex F

GPLAD

E S M A

Date: 2/11/22

Valid Upto: 16/11/22

Wt: 51 kg

Temp: 100

PR: 82 bpm

BP: 100/70 mm/Hg

Heart: S1S2 (+)

Lungs: NAD

PFM @
CCO Pain abd on t off

OIE G. Pan
Afler

P/A - ut 22-24w

FHS @

Lig @

P/M. Cerebrum
& closed

LMP: 7/06/22

EDD: 14/3/23

S.EDD:

ML: 4-4yr.

Consanguinity Yes/No: No

Menstrual Periods: 6 days

Reg: Irregular

I - 2 months (aborted)

U - P & P

LMP: 07/06/2022

DOB: 22/06/1995

Consult
G. Surgeon in U/O
inflamed appendix

R

1. T. Pan - A

1 - 15d

2. T. Liver &

1 - 15d

3. T. Stomach

+ 15d

4. Mac prot par

5. Sp. Cerebrum



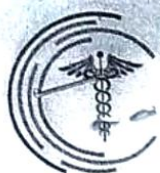

PRIME SCAN CENTRE

DIAGNOSTICS & POLY CLINIC

23595467

Beside Kadimi Hospital,
Doctor's Colony,
NALGONDA-508 001 (TS)
primediagnosics.nlg@gmail.com
www.primescancentre.com
Ph: 93465 06085, 9705344683

PT NAME: MRS. DEEPIKA

REF BY: DR.SHOBA RANI MS

AGE/SEX: 26 YRS/F

DATE: 2-Nov-22

REAL TIME ULTRASOUND ANTENATAL- TIFFA

FINDINGS:

Single live intrauterine fetus in **Breech** presentation at present.

Placenta: fundal, posterior, upper segment with grade I maturity.

Cervical length--- 3.3 cm, internal os closed

Fetal movements are active at time of scan.

Fetal cardiac activity - **154 bpm** and regular.

Amniotic fluid Adequate for the gestational age.

FOETAL BIOMETRY

B.P.D : 53 mm corresponding to 22 weeks 3 days

H.C : 196 mm corresponding to 22 weeks 0 days

A.C : 173 mm corresponding to 22 weeks 3 days

F.L : 38 mm corresponding to 22 weeks 2 days

Estimated fetal weight (EFW): **488** +/- 71 grms.

GA: 22 WEEKS 2 DAYS

EDD according to U/S: 06-03-2023.

Cntd...

RIME SCAN CENTRE

DIAGNOSTICS & POLY CLINIC

Beside Kadimi Hospital,
Doctor's Colony,
NALGONDA-508 001 (TS)
primediagnosics.nlg@gmail.com
www.primescancentre.com
Ph: 93465 06085, 9705344683

The visualized fetal head cardiac chambers, stomach, urinary bladder, spine, CV junction and extremities are unremarkable at this gestational age.

Cerebellum - visualized.
Both orbits - visualized.
Cerebral ventricles - Visualized.

Single echogenic cardiac focus noted in left ventricle

Fetal face - visualized.
CV junction - visualized.
Fetal spine - visualized.
Sacrum - visualized.
Four chamber view of heart- visualized.

Diaphragm - visualized.
Fetal stomach - visualized.
Both kidneys - visualized.

B/L mild pyelectasis (Renal pelvis AP diameter RT: 5.0 mm, LT: 5.4 mm)

Fetal liver - visualized.
Urinary bladder - visualized.
Upper limbs - visualized.
Lower limbs - visualized.
Extremities of limbs - evaluated.
Umbilical cord - visualized.

IMPRESSION:

1. SINGLE LIVE INTRAUTERINE FETUS OF AVERAGE GESTATIONAL AGE 22 WEEKS 2 DAYS IN BREECH PRESENTATION.
2. SINGLE ECHOGENIC CARDIAC FOCUS IN LEFT VENTRICLE (MINOR MARKER)
3. B/L MILD PYELECTASIS (MINOR MARKER)

SCREENING OF MATERNAL ABDOMEN SHOWS :

INFLAMMED APPENDIX , MEASURING 8.6 mm IN DIAMETER
INFLAMMED CAECAL BASE NOTED

Suggested follow-up scan for progressive anomalies

FOR EXACT EVALUATION OF SUSPECTED IUGR SERIAL SCANS ARE HELPFUL
IN SPITE OF SINCERE SEARCH, ABNORMALITIES CAN BE MISSED DUE TO TECHNICAL FACTORS.
FOR DETECTING MULTIPLE GESTATIONS, EARLY SCANS FROM 10 WEEKS ARE NECESSARY.
DETERMINATION OF FETAL SEX IS ILLEGAL [SECTION ACT 1994] -
IN BOH WITH HTN, DOPPLER STUDIES ARE HELPFUL IN EVALUATING VIABILITY.
THIRD TRIMESTER SCAN IS NOT FOR FETAL ANOMALIES.
CARDIAC ANOMALIES CAN NOT BE RULED OUT. SUGGESTED TIFFA SCAN FOR CARDIAC EVALUATION.
I HAVE NOT DISCLOSED THE SEX OF THE FETUS TO ANYBODY IN ANY MANNER.

[This is professional opinion, please correlate with other necessary investigation. clinical examination]


DR.CH.PRASHANTH REDDY
MBBS, DMRD
REGD NO: 63302
CONSULTANT RADIOLOGIST

OUR FACILITIES: CT Scan, Ultrasound, Colour Doppler, Digital X-Ray,
Computerized Laboratory