



॥ श्रीकृष्ण ॥

॥ ॐ नमो भगवते वासुदेवाय ॥

॥ श्री श्रीराधागोपीनाथ रोगचिकित्सा मंदिर ॥

डोळ्यांच्या मोतीबिंदू इ. ची शस्त्रक्रिया
सोय
उपलब्ध



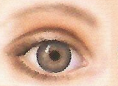

बोरकर मल्टिसेशालिटी हॉस्पिटल

रजि.नं. 943 (N.M.C.)

डॉ. अतुल अनिल बोरकर

M.B.B.S. (जनरल प्रॅक्टिशनर)

D.O.M.S. (नेत्ररोग तज्ञ)

C.P.O.S. (तिरळेपना, बालनेत्र रोग तज्ञ)

- Ex. Ophthalmic Surgeon
Civil Hospital, Wardha
- Ex. Register
Mahatme Eye Bank & Eye Hospital, Nagpur
- Ex. Fellow in Paediatric Ophthalmology & Strabismology
Anuradha Eye Hospital, Sangli (M.S.)
Regd. No. 2001020975



डॉ. गायत्री अतुल बोरकर

M.B.B.S., D.G.O. (स्त्री व प्रसूती रोग तज्ञ)

- Ex. Consulting Gynaecologist
Daga Hospital, Nagpur
Matruseva Sangh, Mahal, Nagpur
- Ex. Gynaecologist
Civil Hospital, Bhandara
Reg. No. 2001020810

बोरकर हॉस्पिटल, 31 शिवांगी ले-आऊट, इंगोले चौक, मुडेच्या शाळेजवळ, हुडकेश्वर रोड, नागपूर. मो. 09923817745

उपलब्ध सुविधा

स्त्री रोग:-

- नॉर्मल डिलीव्हरी
- सिझेरियन शस्त्रक्रिया
- गर्भाशयाची शस्त्रक्रिया

नेत्र रोग:-

- बिनटाक्याची, बिना सुंधणीची
मोतीबिंदू शस्त्रक्रिया (Phaco)
व कृत्रिम लेन्स प्रत्यारोपण
- काचबिंदू उपचार व शस्त्रक्रिया
- तिरळेपणा शस्त्रक्रिया

इतर :-

- जनरल सर्जरी
- अस्थिरोग उपचार व शस्त्रक्रिया
- उच्चरक्तदाब
- मधुमेह
- हृदयरोग
- दमा
- टि.बी. उपचार
- एक्स-रे
- रक्त तपासणी
- लसीकरण
- सोनोग्राफी

॥ श्रीहरिःशरणम् ॥

दिनांक :

05/10/22

Anamika Bhawke,

Dr of Birth - 27/11/88

27/11/1988

Wt 42.75

LMP - 31/08/2022

USG - unaltered

Adv

double marker test

Dr



BALAJI
X-Ray & Sonography
Center

Dr. Sandeep Dhote
MBBS, DMRD, DNB, FRCR (London)
(Consultant Radiologist)

Plot No. 19/B, Besides Sadachar Hall,
Sadachar Society, Dattawadi,
Nagpur - 440 023 Ph. No.: 9422163178
Email: sandipdhote@gmail.com

SONOGRAPHY OF PELVIS

Name: Mrs. Anamika Bhowte

34Yr/F

Date: 20/10/2022

Ref by: Dr. Vidya Sutaone MBBS, MD

LMP: 31/08/2022

EDD (BY LMP): 07/06/2023

GA (BY LMP): 07wks 01days

GA (BY USG): 07wks 03days

Urinary bladder is partially distended.

There is evidence of a single intrauterine gestational sac noted with a fetal pole within.

Gestational sac is regular with smooth margins.

Cardiac activity is well appreciated in fetal pole. FHR ~ 159b/m

CRL : 12.7mm

The average sonic maturity of gestation corresponds with 07weeks 03days.

Secondary yolk sac is ~ 4.1mm in diameter and appears normal.

Desidual reaction is normal.

Cervical length is 3.2 cm and the internal os is closed.

Both ovaries are normal in size, shape and echotexture.

No evidence of free fluid noted in pelvis.

Opinion:

- **Single live intrauterine gestation of sonic maturity 07weeks 03days**

Suggested Follow up USG After 4-5 weeks

I, **Dr. Sandeep A. Dhote**, declare that while conducting ultrasonography on **Mrs. Anamika Bhowte**, I have neither detected nor disclosed the sex of her fetus to anybody in any manner.


Dr. Sandeep Dhote
DMRD, DNB
(Consultant Radiologist)