



॥ श्रीकृष्ण ॥
॥ ॐ नमो भगवते वासुदेवाय ॥
॥ श्री श्रीराधागोपीनाथ रोगचिकित्सा मंदिर ॥

डोळ्यांच्या मोतीबिंदू इ. ची शस्त्रक्रिया
सोय
उपलब्ध



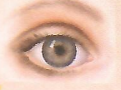

बोरकर मल्टिस्पेशालिटी हॉस्पिटल

रजि.नं. 943 (N.M.C.)



डॉ. अतुल अनिल बोरकर

M.B.B.S. (जनरल प्रॅक्टिशनर)

D.O.M.S. (नेत्ररोग तज्ञ)

C.P.O.S. (तिरळेपना, बालनेत्र रोग तज्ञ)

● Ex. Ophthalmic Surgeon
Civil Hospital. Wardha

● Ex. Register

Mahatma Eye Bank & Eye Hospital, Nagpur

● Ex. Fellow in Paediatric Ophthalmology & Strabismology

Anuradha Eye Hospital, Sangli (M.S.)

Regd. No. 2001020975

डॉ. गायत्री अतुल बोरकर

M.B.B.S., D.G.O. (स्त्री व प्रसूती रोग तज्ञ)

● Ex. Consulting Gynaecologist
Daga Hospital, Nagpur
Matruseva Sangh, Mahal, Nagpur

● Ex. Gynaecologist
Civil Hospital, Bhandara
Reg. No. 2001020810

बोरकर हॉस्पिटल, 31 शिवांगी ले-आऊट, इंगोले चौक, मुडेच्या शाळेजवळ, हुडकेश्वर रोड, नागपूर. मो. 09923817745

उपलब्ध सुविधा

स्त्री रोग:-

- नॉर्मल डिलीव्हरी
- सिझेरियन शस्त्रक्रिया
- गर्भाशयाची शस्त्रक्रिया

नेत्र रोग:-

- बिनटोक्याची, बिना सुंधणीची मोतिबिंदू शस्त्रक्रिया (Phaco) व कृत्रिम लेन्स प्रत्यारोपण
- काचबिंदू उपचार व शस्त्रक्रिया
- तिरळेपणा शस्त्रक्रिया

इतर :-

- जनरल सर्जरी
- अस्थिरोग उपचार व शस्त्रक्रिया
- उच्चरक्तदाब
- मधुमेह
- हृदयरोग
- दमा
- टि.बी. उपचार
- एक्स-रे
- रक्त तपासणी
- लसीकरण
- सोनोग्राफी

॥ श्रीहरिःशरणम् ॥

दिनांक :

10th April 2022 (श्रीमती मोक्ष) 15/11/22
2840/H

At of Birth - 6/11/1994

Weight - 76 kg

L.m.r - 8/8/2022

Adv

7th April marker here

ANC (D)

G- 2343 6063
P- 2343 6064
R- 2343 6078
U/R- 2343 6075

NP067

PARATE DIAGNOSTIC CENTRE

Dr. Asmita Parate (Nimje)

M.B.B.S., DMRD (Mumbai)
Consultant Radiologist
Reg. No. : 2004/02/1122

Dr. Sandeep Parate

M.D. PATHOLOGY (Mumbai)
Consultant Pathologist
Reg. No. : 2004/09/3454
Mob. : 9323373729, 8055376837

Facilities : Sonography ▶ Digital X-Ray ▶ Colour Doppler ▶ Histopathology ▶ Cytology ▶ Haematology ▶ Biochemistry ▶ Microbiology

Patient's Name : Mrs. Yogita Bhoyar
Age : 30 Years / Female
Referred by : Dr. Gayatri Borkar Madam
Examination : USG - ANC (NT Scan)
Date : 09/11/2022
LMP : 08/08/2022 Corresponding to 13 wk 2 days .

- =====
- #> Single live intra-uterine pregnancy
 - #> Fetal body movements & cardiac activity appears normal.
 - #> CRL 77 mm - 13 weeks - 5days
CGA - 13 weeks, 5 days .
NT - 1.3 mm.
Nasal bone is normal.
Ductus venosus flow is normal.
 - #> Placenta posterior 1.7cm from internal os.
 - #> Liquor is adequate for the period of gestational age.
 - #> No obvious demonstrable congenital anomalies for this gestational age.
 - #> Internal os closed. Cervix (3.7cm) appears normal .
 - #> Fetal heart rate -138 BPM.
 - #> EDD by CGA :15/05/2023
 - #> right uterine artery PI- 0.8 , Left uterine artery PI- 0.9 , normal.

IMPRESSION:

- A single live intrauterine fetus of sonic gestational age of 13 weeks, 5 days .

Follow-up is suggested at 18 to 22 weeks to r/o congenital anomalies.

Declaration: I undersigned declared that while conducting this Ultrasonography study on the patient I have not disclosed the sex of fetus to any one in any manner.

DR. ASMITA NIMJE (PARATE)
M.B.B.S , D.M.R.D. [Radiodiagnosis] [Mumbai]
(Consultant Radiologist and Sonologist))

Note: All congenital malformations cannot be rule out at this gestational age. Detection of congenital malformation depends on the position of fetus at the time of evaluation.