

Shaibi kumari

Ag-25/11

Dr- Amita Bharti

Test $\rightarrow$ Dault marks test

Barcode $\rightarrow$ L0833183

Wt :- 6 kg

Ht :- 5.3 ft

LMP :- 12/08/22

D.O.B $\rightarrow$ 29/01/1998

Mob $\rightarrow$ 9308751002



PNDT/PAT-435/2013

Mob.: 9835491585, 9835217474

SHREE DIAGNOSTICS

Choudhary Sweets Lane, Near UCO Bank, Samanpura, Raja Bazar, Patna-800014

REPORT OF M-MODE / 2 - DIMENSIONAL / DOPPLER / COLOUR FLOW MAPPING /
CONTRAST ECHOCARDIOGRAPHY,Name : **MRS. SHAIBI SHARMA**

LMP: - 12.08.2022

Date : 21.11.2022

Age Years

Refd By : **DR. AMITA BHARTI**

MBBS,MS

USG FOR FETAL WELL BEING(NT SCAN)

UTERUS -

Gravid uterus with a single live intrauterine fetus of
CRL— 62.5mm corresponding with 12wks 5days of gest.age in variable lie .
FHR— 152beats/min
E.D.D— 31.05.2023
Y.SAC—seen.
Nuchal translucency—1.39mm.Nasal Bone-2.3mm.
Cervix— 3.3cm.
Int.os-closed.
Placenta— Anterior, grade '0'.



- IMPRESSION: (1)Single live intrauterine fetus of 12wks 5days of gest.age.
(2)Nuchal translucency—1.39mm Nasal Bone—2.3mm.
(3)Normal continuous flow pattern seen in ductus venosus.
(4)Fronto-maxillary facial angle—85 degrees.
(5)Low resistance flow seen in both uterine arteries.Right ut. art. — PI- 1.31
Left ut. art. — PI-1.42
(6)Intracranial translucency—1.6mm.
(7)No evidence of tricuspid regurgitation noted.

I, Mrs. SHAIBI SHARMA declare that while undergoing ultrasound, I do not want to know the sex of my fetus.

I DR. JAISHREE declare that while conducting ultrasound on Mrs. SHAIBI SHARMA I have neither Detected nor disclose the sex of her fetus to anybody in any manner.

Radiologist

Dr. Jaishree
MBBS,DMRD
Reg. no BCMR 31018

Note: This study does not guarantee detection of all congenital anomalies. Detection of fetal anomalies depends on the gest. age, fetal position, adequacy of liquor & other variables at the time of scanning. An anomaly can also be missed due to changing fetal position, p. in relation to fetal limbs & heart. Hence all congenital anomalies may not be detected on a single scan. This study does not include fetal echo. Hence cardiac anomaly cannot be entirely excluded.

Dr. Jaishree
M.B.B.S., D.M.R.D.
CONSULTANT RADIOLOGIST
& SONOLOGIST

Facilities : • ECG • Digital X-Ray (300 MA Siemens) • All Contrast Studies (IVP, RUGU-MCU, HSC etc.)
• USG (Ultrasound) • Colour Doppler • Echo Doppler • Trans Vaginal USG (TVS) • Vascular Doppler • TMT • PFT • Holter
Time : 9.30 AM to 7.30 PM (Monday to Saturday), 9.30 AM to 1.30 PM (Sunday)

(Please co-relate clinically. not for medico-legal purpose)





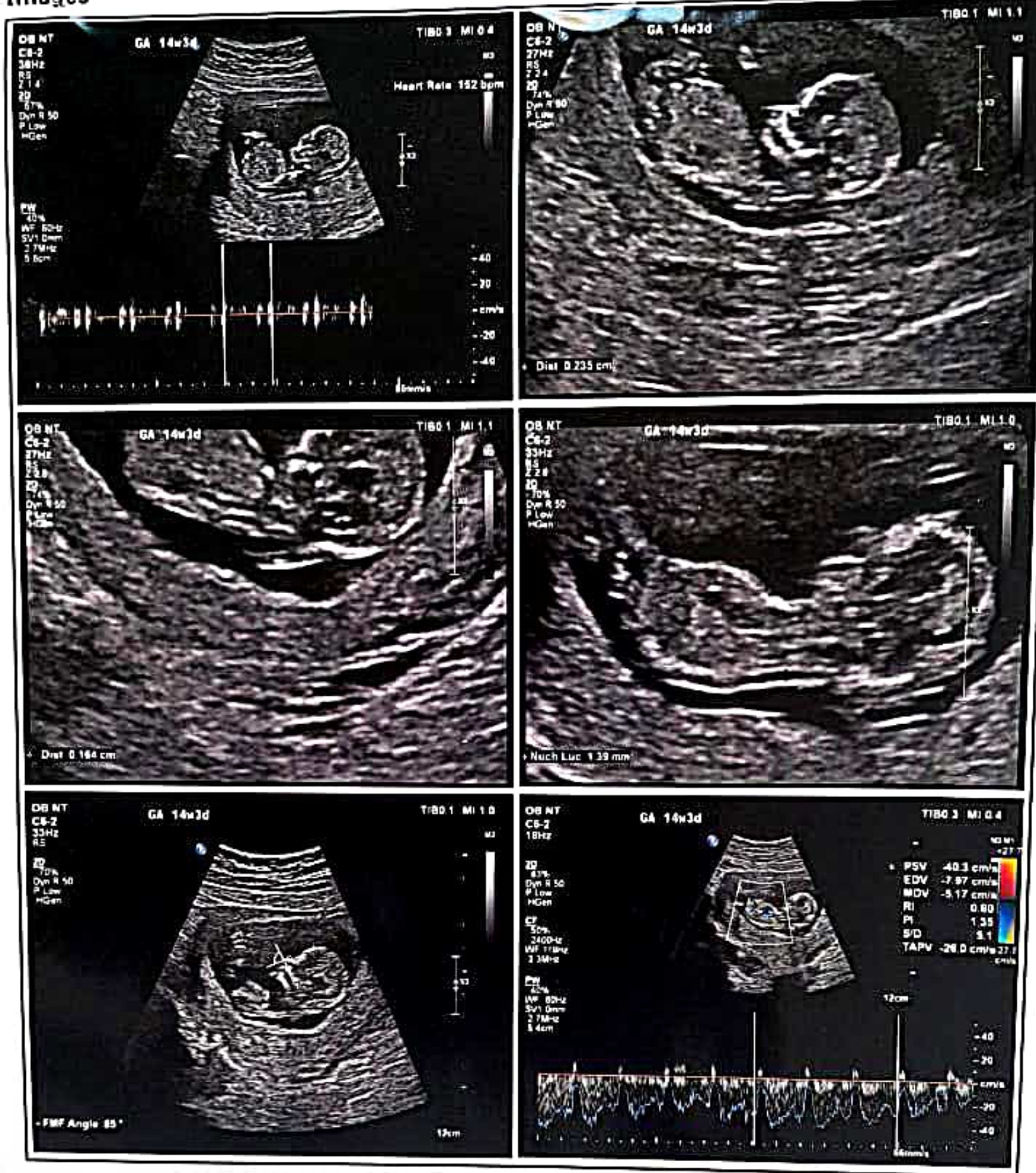

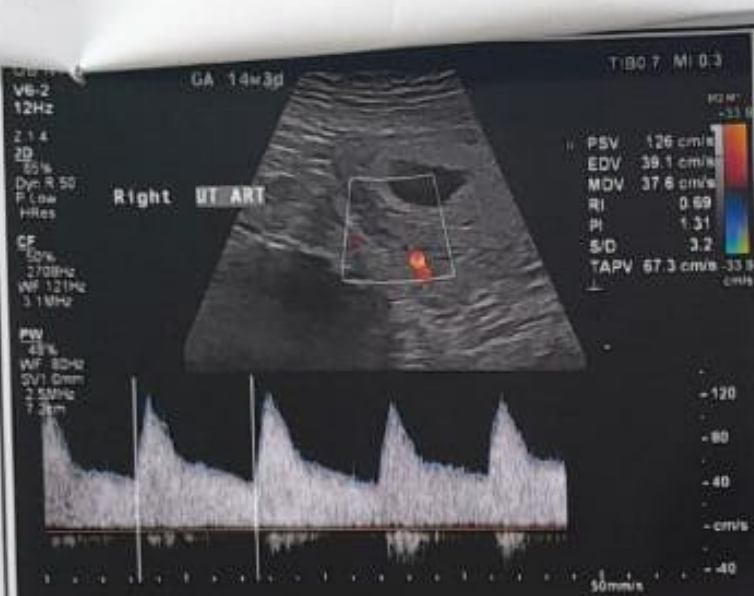

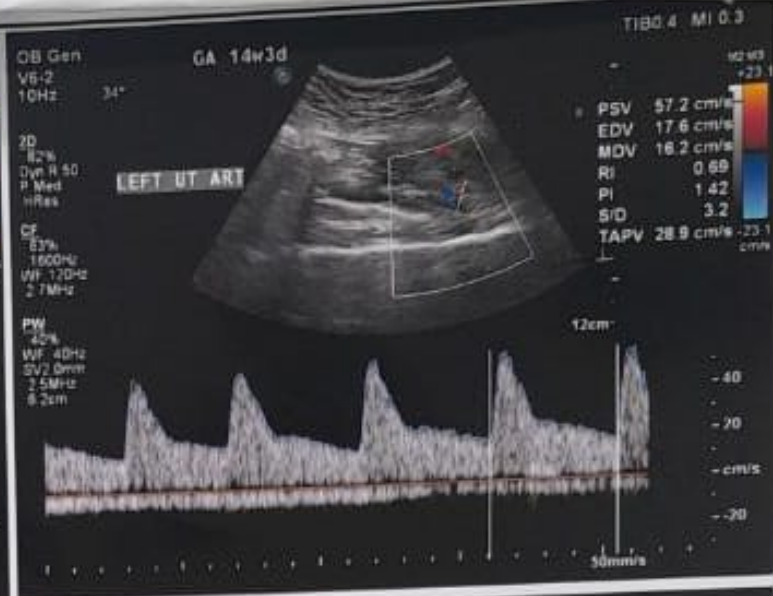

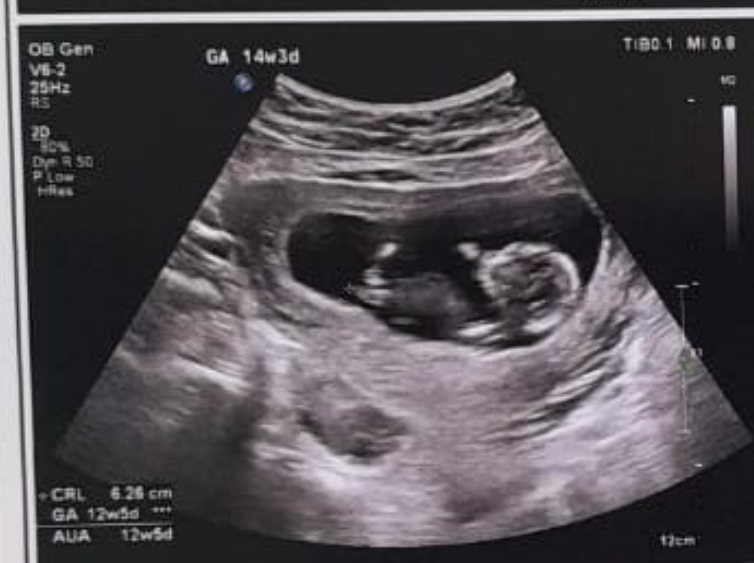

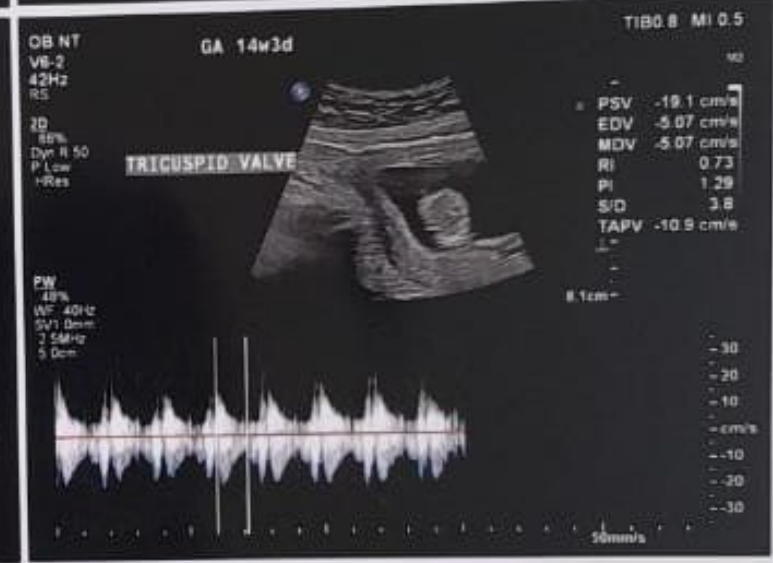

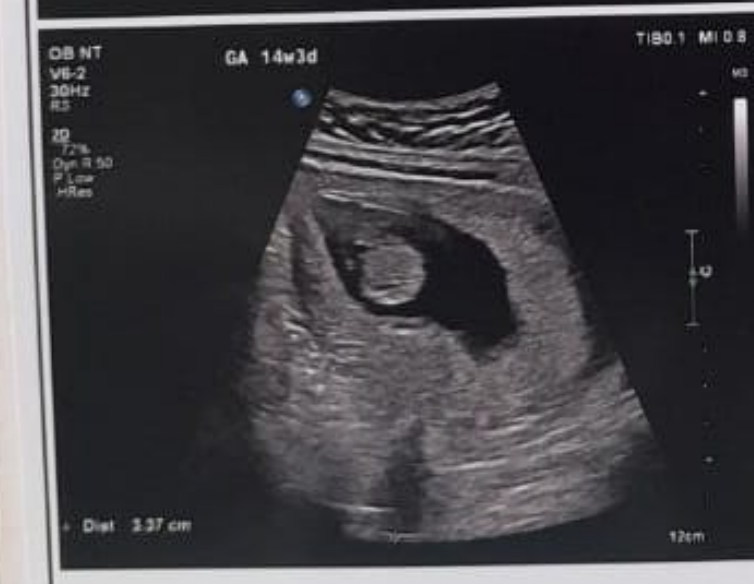

Patient Demographics

SHAIBI SHARMA [F], DRAMITA BHARTI

Study Date: 21/11/2022

Patient ID: 37591320221121

Age: Gender:

OB Summary

Ask: 14w3d Etophone: 21/11/2022

Calc MFP: 14w3d KHP MFP: 14w3d

IMP: 12/11/2022 Fetus Count: 1

DOB: 14/05/2021 (F)

OB Measurements and Calculations

Fetal Measurements

Fetal Biometry and Growth

	Me	12w3d	Range	Ref	SD	Growth Status
CRL	4.21 cm	12w3d				
Head Circ	1.29 cm					
FMR Angle	85°					

Signatures

Signature: Date:

Signature: Date:

SHAIBI SHARMA [F] 37591320221121 21/11/2022 Created: 02:27PM 21/11/2022 1/1



एडभांस ऑर्थोपेडिक एण्ड मेटरनिटी सेन्टर



पाटलिपुत्रा स्टेशन, पानी टंकी के सामने, गाँधी नगर, आशियाना नगर, पटना

Contact No.- 8507604849, 9006982665

डॉ० अमिता भारती
Dr. Amita Bharti

M.B.B.S. (Hons.)
M.S. (Gyne & Obst.) PMCH (Patna)
Trained in Infertility & Ultrasound
Senior Resident -PMCH Patna

स्त्री एवं प्रसूति रोग विशेषज्ञ

Timing - 10.00 AM - 2.00 PM

BCMR-34221



24 घंटे सेवा उपलब्ध है।
फीस 25 दिन पर लगेगा।

डॉ० पी० के० झा
Dr. P. K. Jha

M.B.B.S. M.S. (Ortho)
PMCH Patna

हड्डी, जोड़ एवं नस रोग विशेषज्ञ

Timing - 10.00 AM - 2.00 PM
4.00 PM - 7.00 PM

BCMR-33222

Name Shaili Kumari Age

Address Maner Weight 61 Kg Pulse B.P. 100/60

Regd. No. EDD - 19.05.2023 Date 21.11.2022

C/O 3 months pregnancy; come for ANC.

G/E P+, E, O' chest
CVS 3NAB

NT scan
serum marker
test

P/A ut palpable

for 1. Review & report

2. Tab. Lincogen 2-1X2

3. Tab. cal 360 - 1X1

4. Tab. cobradex - 1X1

TCA 1 month

1 month

बिहटा क्लिनिक :- बिहटा चौराहा, आरा रोड, प्रत्येक बुधवार एवं शनिवार 12:00 AM से 4:00 PM तक
पटना क्लिनिक :- प्रत्येक दिन सुबह 9:00 AM से 1:00 PM बुधवार एवं शनिवार छोड़कर

स्वास्थ्य कार्ड पर बी० पी० एल० मरीजों का मुफ्त ईलाज

आयुष्मान भारत के तहत गोल्डेन कार्डधारी को मुफ्त ईलाज एवं ऑपरेशन की सुविधा।