

DHOKEY HOSPITAL

SONOGRAPHY REPORT

NAME : Maya Gadge AGE: 29 yrs DATE: 14 / 11 / 22

LMP: / / 22 EDD: 12 / 5 / 22

Single live foetus in the uterus with VERTEX presentation.

Foetal cardiac activity regular with heart rate of 148 b/min

Foetal movements are normal.

BPD: mm : 14 weeks 2 days

HC: mm : 14 weeks 1 days

FL: mm : 14 weeks 4 days

AC: mm : 14 weeks 3 days

AVERAGE MATURITY: 14 weeks 3 days . Estimated foetal weight : 181 gm

SONIC EDD : 12 / 5 / 22

Amniotic fluid : ADEQUATE for this gestation. AFI : 13.4

PLACENTA grade 1 lower segment . POSTERIOR wall.

No placental separation or retroplacental clot

No demonstrable congenital anomalies seen .

[not all congenital anomalies can be detected by USG]

Cervical length is normal. Internal os closed . No cord around neck.

OPINION: Single live foetus with VERTEX presentation with average maturity of
14 weeks 3 days.

[I have neither detected nor disclosed the sex of her foetus to anybody in any manner]

DR BHARATI DHOKEY

Dr. Bharati Dhokey
M.B.B.S., M.D.
Obstetrician

Handwritten:
Anomaly Scan at
18-19 wks



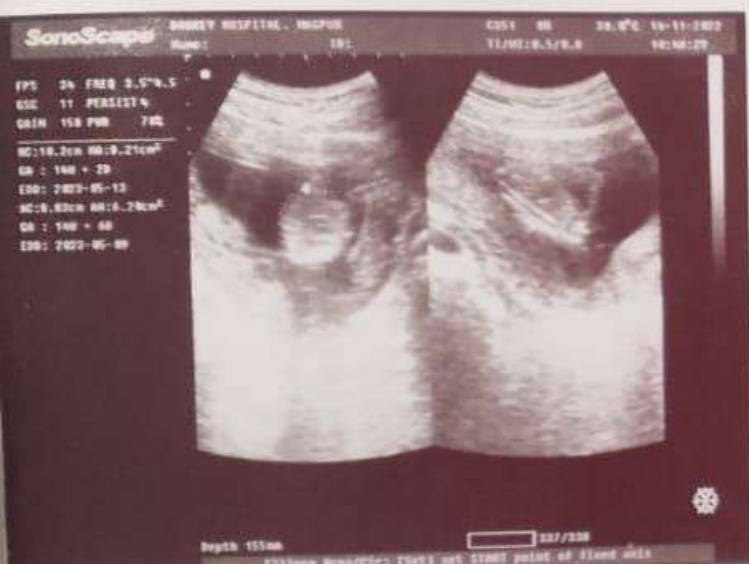

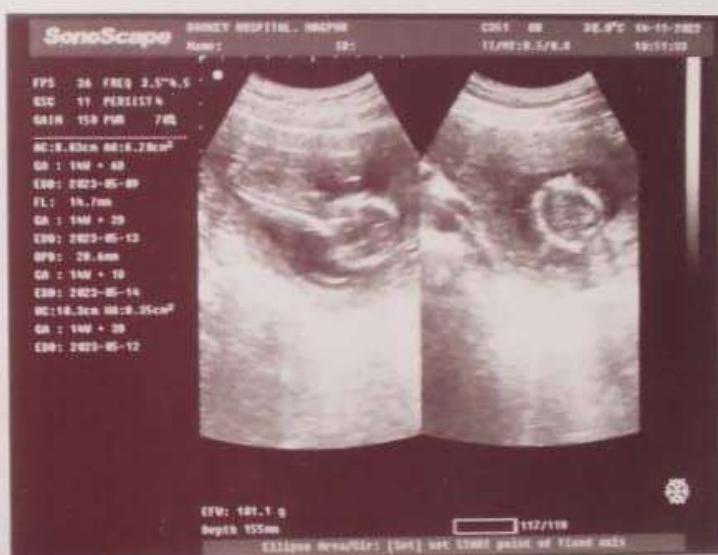

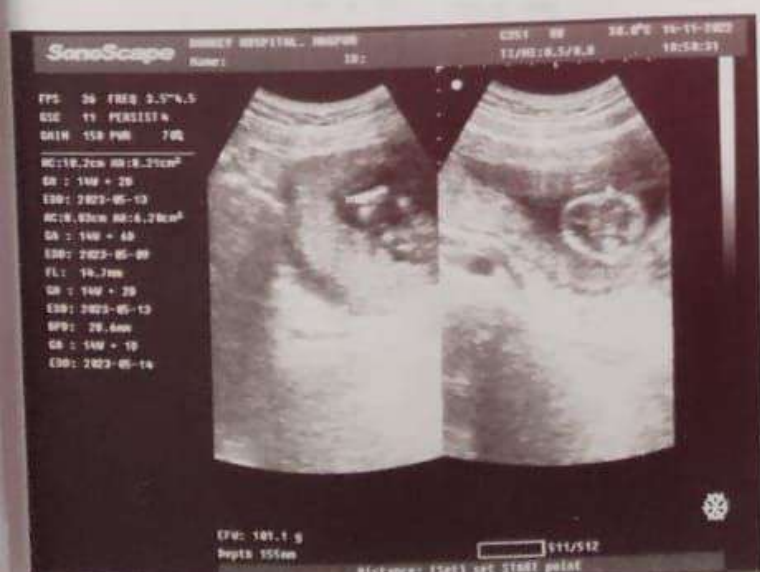

Report

Hospital: SHREY HOSPITAL, MADRAS Date: 10-11-2002 10:54:34

Name: Sex: F Weight: 0 kg
 ID: Age: Weight: 0 kg
 BMI: 0.00

GA	HC	AC	FL	OFD	HC/AC	FL/OFD
14W	18.2cm	6.25cm ²	14.7mm	20.6mm	1.12	0.72
15W	20.0cm	7.5cm ²	16.0mm	22.0mm	1.12	0.72
16W	21.8cm	8.8cm ²	17.3mm	23.3mm	1.12	0.72
17W	23.6cm	10.1cm ²	18.6mm	24.6mm	1.12	0.72
18W	25.4cm	11.4cm ²	19.9mm	25.9mm	1.12	0.72
19W	27.2cm	12.7cm ²	21.2mm	27.2mm	1.12	0.72
20W	29.0cm	14.0cm ²	22.5mm	28.5mm	1.12	0.72
21W	30.8cm	15.3cm ²	23.8mm	29.8mm	1.12	0.72
22W	32.6cm	16.6cm ²	25.1mm	31.1mm	1.12	0.72
23W	34.4cm	17.9cm ²	26.4mm	32.4mm	1.12	0.72
24W	36.2cm	19.2cm ²	27.7mm	33.7mm	1.12	0.72
25W	38.0cm	20.5cm ²	29.0mm	35.0mm	1.12	0.72
26W	39.8cm	21.8cm ²	30.3mm	36.3mm	1.12	0.72
27W	41.6cm	23.1cm ²	31.6mm	37.6mm	1.12	0.72
28W	43.4cm	24.4cm ²	32.9mm	38.9mm	1.12	0.72
29W	45.2cm	25.7cm ²	34.2mm	40.2mm	1.12	0.72
30W	47.0cm	27.0cm ²	35.5mm	41.5mm	1.12	0.72

Comments:

Print/Interpret Print Save Break Save Cancel

HC: mm : 14 weeks 1 days

4 days