

DR. RAVI SABOO

M.B.B.S, M.D, D.N.B (Radiology)
F.M.S. (Ultrasonography, Chennai)

MMC Reg. No. 66554

अंविके
डायरनोर्स्टीकस्
चिल्निक
REPORT

- Consultant Radiologist & Sonologist
- Trained in Ultrasonography & Fellow Mediscan Systems, Chennai

NAME OF PATIENT: Mrs. DARSHANA ANKIT DHUMANE

Date: 12/11/2022

REFERRED BY Dr. M. S. WARADE MBBS DGO

ULTRASOUND EXAMINATION OF: GRAVID UTERUS

INDICATION LEVEL 2 SCANS (for Age Number FHS Plac. AFI & Growth)

LMP – 28 July 2022

EGW – 15.5 WKS

REAL TIME B MODE ULTRASONOGRAPHY OF GRAVID UTERUS
HAVING A SINGLE FOETUS DONE.

FOETAL BIOMETRIC Maturity PARAMETERS:-

Biparietal diameter is	-	32 mm.
Head circumference is	-	120 mm.
Abdomen circumference is	-	100 mm.
Femur length is	-	20 mm.
Tibial length is	-	18 mm.
Humeral length is	-	19 mm.

ANEUPLOIDY MARKERS

Intra cranial lucency measures 2.6 mm. (within normal range)

Nuchal skin fold thickness measures 2.8mm. (within normal range)

Nasal bone length measures – 2.3 mm

Ductus flow is not reversed. [See wave form]

Tricuspid regurgitation: No evidence of tricuspid regurgitation.

BIRTH CANAL: Cervix measures - 34 mm x 28 mm. Cervical canal measures 9 mm.

FOETAL ENVIRONMENT:

Placenta is at anterior aspect of body uterus

(P.T.O.)

पत्ता : 40/4, अविके परिसर, टिळकवाडी, वीर वामनराव चौक, यवतमाल - 445 001 फ़ॉन्स : (0722) 22222222
ग्राम्य लुटिंग : मल्टीस्लाइंस स्पाईरल व्होल बॉडी 3 डी सी.टी. स्कॅन • 1.5 Tesla व्होल बॉडी MRI
बॉडी डिजीटल कलर डॉपलर • एक्स-रे • डिजीटल कॉम्प्युटराईज्ड एक्स-रे • डिजीटल मैग्नोग्राफ़
ओरल पैनोरोमोग्राफ़ी • सोनोग्राफ़ी • 3 डी कलर डॉपलर

- Liquor is normal at this stage
- Length of four quadrant liquor pockets i.e. AFI 11 CMS.

BIOPHYSICAL PROFILE: Foetal heart, body & limb movements present.

OPINION:

- A single live intrauterine fetus of approx 15. 5wks of gestation.
- Placenta is at anterior aspect of body uterus
- Liquor is normal at this stage
- No obvious grossly major sonographically detectable foetal anomalies today at the time of scan.

NOTE: Nuchal skin thickness was measured as per FMF
(Fetal Medicine Foundation U.K.) Guidelines

- REPEAT SONOGRAPHY AT 20, 25, 30, 36 WKS FOR ANAMOLIES AND RE-SCRUTINY OF HEAD, FACE, SPINE, HEART, GROWTH, WEIGHT, LIE LIQUOR & BOWEL LOOPS.
- Approx date of completion of 9 month & 9 days is 04 May 2023 +/-7 days.
- Level 2 scan performed. Satisfactory interval growth.

DECLARATION:

I the undersigned Dr. Ravi Saboo declare that while conducting ultra sonography on Mrs. DARSHANA ANKIT DHUMANE, I have neither detected nor disclosed the sex of her foetus to any body in any manner.



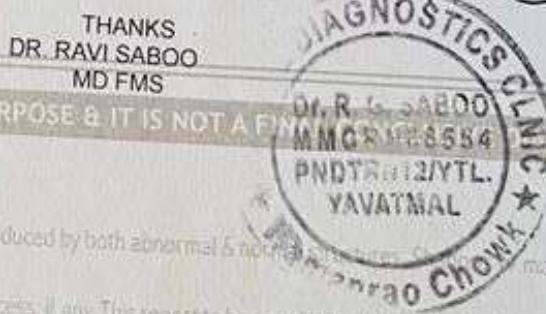

THIS PAPER CAN NOT BE USED FOR MEDICO-LEGAL PURPOSE & IT IS NOT A FINANCIAL DOCUMENT.

- Patient's identity is as per version of patient or his accompanying relative.
- This investigation has been done as per advice of referring doctor.
- Images cast by CT ultrasound, MRI & X-ray depend on various shadows produced by both abnormal & normal structures. Many diseases can look alike.
- This report is meant to assist referring doctor to have an idea of disease process, if any. This report to be correlated clinically with other laboratory investigations.
- The report indicates only one of the various possibilities which is to be confirmed with further investigations as required.
- The referring doctor is to make a final conclusive diagnosis of disease.