



అవేణి హాస్పిటల్ TRIVENI HOSPITAL

గ్రీన్లాండ్ హాస్పిటల్ గేటు ఎదురుగా, డాక్టర్స్ కాలనీ, నల్లగొండ.

Dr. G. TRIVENI

M.B.B.S., M.S.(Obgy.)

Obstetrician & Gynaecologist

Infertility Specialist

Regd. No. 52814

ప్రతిరోజు ఉప. గం. 10-00 నుండి రాత్రి గం. 7-00 వరకు
ఆదివారం ఉప. గం. 10-00 నుండి మూ. గం. 2-00 వరకు

Cell: 7569550452, 6302900950

డా॥ జి. త్రివేణి

M.B.B.S., M.S (Obgy.)

ప్రసూతి మరియు స్త్రీల వ్యాధి నిపుణులు

Regd. No. 52814

Pt.'s Name Mrs. Shekshany Wilagane Vill. Arjaleban Age 32 Sex F

G P L A D

E 3 M A

Date: 22/11/20

Valid Upto: 25/12/20

Wt : 49 kgs

Temp : N

PR : 78 mt

BP : 100/60 mmHg

Heart : 82

Lungs : Clear

DOB: 05/01/2000

O. free

C/O Nausea

O/E GC: Full

Open

per uterine

per uterine

LMP : 26/08/2020

EDD :

S.EDD :

ML :

Consanguinity Yes/No.

Menstrual Periods :

Reg/Irregular

Adm
DM
vital markers

2/12/2020

To Zennel
+ 15A

R

1- T. Pan-A

1- 15A

2 T. Vanisla

1- 15A

3 T. Pect SK

1- 15A

4 T. Bifoli

1- 15A

Obstetrics Report



AMMA

THORRUR - Ph. 9540695151 9951814999

Patient / Exam Information

Date of Exam 19.11.2022

Patient ID 2022004672
Name SONI
DOB, Age 22
Sex Female
Gravida 1
Para 1
AB
Ectopic
Fetus 1

LMP 26.08.2022 DOC
GA(AUA) 12w2d
EDD(AUA) 01.06.2023
EDD(LMP) 02.06.2023 GA(LMP) 12w1d

Perf. Phys. DR RAMYA RANI Ref. Phys. DR MITALI MUKHERJEE
Comment Indication Sonographer

2D Measurements	AUA	Value	m1	m2	m3	Meth	GP	GA
CRL (Hadlock)	✓	5.80 cm	6.21	5.80		last	50.2%	12w2d
NT		1.40 mm	1.00'	1.40'		max		

Doppler Measurements	Value	m1	m2	m3	m4	m5	m6	Meth
Left Uterine								
PS	58.35 cm/s	58.35						max
ED	0.00 cm/s	0.00						max
TAmx	15.96 cm/s	15.96						max
MD	-4.05 cm/s	-4.05						max
RI	1.00	1.00						avg.
PI	3.66	3.66						avg.
HR	67 bpm	67						max
Right Uterine								
PS	58.82 cm/s	58.82						max
ED	16.79 cm/s	16.79						max
TAmx	27.27 cm/s	27.27						max
MD	15.74 cm/s	15.74						max
RI	0.71	0.71						avg.
PI	1.54	1.54						avg.
S/D	3.50	3.50						avg.
HR	72 bpm	72						max
Fetal Heart Rate								
Ventricular FHR	166 bpm	166						last

1/2
19.11.2022 8:24:37 PM



AMMA

Name: SONI

Patient ID

2022004672

THORRUR - Ph. : 9640695757, 9951814999

raph

GA Reference: GA(LMP)



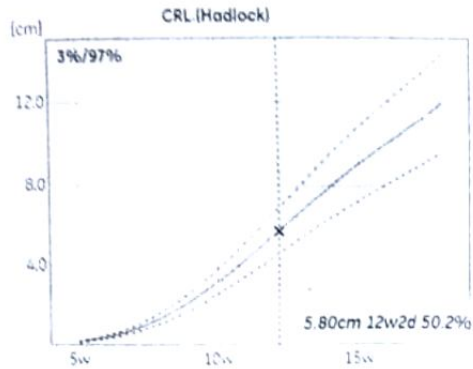

Comment

SINGLE LIVE INTRA UTERINE FETUS

CARDIAC ACTIVITY : VISUALISED

GESTATIONAL AGE : 12 WEEKS 2 DAYS

EDD : 01-06-2023

CRL : 58 MM

FHR : 166 BPM

NT : 1.4 MM

PLACENTA : ANTERIOR

AF : ADEQUATE

MEAN UTERINE PI : 2.6

CERVIX : 39 MM

FETAL ANATOMY : APPEARS NORMAL

CHROMOSOMAL MARKERS

NASAL BONE : PRESENT

TRICUSPID DOPPLER: NORMAL

DV WAVE FORM : NORMAL

IMPRESSION : SINGLE LIVE INTRA UTERINE FETUS WITH 12 WEEKS 2 DAYS WITH GOOD CARDIAC ACTIVITY. SCREEN POSITIVE FOR PRE ECLAMPSIA.

Date: 19.11.2022

Perf. Physician:

DR RAMYA RANI

Sonographer:

2 / 2
19.11.2022 8:24:37 PM