

Anchal Kumari

Ag-201F

Dr- Amita Bharti

Test $\rightarrow$ Double marker

Barcode $\rightarrow$ 23776806

D.O.B :- 06/10/2002

L.M.P :- 19/09/2022

Mbit $\rightarrow$ 6204564403

Wt $\rightarrow$ 54 kg



PNDT/PAT-435/2013

Mob: 9835491585, 9835217474

SHREE DIAGNOSTICS

Choudhary Sweets Lane, Near UCO Bank, Samanpura, Raja Bazar, Patna-800014

REPORT OF M-MODE / 2 - DIMENSIONAL / DOPPLER / COLOUR FLOW MAPPING /
CONTRAST ECHOCARDIOGRAPHY,

Name : MRS. ANCHAL KUMARI

Age Years

LMP-:

Date : 21.12.2022

Refd By : DR. AMITA BHARTI MBBS, MS

USG FOR FETAL WELL BEING(NT SCAN)

UTERUS -

Gravid uterus with a single live intrauterine fetus of
CRL— 76.2mm corresponding with 13wks 5days of gest.age in variable lie .
FHR—163beats/min
E.D.D— 23.06.2023
Y.SAC—seen.
Nuchal translucency—1.0mm.Nasal Bone-2.6mm.
Cervix— 4.1cm.
InLOS-closed.
Placenta--- Anterior, grade '0'.



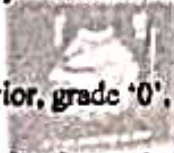

IMPRESSION: (1)Single live intrauterine fetus of 13wks 5days of gest.age.
(2)Nuchal translucency—1.0mm Nasal Bone—2.6mm.
(3)Normal continuous flow pattern seen in ductus venosus.
(4)Fronto-maxillary facial angle—83 degrees.
(5)Low resistance flow seen in both uterine arteries.Right ut. art. — PI- 0.70
Left ut. art. — PI-0.88
(6)Intracranial translucency—1.58mm.
(7)No evidence of tricuspid regurgitation noted.

I, Mrs. ANCHAL KUMARI declare that while undergoing ultrasound, I do not want to know the sex of my fetus.

I DR. JAISHREE declare that while conducting ultrasound on Mrs. ANCHAL KUMARI I have neither Detected nor disclose the sex of her fetus to anybody in any manner.

Radiologist

Dr. Jaishree

MBBS DMRD
Reg. no. 50489 31018

Note: This study does not guarantee detection of all congenital anomalies. Detection of fetal anomalies depends on the gest.age, fetal position, adequacy of liquor & other variables at the time of scanning. An anomaly can also be missed due to changing fetal position, p. in relation to fetal limbs & heart. Hence all congenital anomalies may not be detected on a single scan. This study does not include fetal echo. Hence cardiac anomaly cannot be entirely excluded.

Dr. Jaishree
M.B.B.S., D.M.R.D.
CONSULTANT RADIOLOGIST
& SONOLOGIST

Facilities : • ECG • Digital X-Ray (300 MA Siemens) • All Contrast Studies (IVP, RGU-MCU, HSC etc.)
• USG (Ultrasound) • Colour Doppler • Echo Doppler • Trans Vaginal USG (TVS) • Vascular Doppler • TMT • PFT • Holter
Time : 9.30 AM to 7.30 PM (Monday to Saturday); 9.30 AM to 1.30 PM (Sunday)