

REQUEST FORM FOR SCREENING OF

**MEDCIS**

Healthy testing for Wealthy living

<input type="checkbox"/> TRIPLE MARKER SCREENING (14 – 22.6 weeks)	<input type="checkbox"/> DUAL MARKER SCREENING (8 – 13.6 weeks)
<input checked="" type="checkbox"/> QUAD MARKER SCREENING (14 – 22.6 weeks)	

Patient Name: MRS SUREKHA KHANDEKAR Age: 33y/F**All the fields are Mandatory:**

Date Of Birth (DOB)***	04-08-1989
Diabetic/ Non Diabetic***	Non Diabetic
Weight in Kgs: (as on sampling date)***	44 kg
Number of Foetuses***	1
Normal/IVF***	Normal

Date of sample collection: 02-02-2023

Time of sample collection:

Fill any one:

Last Menopause Period (LMP)	23-09-2022
Expected Date of Delivery (EDD)	30-06-2023
Gestational age as on date of sampling(USG/LMP)	19 weeks.

USG Findings: (Attach the Xerox copy of the USG scan)

Additional Information: (If Applicable)

In case of an assisted reproduction, kindly circle the following as applicable:

IVF Donor insemination Donor egg ICSI GIFT any other

Also please provide:

Date of extraction:

Date of transfer:

Date of birth of donor if donor egg is used:

Note: ** For 2nd trimester screening BPD & CRL values are crucial.

*** All the above details must be complete for the acceptance of the sample for testing

Name/Signature (requisitioner)

Date:

MEDCIS (for Office use)

Regn. No:

Date:

Time:

Signature

23446826

SONOGRAPHY COLOUR DOPPLER,
4-D & 2-D ECHO CLINIC

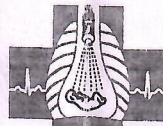

माडुरवार एक्स-रे, सोनोग्राफी
कलर डॉपलर आणि
४-डी व २-डी इको क्लिनिक

DR. ANIL U. MADURWAR

M.B.B.S. (NAG.), D.M.R.D., M.D. (PUNE)
C.F.R. (SONOGRAPHY) LONDON
Consultant Radiologist, Sonologist, C.T. Scan
and M.R.I. Consultant

DR. MRS. SAVITA A. MADURWAR

M.B.B.S., D.C.H.
D.M.R.E. (Mumbai)
Consultant Radiologist, Sonologist, C.T. Scan
and M.R.I. Consultant

डॉ. अनिल उ. माडुरवार

एम.बी.बी.एस. (नागपूर), डी.एम.आर.डी., एम.डी. (पुणे)
सी.एफ.आर. (सोनोग्राफी) लंडन एक्स-रे, सोनोग्राफी,
सि.टी. स्कॅन आणि एम.आर.आय. विशेषज्ञ

डॉ. सौ. सविता अ. माडुरवार

एम.बी.बी.एस., डि.सी.एच., डि.एम.आर.ई. (मुंबई)
एक्स-रे, सोनोग्राफी, सि.टी. स्कॅन
आणि एम.आर.आय. विशेषज्ञ

Kasturba Road, Near Banglore Bakery, Chandrapur. Phone : (C) 253054, 250233 (R) 250244

कस्तूरबा रोड, बॅंगलोर बेकरी जवळ, चंद्रपूर. फोन : (दवाखाना) २५३०५४, २५०२३३ (निवास) २५०२४४

Patient name: - Mrs. Surekha Khandekar.

Ref by :- Dr. Priti Verma (Burriwar).

(ETAPALLI).

Date:- 1 February 2023

Age :- 33 Yrs.

OBSTETRIC SONOGRAPHY

- Single, viable, foetus seen in uterine cavity.
- Gestation age of foetus 19 weeks which is corresponding with menstrual age.
(LMP 23/09/2022 calculated gestation age 18 weeks 5 days).
- Foetal heart activity seen. Heart rate is 145 beats/minutes. --- Foetal movements present.
- Placenta homogenous in texture. Location of placenta is Posterior & not low lying.
- Amniotic fluid adequate.
- Foetal spine normal. ---Stomach, kidneys, bladder seen. Umbilical cord shows 3 vessels.
- All congenital anomalies are not detected by Sonography.
- [Not all anomalies are seen on USG, some of them may be due to patient factors].

MEASUREMENTS:-

BPD [Biparital Diameter] ----- 4.3 cm = 19 weeks 1 day. HL ---- 2.8 cm = 19 weeks 2 days.
HC [Head circumference] ----- 14.0 cm = 18 weeks 6 days. TL ---- 2.6 cm = 19 weeks 3 days.
FL [Femoral length] ----- 2.9 cm = 19 weeks.
AC [Abdominal circumference] ---13.9 cm = 19 weeks 1 day.

- Expected Date of Delivery (LMP) --- 30/06/2023. Approximate foetal weight --- 271 Grams.

OPINION:-

- SINGLE, VIABLE, FOETUS SEEN IN UTERINE CAVITY.
- ULTRASOUND GESTATION AGE OF FOETUS 19 WEEKS.
WHICH IS CORRESPONDING WITH MENSTRUAL AGE.
- NO STRUCTURAL CONGENITAL FOETAL ANOMOLIES SEEN
- NO PLACENTA PREVIA.
- FOETAL GROWTH WITHIN NORMAL.

Cervix - Measures 4.7 cm (Length) in dimension.

(enclosed film 1

Thanking you,

Wednesday, February 01, 2023.

Date of birth - 4/08/89

Height - 148

Weight - 44 kg.

DR. MADURWAR'S C. T. SCAN MULTISLICE (SPIRAL) & 1.5 T MRI CENTRE

३, विवेक नगर, मच्छिनाला, श्रीराम मंदिराजवळ, मुल रोड, चंद्रपूर. ☎ : (०७१७२) २५०२४४, २६०८८७