



DR. DEVAYANI KAMDI YERNE

MBBS DNB

Consultant Obstetrician &
Gynecologist & infertility Specialist

Mob: 9652323602

Mrs. Anjali Aatey

30y

27/08/22

ML-64

P4 E 1mer use

LCB-5yr

Go - pruritus vulvae
- white discharge

H/O Hypothyroidism on treatment

Gr for
vitals stable

P/A - Soft

P/V - mixed vaginal discharge

2
1. Doxy 100mg x (14) 7 days
morning evening after food
1. Pantae 150 x (14) 7 days
morning evening before food
1. Cansoft 1 vaginal suppo (6)

OM HOSPITAL

3rd Floor, Pushpkunj, Ramdaspeth, Nagpur.

YASHODA CLINIC

1st Floor, PR Plaza, Bhaji Mandi Square, Khamla, Nagpur.

SHREE HOSPITAL & CRITICAL CARE

Near Sakardara Flyover, Sakardara, Nagpur.

once in the night
vaginally
(2400mg/14).



Dr. Devayani Kamdi Yerne

DR. DEVAYANI KAMDI YERNE

MBBS DNB
Consultant Obstetrician &
Gynecologist & infertility Specialist
Mob: 9652323602

PATIENT NAME: Mrs Anjali Atey

AGE/SEX: 31/F

DATE: 23/01/2023

USG OBSTERICS

Uterus is gravid and shows single gestational sac.

Cardiac activity: present

Heart Rate : 180 bpm

CRL : 1.90 cms measures approx. 8 wks 2 days.

EDD : 02.09.2023

Bilateral adnexa are clear.

OPINION:

A single live intrauterine gestation of average age 8 weeks 2 days

Adv: NT scan at 11 to 14 weeks

SHODHA HOSPITAL

3 Floor, Pushpkunj, Ramdaspeth, Nagpur.

SHODHA CLINIC

1st Floor, PR Plaza, Bhaji Mandi Square, Khamla, Nagpur.

SHODHA HOSPITAL & CRITICAL CARE

Near Sakkardara Flyover, Sakkardara, Nagpur.

Exam

2 Accession #

Y Exam Date

23012023

Description

r Sonographer



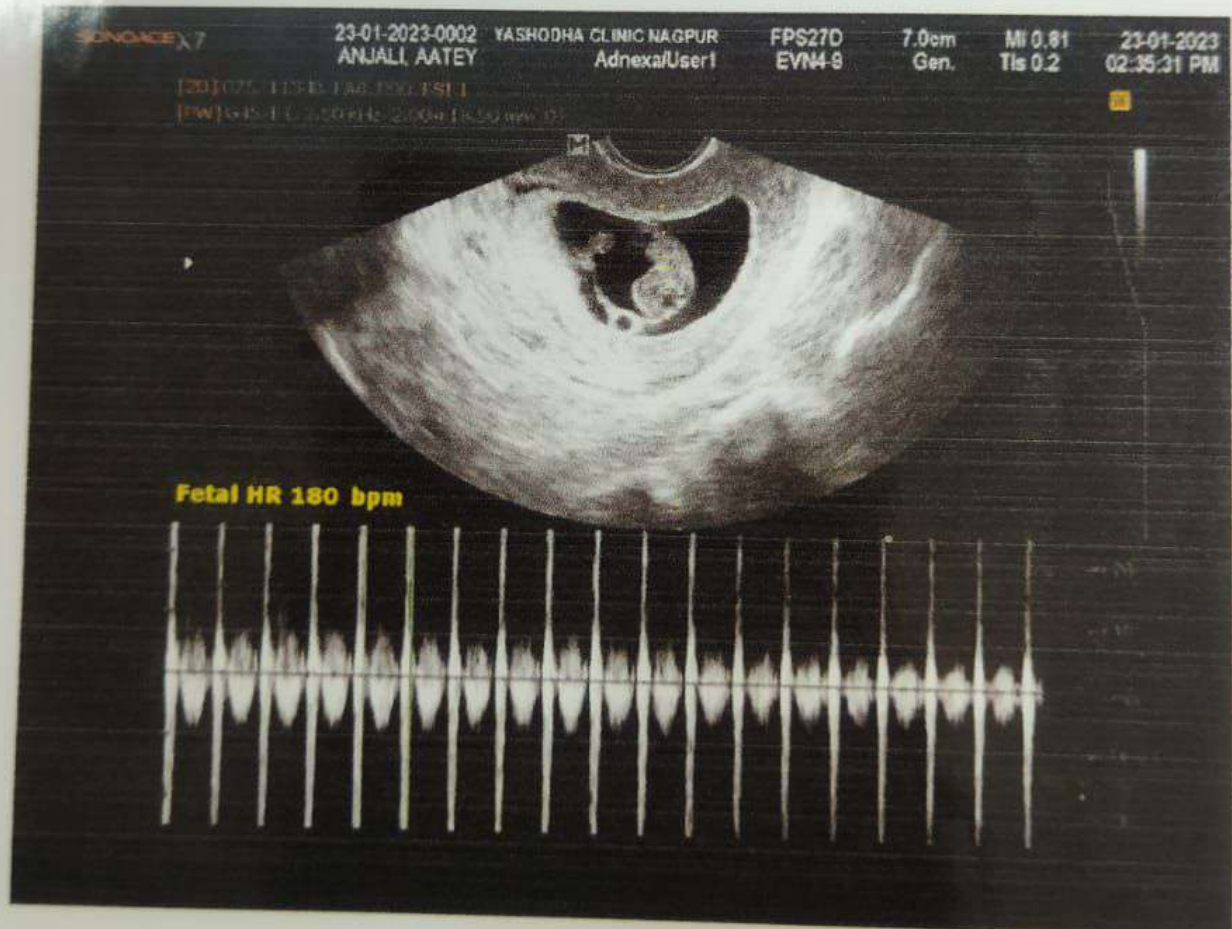

Ultrasound Image Report

Patient

23-01-2023-0002

Exam

ID

ANJALI, AATEY

Access

Name

Exam

Birth Date

Descr

Gender

Other

Sonog

