

DR. ARCHANA KOTHARI KOTHARI HOSPITAL

M.B.B.S., D.G.O.
OBSTETRICIAN & GYNAECOLOGIST
Regd No. 63069

15, Hindustan Colony, Opp. Sai Mandir
Wardha Road, Nagpur - 440 015
☎ : (H) 225 0017, (R) 650 4740

Name of Patient :- *Khushboo Yadav*
Ref. By -

Age - *25 Yr*
Date :- *20/3/23*

SONOGRAPHY - REPORT - OBSTETRIC

LMP - *17/12/23* Menstrual Age - *13 w 1 d* Menstrual EDD - *24/1/23*
No. of Gestation :-
Presentation :- *Super*
Fetal Spine :- *Variable*
Fetal cardiac Activity :- *dorsal*
Any Gross Cong. Anomaly :- *regular 168 BPM*
Placenta :- Position :- *none to the extent seen*
Any Lesion :- *fundus at Cervix*
Amniotic fluid :- *adequate*
Cervix & Int. os. :- *closed*
Cord around Neck :-

FETAL BIOMETRY :-
BPD - *2.1 = 13 w 4 d*
HC -
AC - *6.0 = 12 w 2 d*
FL - *0.71 = 12 w 4 d*
CRL - *FL = 0.71 = 12 w 6 d*
Other -

Avg. Sonic A.G. -
Expected Sonic EDD - *12 w 4 d*
Sonic Present Fetal Wt. - *28/9/23 54.1 gm*

General Fetal Profile :-
Other Finding :-

NFT = 2.5 mm
NB 0885 hr
12 wk + 4 d
12 w 4 d

IMPRESSION : Single Live intra - uterine Pregnancy of AVG. Sonic G.A. -

Please Note : All congenital anomalies may not be possible to pick up on Ultrasonography.
I have neither detected nor disclosed the sex of her foetus to any body in any manner.

[Signature]
Dr. Navin Agarwal
M.B.B.S. D.M. Signatu
Reg. No. - 2011 / 07 / 22

OB NEW CA541

FETUS A
BPD 2.17 cm
GA 13w4d
HC 6.07 cm
GA 12w2d
FL 0.71 cm
GA 12w1d
AC 5.83 cm
GA 12w5d



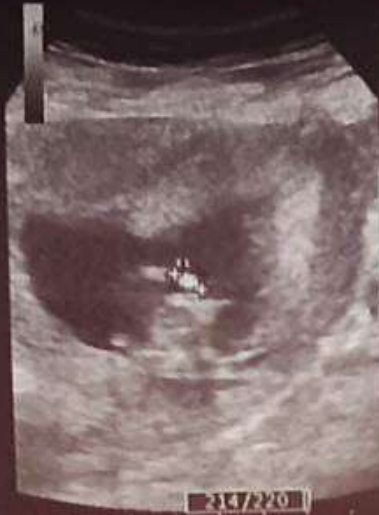

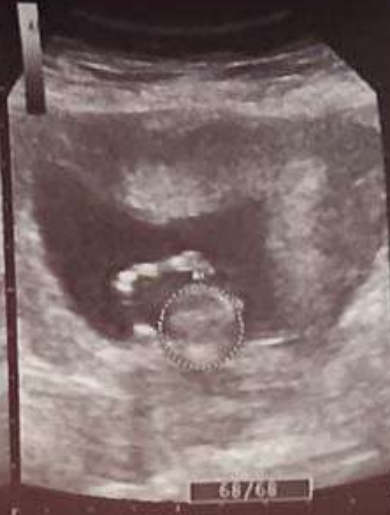

saote MyLab

KOTHARI HOSPITAL

20 MAR 2023 06:33:17pm



B	F	G	G	16%
TEI	D	13	CM	XV
	PRC	15-2-L	PRS	3
	PST	2	MV	1

OB NEW CA541

FETUS A
BPD 2.17 cm
GA 13w4d
HC 6.07 cm
GA 12w2d
FL 0.71 cm
GA 12w1d
AC 5.83 cm
GA 12w5d



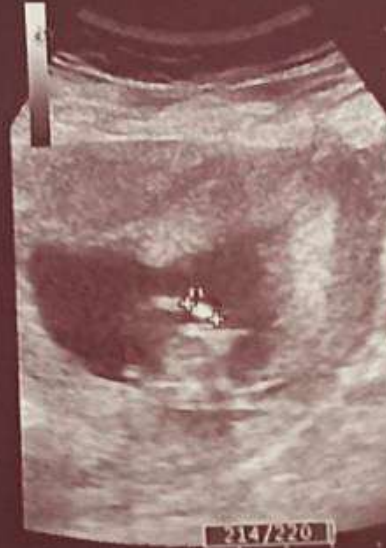

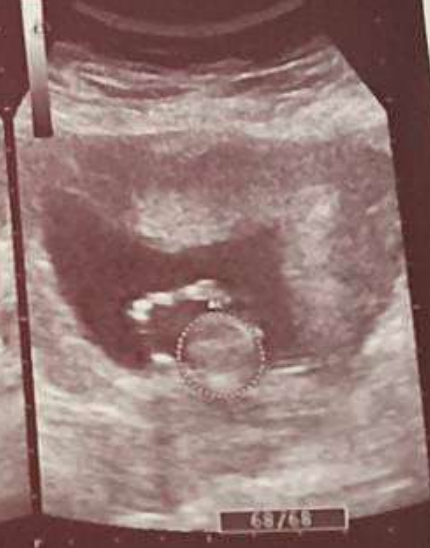

saote MyLab

KOTHARI HOSPITAL

20 MAR 2023 06:31:29pm



B	F	G	G	16%
TEI	D	10	CM	XV
	PRC	15-2-L	PRS	3
	PST	2	MV	1

OB NEW CA541

FETUS A
BPD 2.17 cm
GA 13w4d
HC 6.07 cm
GA 12w2d

