



DEPARTMENT OF RADIO DIAGNOSIS
ALL INDIA INSTITUTE OF MEDICAL SCIENCES BHOPAL
Saket Nagar, Bhopal M P India- 462020



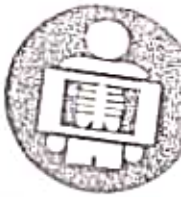

ULTRASONOGRAPHY REPORT
Early Obstetrics

Patient's Name: Sheela devi

OPD Registration No: 23921230175146

Age: 27y/f

Referred By:

Date: 21/3/23

LMP: 19/12/22

- GA by LMP: 13 wk 1 d EDD by LMP: 25/9/23
- EDD by USG: 27/09/23
- CRL: 6.41 cm ($\approx$ 12 w 6 d)
- MSD: -
- Fetal Pole: seen Cardiac activity: 148 bpm
- Yolk Sac: Not seen
- Adnexa: No. c/o adnexal mass / cystic lesion noted.
- Cx: closed

Others:

NT - 1.3 mm

NB - seen

IMPRESSION:

Single live Intrauterine gestation with EGA by USG
12 wks 6 days.

DECLARATION

I, Dr. Urash, declare that while performing sonography/ Image scanning of Sheela, I have neither detected nor disclosed sex of the fetus to her or anybody in any manner.

SONOLOGIST

SENIOR RESIDENT
Department of Radiodiagnosis
All India Institute of Medical Sciences
(M.P.)



भारतीय विशिष्ट पहचान प्राधिकरण

Unique Identification Authority of India

पता:

द्वारा: विनोद कुमार, 1825, ए टाइप, ई - सेक्टर, बेरखेडा,
हुजुर, भोपाल,
मध्य प्रदेश - 462022

Address:

C/O: Vinod Kumar, 1825, A Type, E - Sector,
Berkheda, Huzur, Bhopal,
Madhya Pradesh - 462022



2509 3157 0586

VID : 9165 7834 0037 7838



1947



help@uidai.gov.in



www.uidai.gov.in



भारत सरकार

Government of India



शीला

Sheela

जन्म तिथि/DOB: 01/01/1994

महिला/ FEMALE

Mobile No: 6261519106

2509 3157 0586

VID : 9165 7834 0037 7838

मेरा **आधार**, मेरी पहचान