

JH - 5. Pit 4 inch

W - 61 kg.

B - 10/22/2000/-

20/3 PAID

Double mask
after 2 weeks.

Re Tab Vitagrel
1 od x 20 days

X Tab fixprog 300 SR
1 od x 20 days

- Tab Aspirin 1 od
x 20 days

Alab

Dr. (Mrs.) Neelam Gulati

MRBS, MRSH (LONDON)
DIPLOMATE, IAM DONALD
SCHOOL OF ULTRASOUND (CHOKTA)
Consultant No. 7186
Consultation Timings
Morning 10.30 a.m. - 12.30 p.m.
Evening 5.30 - 8.00 p.m.
Sundays & Holiday Evening Closed



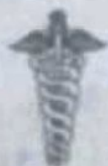

RAAHAT CLINIC

Shop No. 122, (Behind Poonam Sweet House)
Vijay Market, Berkhara (BHEL) Bhopal-462 021
Ph. 0755-2621415 (Clinic), 4057295 (Res.)

Mrs Chanchal Tiwari
23/F.

Date 17/12/23

LMP - 11/1/23.

UPT - Positive
(self).

4/6 bl piles

Adv TSH
CBC

Abnormal oment
femur.

6/3/23 PAID

efo giddiness &
weakness

BP - 120/80 mmHg

Adv USG Abt for FWD

SIDENCE

Sector 2, Shanti Niketan,
(at Chetak Bridge), Bhopal

Alab

Rp
✓ Tab. Folcure 5 10d
① x 30 days
- Caldob 1bd x 10 days
① - 1
✓ Tab. Argipure Gold
① 10d x 10 days.
✓ Tab. fixpreg 300 SR
① 10d x 10 days.
Alab

Rp
- Cap. kungs D
① empty stomach x 10 days.
- Syf. Minicoid 2 mg tabs
" - " - " x 10 days
- Tab Calpol 650 1 at
night
- Lindule sup 20ml
at night
Alab

M.B.B.S, D.M.R.D, (RADIO DIAGNOSIS)
CONSULTANT RADIOLOGIST

EX-RADIOLOGIST, RED CROSS HOSPITAL, BHOPAL
EX-RADIOLOGIST, JAI PRAKASH (1250) HOSPITAL, BHOPAL



FIELD OF EXPERTISE - COLOR DOPPLER, 4-D SONOGRAPHY, HIGH FREQUENCY SONOGRAPHY

PATIENT NAME: CHANCHAL

DOCTOR I. C. : DR NEELAM GULATI [MS]

RADIOLOGIST OPINION EARLY ANAMOLY SCAN

DATE 5/4/23

GENERAL SURVEY

Foetus - Single

Placenta - POSTERIOR

Liquor- Adequate in amount

Respiratory movements - Present.

Lie - Unstable lie

Maturity - Grade I

Cardiac activity - Present

Foetal movements- present

FHR is 166 bt/mt.

Foetal tone normal

ANEUPLOIDY MARKERS

NUCHAL THICKNESS 1.1 MM (DOCUMENTED)

NASAL BONE SEEN 3.8 MM

ALL FOUR LIMBS SEEN

SPINE SEEN NORMALLY

DOPPLER :

DUCTUS VENOSUS SHOWS NORMAL TRIPHASIC POSITIVE WAVE FORM WITH PEAKED S WAVE, 2ND PEAK D WAVE AND THE LOWEST POSITIVE A WAVE

BILATERAL UTERINES SHOW NORMAL RI, AND PI VALUES

RIGHT UTERINE ARTERY RI .39 PI .52 SD 1.6

LEFT UTERINE ARTERY RI .58 PI 1.02 SD 2.3

BIOMETRY

BPD 17 mm MGA 12 wks 4 Dys. HC - 066 mm, MGA 12 Wks 4 Dys.

FL 08 mm MGA 12 Wks 4 Dys. AC - 053 mm MGA 12 Wks 2 Dys

Fetal mean age is 12 Wks 3 dys. Foetal Weight 58 Gm

EDD AS PER LMP (CGA) 18/10/23

EDD AS PER USG (AUA) 15/10/23

FINAL OPINION:

- ❖ SINGLE VIABLE INTRAUTERINE FOETUS IN UNSTABLE LIE OF MGA 12 W 3 D.
- ❖ CERVICAL LENGTH IS NORMAL (3.8 CM) AND INTERNAL OS IS CLOSED
- ❖ CRL 5.7 CM 12 Wks 1 DYS

THIS IS NOT AN ANAMOLY SCAN. THIS SONOGRAPHY DOES NOT RULE OUT ALL FOETAL AND CORD ANAMOLIES COMPLETE ANAMOLY SCAN IS ADVISED AT 18-22 WEEKS

Declaration: Dr. Aparna Tiwari (DMRD) declared that while conducting USG of MRS. CHANCHAL I have neither detected nor disclosed the sex of her fetus to anybody in any manner.

DR. APARNA TIWARI (DMRD)
Consultant Radiologist

Habiganj Bhopal 9827503135, 9039343454