New Adarsh Hospital



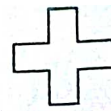

Dr. Juhi Loya

MBBS, DGO (Gold Medalist), DNB (Delhi)
Consultant Obstetrician & Gynecologist

☎ 9650075320

Reg. No.: M.P. 21558

- Life Member Of BOGS
- Life Member Of FOGSI
- Certified Course In Gestational Diabetes Melitus (PHFI)
- Life Member Of Indian Medical Association
- EX-Worker at J.K. Hospital, Kolar (M.P.)
- Ex-Worker at SZH, GMC, Bhopal (M.P.)

Dr.

Requestion for poc test

pt name - Santoshi Devi w/o MR Mustakhar yadav

age/sex - 37y/F

Address - Charliyari post Badiyapur, Gwalahpur

diagnosis - Intrauterine foetal demise

(USG xerox - enclosed)

Still birth male 1.5kg dehared on 3/4/23 at 11:30 AM

Adv poc test

to rule out chromosomal abnormalities

Dr. Juhi Loya
DR. Juhi Loya
MBBS, D.G.O., DNB
Consultant Obstetrician and Gynaecologist
Reg. MP-21558
07/04/23

New Adarsh Hospital, Indra Vihar Colony,
Near Bright Beginning School, Faiz Masjid Road, Airport Road, Bhopal
 10am to 01pm (Sunday OPD Closed)

(Clinic) H. No. 10, Gufa Mandir Road, Ramanand Nagar, Lalghati, Bhopal
 06pm to 08pm (Sunday OPD Closed)

FACILITIES AVAILABLE: ROUTINE /HIGH FREQUENCY USG, 3D/4D USG, COLOUR DOPPLER, USG GUIDED PROCEDURES & REPORTS.

PATIENT'S NAME: MRS. SANTOSHI
REF. BY: Dr. VANDANA DUBEY (VARDAAN)

Date: 06/04/2023

AGE: 37Y
SEX: FEMALE

OBSTETRICAL ULTRASONOGRAPHY

Evidence of single, intra uterine gestation is seen with **BREECH** presentation at time of study.
Fetal cardiac activity and body movements are absent in present scan.

BPD	72 MM	29 Weeks	1 Days	+ 1Weeks 5Days
HC	273 MM	29 Weeks	6 Days	+ 2Weeks 0Days
AC	251 MM	29 Weeks	1Days	+ 2Weeks 0Days
FL	56 MM	29 Weeks	5Days	+ 1Weeks 6Days

MGA by USG : 29 Week 3 Days **MGA by LMP: 32 weeks 3 days**

The placenta is on anterior wall.

Expected Foetal Weight- 1401.0 grams + 10% of Foetal Weight by Hadlock/Shepard. Formula.

Foetal Spine - fundal region; Foetal Stomach not seen and cardiac activity not appreciated.

Liquor- Adequate. Foetal Movements- absent.

Cervical length:- 4.7 cm internal os closed.

Fetal spalding sign noted with hyper flexed fetal spine appreciated .

IMPRESSION: REAL TIME OBSTETRIC USG STUDY.

Intrauterine fetal demise at mean gestational age of 29 weeks 3 day. (EFW:- 1401 Gms
± 10%)

The placenta is on anterior wall.

Internal os is closed 4.7 cm cervical length is well maintained.

Fetal spalding sign noted with hyper flexed fetal spine appreciated .

Liquor is adequate with absent fetal movements noted.

Declaration of Doctor /Conducting Ultrasonography.

I Dr. RITESH KUMAWAT declare that while conducting Ultrasonography of Mrs. SANTOSHI I have neither detected nor disclosed the sex of her fetus to anybody in any manner.