



NIMISHKA X-RAY, SONOGRAPHY & COLOUR DOPPLER CENTRE

Dr. (Mrs.) Kshama Shende (Bahile)

MBBS, DMRD

MMC Reg. No. 88947

PCPNDT Reg. No. 415/2012

G-3, Kamala Towers,
Beside Tuli Inox,
Indora Square,
NAGPUR - 440 017

Name	: Mrs. Bobby Lokhande	Date	: 06/04/2023
Ref. By	: Medical officer (Panchapawali NMC)	Age / Sex	: 32 / F
Patient ID	: 0604202301		

OBSTETRIC SONOGRAPHY (NT SCAN)

LMP : 06-01-2023 = 12 wks 6 days.

EDD : 13-10-2023

There is a single, live, intrauterine fetus with changing lie.

Fetal cardiac activity regular, FHR - 154 b/min

Liquor is adequate for GA.

Placenta is located on posterior wall in lower uterine segment, 7.0 mm from internal os, grade I maturity.
Cervix - 3.2 cm. Internal os is closed.

Fetal movements well appreciated.

Nuchal translucency measures - 1.48 mm, Nasal bone is normal. (Risk for trisomy 21 -- 1 in 2500)

Ductus venosus shows normal flow. No e/o tricuspid regurgitation.

Right uterine A PI -- 0.85; Left uterine A PI -- 0.69; Mean uterine A PI -- 0.77

FETAL PARAMETERS :

B.P.D. : 23.8 mm = 14 weeks.

Femur : 10.5 mm = 13 weeks 1 day.

Head Circumference : 87.7 mm = 13 weeks 6 days.

Abdominal Circumference : 73.8 mm = 13 weeks 6 days.

CRL : 82.3 mm = 14 weeks 1 day.

Avg. GA (US) = 13 weeks 6 days.

EDD : 13-10-2023

Estimated Foetal Weight : 78 +/- 12 gms.

EVALUATION OF FETAL ANOMALIES;

HEAD: Falx is central in position.

SPINE: spine is seen as two echogenic lines at this stage.

THORAX: Heart is central in position. Normal cardiac situs. No space occupying lesion in thorax. No e/o pleural or pericardial effusion.

ABDOMEN: Abdominal situs normal. Bladder and stomach bubble are normal. No e/o fetal ascitis. Abdominal wall intact. Insertion of cord on abdominal wall is normal.

EXTREMITIES: All fetal long bones visualised. No abnormality seen.

Three vesseled cord seen

IMPRESSION : SINGLE, LIVE, NORMAL, INTRAUTERINE GESTATION OF 13 WKS 6 DAYS.

ADV : Anomaly scan at 20-22 weeks

I HAVE NEITHER DETECTED NOR DISCLOSED THE SEX OF FETUS TO ANYBODY IN ANY MANNER

Dr. Kshama Shende, DMRD

NIMISHKA XRAY SONOGRAPHY CENTER ,INDORA Sq.,NAGPUR

ME : Mrs.Bobby Lokhande Pat ID :

AGE : 32

SEX : F

DATE : 06/04/2023

LINE BY : Dr.Kshama Shende,DMRD

REF. BY : Medical officer(Panchapawali NMC)



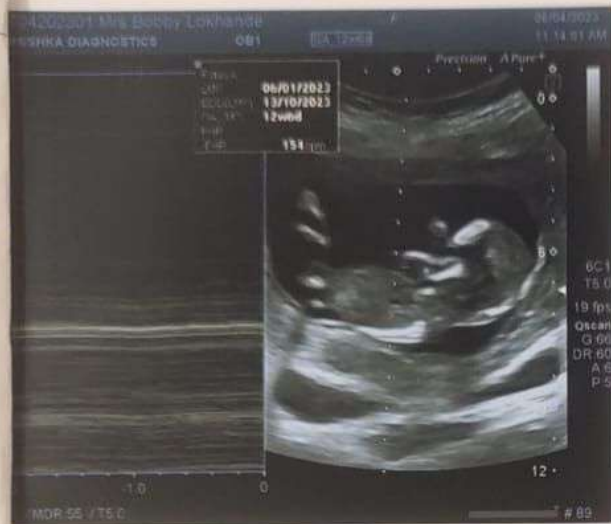

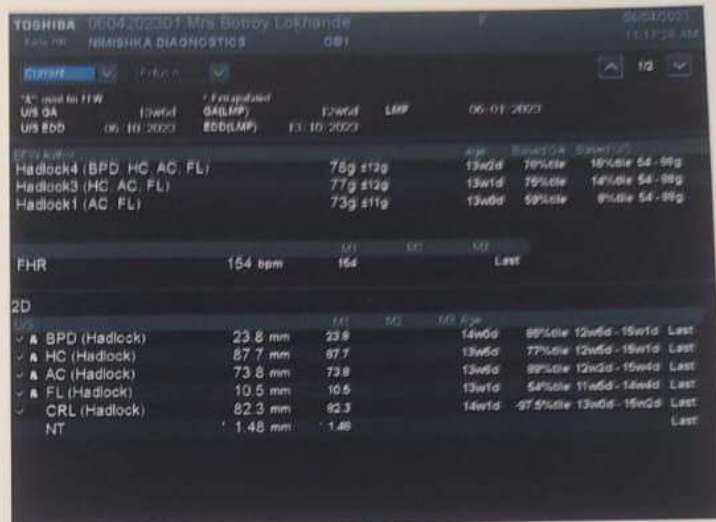

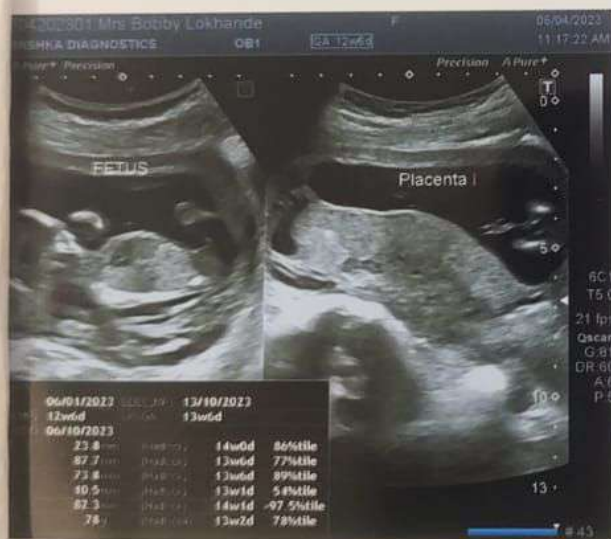

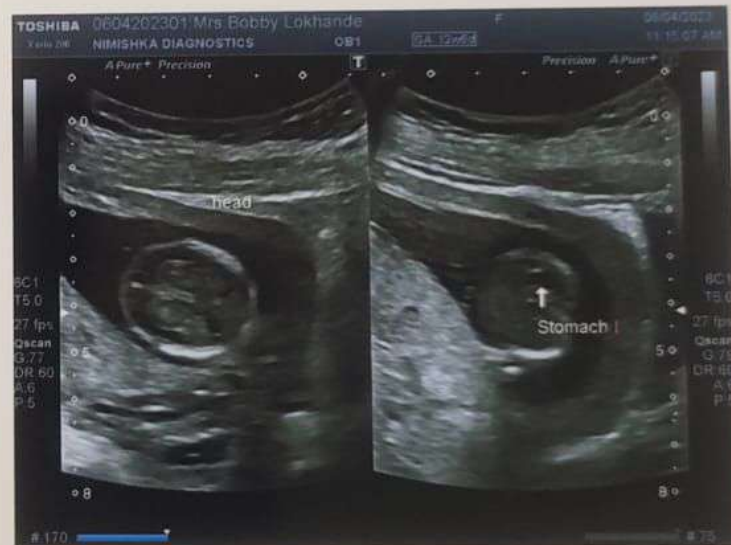

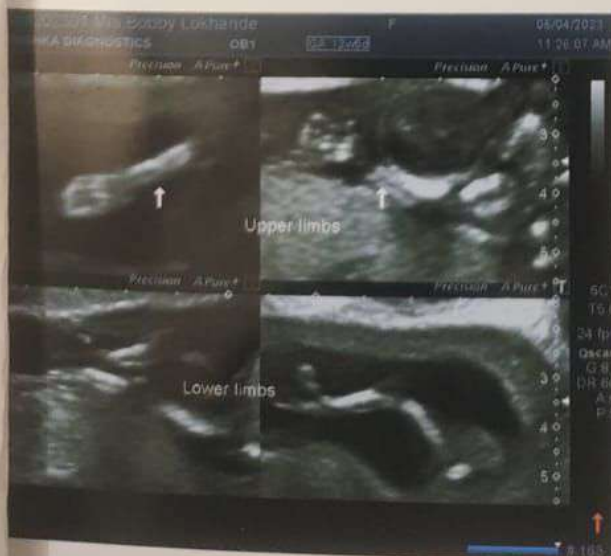

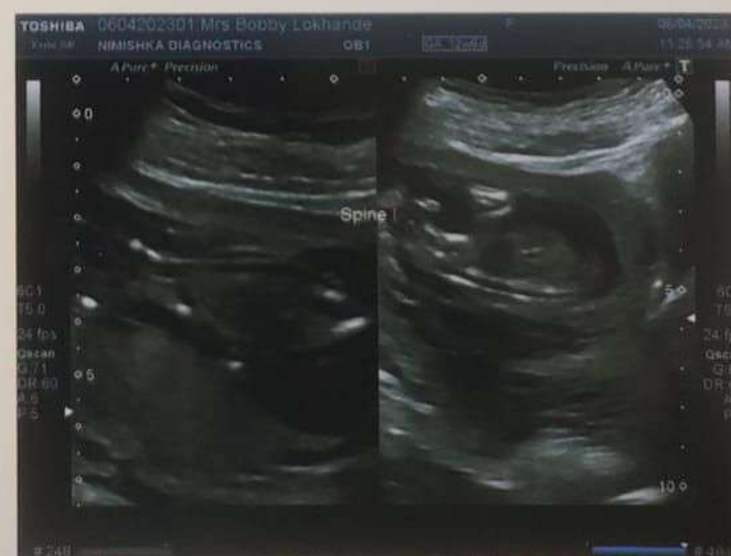

NIMISHKA XRAY SONOGRAPHY CENTER, INDORA Sq., NAGPUR

DATE : 06/04/2023

SEX : F

AGE : 32

REF. BY : Medical officer (Panchapawli NMC)

Pat ID : Mrs. Bobby Lokhande

BY : Dr. Kshama Shende (DMRD)

