

SONOLINE (M) 9881725969
BHAWATKAR DIAGNOSTIC CENTRE

Dr. Mrs. Manisha Bhawatkar
M.B.B.S., D.M.R.E (FMF 203671)
(Mumbai)
Reg. No. 1025/03/2003 Consultant in FETAL MEDICINE
& RADIOLOGIST Certified fellow SCHOLAR MD, INDIA.
101, Karamsheel Heights, Infront of Maharashtra Emporium, Dr Ambedkar Marg, Indora Square, Nagpur (Ph.2644889)

Dr. Ashish Bhawatkar
M.B.B.S. D.M.R.D. (FMF 203670)
(Govt. medical college, Nagpur)
Reg. No. 083558 Consultant in FETAL MEDICINE
RADIOLOGIST Certified fellow SCHOLAR MD, INDIA.
RADIOLOGIST Certified fellow SCHOLAR MD, INDIA. (Ph.2644889)

NAME : SHILPA SHENDE

REF. BY : SUTIKAGRUHA PACHPAOLI

42 Y/F

03/04/2023

SONOMAMOGRAPHY OF BOTH BREASTS

The fibro fatty tissue in both breasts appear normal

Evidence of solid appearing hypoechoic mass lesion with vertical orientation having irregular margins of size 2.1 x 2.3 x 2.9cm/vol.7.6cc is seen in 3'O clock position of left breast in peri areolar region .

No evidence of calcification noted

Mild vascularity is raised in it .

Minimum depth from skin is 6.3mm

Maximum depth from skin is 32.4mm

Both retroareolar region appear normal.

No obvious lump or cyst noted in right breast .

No evidence of lymphadenopathy noted.

Vascularity appears normal in both breasts .

**IMPRESSION : IRREGULAR MASS LESION IN LEFT BREAST
SUGGESTING POSSIBILITY OF MALIGNANT MASS (BIRADS 5).**

ADV :- FNAC /TRUE CUT BIOPSY.

Dr. Manisha Bhawatkar
(Consultant Radiologist & Sonologist.)

Dr. Aashish Bhawatkar
(Consultant Radiologist & Sonologist.)



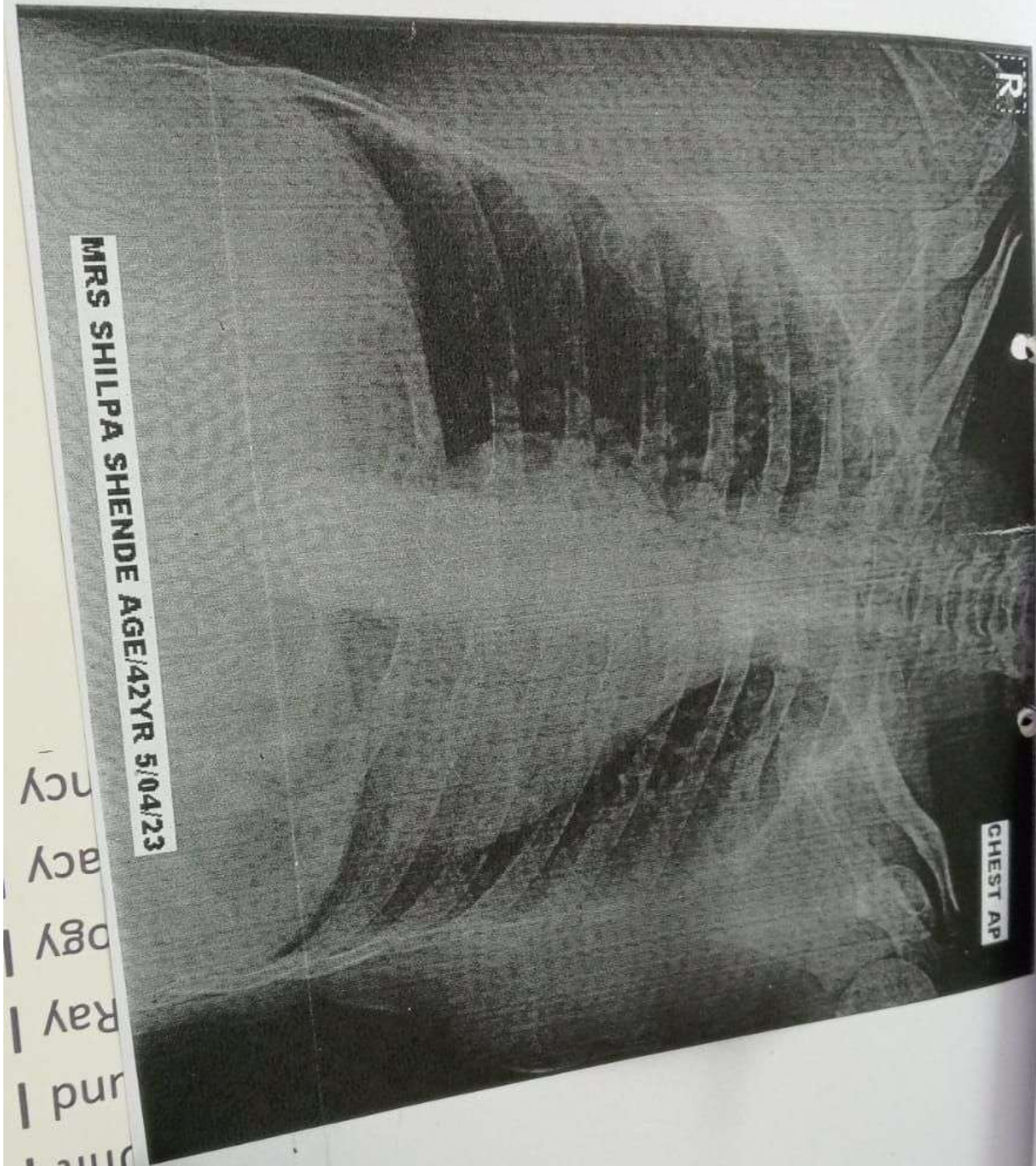

MRS SHILPA SHENDE AGE/42YR 5/04/23

lab |
unit |
nd |
Ray |
ogy |
acy |
ncy |

List of Empanelment held with Hope Hospital

