



త్రివేణి హాస్పిటల్

TRIVENI HOSPITAL



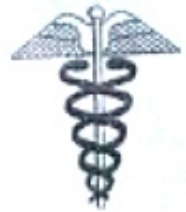

గ్రీన్లాండ్ హాస్పిటల్ గేటు ఎదురుగా, డాక్టర్స్ కాలనీ, నల్లగొండ.

Dr. G. TRIVENI

M.B.B.S., M.S.(Obgy.)

Obstetrician & Gynaecologist

Infertility Specialist

Regd. No. 52814

సహాయించు వేళలు :
ప్రసవశాల ఈ గం. 10-00 నుండి రాత్రి గం. 7-00 వరకు
అధివారం ఈ గం. 10-00 నుండి మ. గం. 2-00 వరకు

Cell: 7569550452, 6302900950

డా॥ జి. త్రివేణి

M.B.B.S., M.S.(Obgy.)

ప్రసూతి మరియు స్త్రీల వ్యాధి నిపుణులు

Regd. No. 52814

12:39 PM

Pt.'s Name Sushma w/o Srinivas Reddy Annam Age 25 Sex F

GPLAD

E 3 MA

Date: 10/4/23

Valid Upto: 28/4/23

Wt: 50 kgs

Temp: 97.8

PR: 82 bpm

BP: 110/70 mmHg

Heart: S1S2

Lungs: Clear

DOB: 03-03-2000

28/4/23/05
NT-FPM

C/O Nausea

01666666

Abn

PRPGR

PLA soft

Neck

Stretches

LMP: 21/01/23

EDD:

S.EDD:

ML:

Consanguinity Yes/No.

Menstrual Periods:

Reg/Irregular

R.

1. T. Pains 1-150

2. T. Throat D/H 1-150

3. T. Anger 2-150

4. T. Biocad 1-150

T. Vomiting 1-150

NT

PRIME SCAN CENTRE

DIAGNOSTICS & POLY CLINIC

Beside Kadimi Hospital,
Doctor's Colony,
NALGONDA-508 001 (TS)
primediagnosics.nlg@gmail.com
www.primescancentre.com
Ph: 93465 06085, 9705344683

PT. NAME MRS G SUSHMA

AGE/SEX: 25YRS/F

REF BY DR. TRIVENT. MS

DATE: 28-Apr-23

REAL TIME ULTRASONOGRAPHY OF GRAVID UTERUS

UTERUS: Enlarged in size.

E/o a well defined, regular gestational sac with fetal pole in it.

Fetal cardiac activity seen & regular (186 bpm).

Crown to rump length is 50 mm corresponding to 11 weeks 6 days of gestational age.

NT: 1.6 mm.

Nasal bone visualized

No e/o TR

Placenta seen Posteriorly upper segment grade '0'

Cervical length: 3.3 cm.

EDD(CGA): 11-11-2023.

E/o 18x9 mm subchorionic collection noted.

Ductus venosus shows normal wave form,
no e/o decrease / absent / reversal of diastolic flow

	PI	RI	S/D
Ductus venosus	1.0	0.6	2.7

IMPRESSION:

SINGLE LIVE INTRAUTERINE GESTATION OF 11 WEEKS 6 DAYS

SMALL SUBCHORIONIC COLLECTION

Repeat scan at 20 weeks

FOR EXACT EVALUATION OF SUSPECTED FGR SERIAL SCANS ARE HELPFUL.
IN SPITE OF SINCERE SEARCH, ABNORMALITIES CAN BE MISSED DUE TO TECHNICAL FACTORS.
FOR DETECTING MULTIPLE GESTATIONS, EARLY SCANS FROM 10 WEEKS ARE NECESSARY.
DETERMINATION OF FETAL SEX IS ILLEGAL (SECTION 497A IPC).
BLOOD WITH HPL DOPPLER STUDIES ARE HELPFUL IN EVALUATING VIABILITY.
THIRD TRIMESTER SCAN IS NOT FOR FETAL ANOMALIES.
CARDIAC ANOMALIES CAN NOT BE RULED OUT. SUGGESTED FETAL SCAN FOR CARDIAC EVALUATION.
HAVE NOT DISCLOSED THE SEX OF THE FETUS TO ANYBODY IN ANY MANNER.

(This is professional opinion, please consult with other necessary investigation, clinical examination)


DR. CH. PRASHANTH REDDY
MBBS, DMRD
REGD NO. 63302
CONSULTANT RADIOLOGIST

OUR FACILITIES: CT Scan, Ultrasound, Colour Doppler, Digital X-Ray,
Computerized Laboratory