

DOB ÷ 01/05/1996

EMP ÷ 04/02/2023

Weight ÷ 60kg Age - 26y 1f

Height - ÷ 5'3"

G - I

IR - Double Marker

TEST REQUISITION FORM (TRF)



Patient Details (PLEASE FILL IN CAPITAL LETTERS ONLY):

Name : Mrs. Aradhana
 Age : 26 Yrs : Months : Days :
 Sex : Male ☐ Female ☒ Date of Birth : DD MM YYYY
 Ph :

Client Details :

SPP Code SPLBP115
 Customer Name Diagnostica. Spn
 Customer Contact No
 Ref Doctor Name
 Ref Doctor Contact No

Specimen Details:

Sample Collection date :	Specimen Temperature :	Sent	Frozen (<-20°C) ☐	Refrigerator (2-8°C) ☐	Ambient(18-22°C) ☐
Sample Collection Time : <u>AM / PM</u>		Received	Frozen (<-20°C) ☐	Refrigerator(2-8°C) ☐	Ambient (18-22°C) ☐
Test Name / Test Code			Sample Type		SPL Barcode No
<u>Double marker</u> <u>DOB - 1/05/1996</u> <u>LMP - 4/02/2023</u> <u>wbwt - 5.3</u>			<u>Serum</u>		

Clinical History:

No. of Samples Received: 1
 Received by:

Note: Attach duly filled respective forms viz. Maternal Screening form(for Dual, Triple & Quad markers), HIV consent form, Karyotyping History form, IHC form,HLA Typing form along with TRF.



Dr. Kanchan's

Sonocare imaging

LL/6109/Oct-2017

Dr. Kanchan Choubey (Regd. No. MP-7658)

(MBBS, DMRD, DNB Radiodiagnosis)

+91 7999390464

+91 7770902701

• Ex Consultant Radiologist Bansal Hospital Bhopal

• Ex Consultant Radiologist KMCH, Coimbatore (TN)

PT. NAME:	MRS ARADHNA	AGE/SEX:	26/F
REF. BY:	DR. SHWETA SHRIVASTAV	DATE:	01/05/2023

OBSTETRIC ULTRASOUND (NT/NB scan)/early anomaly scan

LMP	04.01.2023
DGA (BY LMP)	16 WEEKS 5 DAYS

- Gravid uterus reveals single intrauterine gestation sac.
- Single fetus seen.
- CRL IS 5.7 cm corresponding to 12 week 0 day of estimated gestational age.
- Cardiac activity is observed. FHR= 171 beats/min.
- Fetal head, choroid plexuses, spine, limbs appear normal for GA.
- Trisomy marker :
 - ✓ NT- 0.6 mm, nasal bones are seen.
 - ✓ Normal ductus venosus flow.
 - ✓ No e/o tricuspid regurgitation noted.

- Placenta is developing in ANTERIOR wall. Chorionic lining is smooth & regular.
- No evidence of extra chorionic sac separation is seen.
- Internal OS of cervix is closed and endocervical canal appears normal.
- UTERINE ARTERY PI VALUES-RT UT ARTERY PI=1.6 LT UT ARTERY PI=1.8

IMPRESSION: Sonography obstetric reveals single live intrauterine early gestation corresponding to 12 weeks 0 days of estimated gestational age.

Advice: Target scan at 18 -20 week.

I, DR. KANCHAN CHOUBEY, DMRD, DNB DECLARE THAT WHILE CONDUCTING USG I HAVE NEITHER DECLARED NOR DISCLOSED THE SEX OF HER FETUS TO ANYBODY IN ANY MANNER.

DR KANCHAN CHOUBEY, DMRD, DNB

Ultrasound Report

Page 1

EXAM

IT
: aradhna
41216-23-05-01-16
Date:
F

Accession #:
Exam Date: 01/05/2023
Exam Type:
Sonographer:



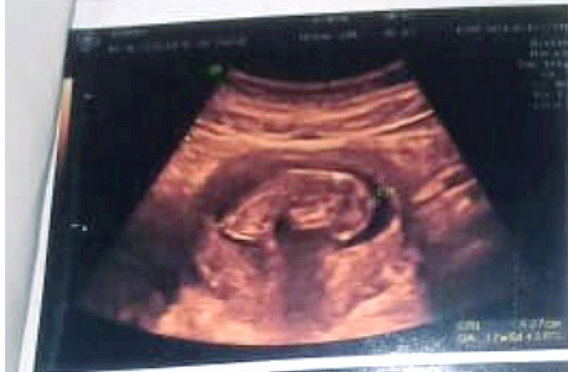

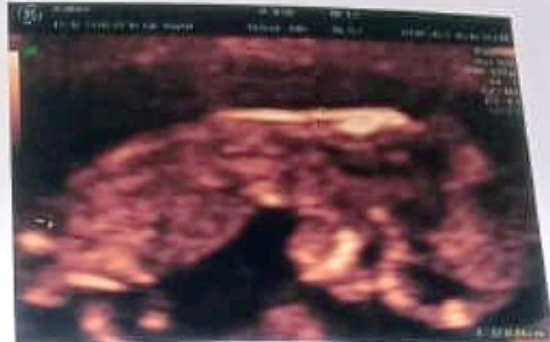

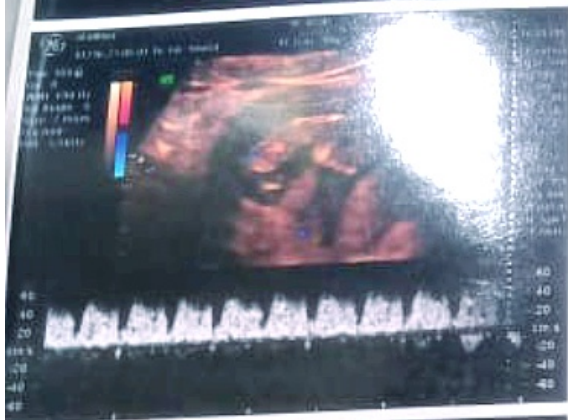

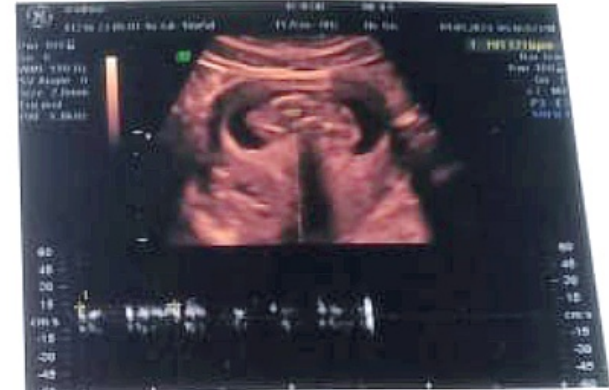

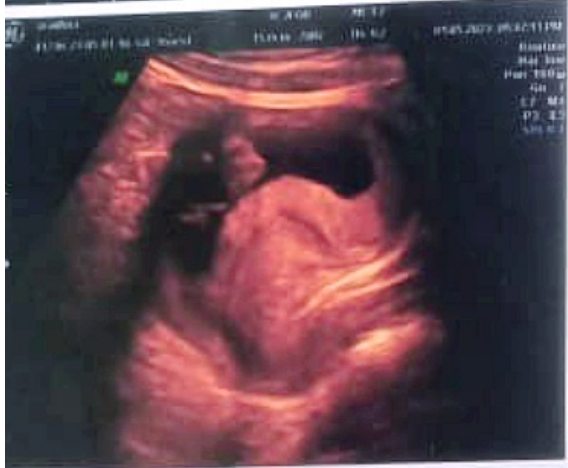

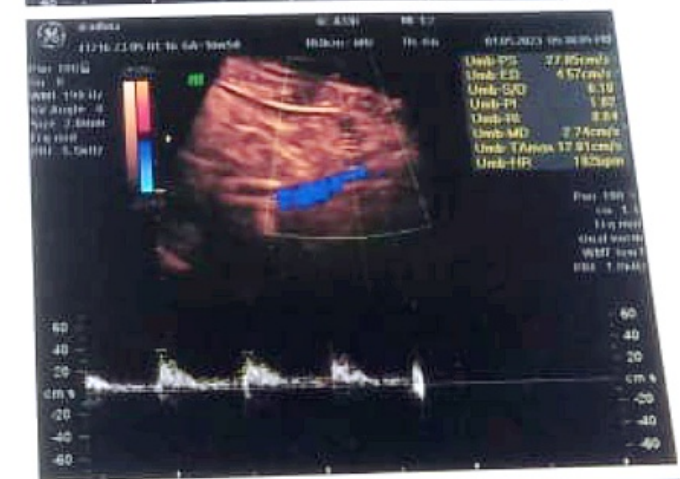

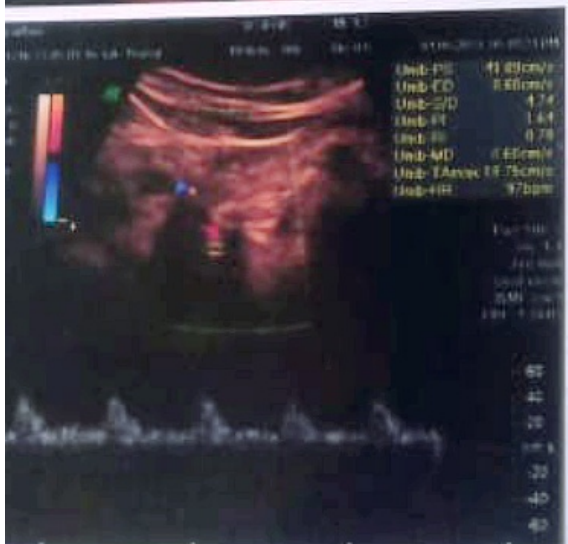

01/05/2023 Page 1/2

Exam Type:

Name: aradhna DOB: Sex: Female

Pac ID: 41216-23-05-01-16 Port Phys:

Ref Phys:

Indication:

Save:

LMP: 04/01/2023 GALLMP: 04/05/2023 (DOB)MP: 11/10/2023 C ☐ Ab ☐

DOC: SGA/MMA: 12w0d (DOB)AIA: 11/11/2023 P ☐ Sc ☐

EFW (Hadlock)	Value	Range	Age	Range	Graph
AC/SPG/FL/HC					Williams NA

JD Measurements	AI/A	Value	in1	in2	in3	Math	Age	Range	Dev
CR (Hadlock)	✓	5.27 cm	5.27			1st	12w0d	11w0d-12w0d	<3.0%

Dispute Measurements	Value	in1	in2	in3	in4	in5	in6	Math
Length								
FL	41.88 cm	27.85	31.09					mm
EL	8.89 cm	8.57	9.20					mm
TA/MS	19.75 cm	12.91	21.79					mm
MS	8.88 cm	7.71	10.05					mm