



త్రివేణి హాస్పిటల్

TRIVENI HOSPITAL



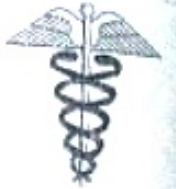

గ్రీన్లాండ్ హాస్పిటల్ గేటు ఎదురుగా, డాక్టర్స్ కాలనీ, నల్లగొండ.

Dr. G. TRIVENI

M.B.B.S., M.S.(Obgy.)

Obstetrician & Gynaecologist

Infertility Specialist

Regd. No. 52814

12:01 pm

Cell: 7569550452, 6302900950

24257116

డా॥ జి. త్రివేణి

M.B.B.S., M.S.(Obgy.)

ప్రసూతి మరియు స్త్రీల వ్యాధి నిపుణులు

Regd. No. 52814

Pt's Name: Ramadevi w/o Ravi Vill. Nlg

GPLAD

EUMA TAG

Age: 32y Sex: F

Date: 3/5/23

Valid Upto: 17/5/23

Wt: 69kg

40 weeks

Temp: 100

016ul for

PR: 80mt

AM

BP: 110/70 mmHg

PR: 80

Heart: S1S2

P.A. cut just per

Lungs: NAD

AM

DOB: 06/04/1989

Adm

Pho. Care
17 May

Double myx

Myo Morid gel
100
T. Amagel SR
200mg
150

R
1. T. Pains SR
150

2. T. Folicare
100

3. T. Biocal D3
100

4. PL Prot pain
C neck

16/5/23

T. Vanilax
100

P

PRIME SCAN CENTRE

DIAGNOSTICS & POLY CLINIC

Beside Kadimi Hospital,
Doctor's Colony,
NALGONDA-508 001 (TS)
primediagnosics.nlg@gmail.com
www.primescancentre.com
Ph: 93465 06085, 9705344683

PT NAME: MRS. G RAMADEVI

AGE/SEX: 32YRS/F

REF BY: DR. TRIVENI MS

DATE: 3-May-23

REAL TIME ULTRASONOGRAPHY OF GRAVID UTERUS

UTERUS: Enlarged in size.

E/o a well defined, regular gestational sac with fetal pole in it.

Fetal cardiac activity seen & regular | 162 bpm |.

Crown to rump length is 58 mm corresponding to 12 weeks 3 days of gestational age.

NT: 1.8 mm.

Nasal bone visualized

No e/o TR

Placenta seen anteriorly upper segment grade '0'

Cervical length: 3.8 cm.

EDD(CGA): 12-11-2023.

Ductus venosus shows normal wave form.

no e/o decrease / absent / reversal of diastolic flow

	PI	RI	S/D
Ductus venosus	1.1	0.6	3.0

IMPRESSION:

SINGLE LIVE INTRAUTERINE GESTATION OF 12 WEEKS 3 DAYS

Repeat scan at 20 weeks

FOR EXACT EVALUATION OF SUSPECTED MALFORMATIONS SCANS ARE HELPFUL IN LIGHT OF SINCERE SEARCH. ABNORMALITIES CAN BE MISSED DUE TO TECHNICAL FACTORS. FOR DETECTING MULTIPLE GESTATIONS, EARLY SCANS FROM 12 WEEKS ARE NECESSARY. DETERMINATION OF FETAL SEX IS ILLEGAL (SECTION ACT 1994). IN ACH WITH FETAL DOPPLER STUDIES ARE HELPFUL IN EVALUATING FETALITY. THIRD TRIMESTER SCANS ARE NOT FOR FETAL ABNORMALITIES. CARDIAC ABNORMALITIES CAN NOT BE RULED OUT. SUGGESTED 1994 SCAN FOR CARDIAC EVALUATION. HAVE NOT DISCLOSED THE SEX OF THE FETUS TO ANYBODY IN ANY MANNER.

(This is a professional opinion, please consult with other necessary investigation, clinical examination)


DR. CH. PRASHANTH REDDY
MBBS, DMRD
REGD NO: 63302
CONSULTANT RADIOLOGIST

OUR FACILITIES: CT Scan, Ultrasound, Colour Doppler, Digital X-Ray,
Computerized Laboratory