

Patient Name: **MRS VINITA RAGHUWANSHI**

Date: **29/04/2023**

Patient Id: **7083**

Age/Sex: **29 Years / FEMALE**

Ref Phy: **DR. SARMEEN AALAM DGO**

Examination : Obstetric USG of First Trimester Scan Report (Level -1)

Dating	LMP	GA	EDD
		Weeks	Days
By LMP	LMP: 16/02/2023	10	2
By USG		11	4
AGREED DATING IS (BASED ON LMP)			

Single live intrauterine gestation

OBSTETRIC USG STUDY

Fetus : Single Lie: Longitudinal
Fetal Movement: Adequate FCA : 164 bpm
Liquor : Normal
Placenta : Anterior

Biometry(Hadlock)

CRL 47.2 mm 11weeks 4days
CERVIX 40mm long with closed canal

Aneuploidy markers:

Nuchal Translucency 0.8 mm Normal
Both Nasal Bones 1.6 mm Normal
Umbilical cord 3 vessels cord
Tricuspid Flow No TR

Fetal anatomy :

Head : shape & size normal , Neck: normal , Spine: normal, Choroid plexus , Cerebral peduncles ,intracranialallucency , AD normal.
Face: Orbits, lenses, PMT, mandible gap sign normal.
Thorax: Lung parenchyma , CT ratio , diaphragm normal.
Abdomen : Normal ant. Abdominal wall & cord insertion.
Fetal stomach , bowel loops, Kidneys , UB are normal.
Extremities: Both upper & lower limbs are normal. Hands , feet seen.
Fetal Spine Normal.

Vessels	S/D	RI	PI	Remarks
Right Uterine Artery	3.4	0.71	1.39	
Left Uterine Artery	4.3	0.77	1.71	
Mean Uterine Artery			1.55	
Ductus venosus	2.4	0.59	0.89	PSV=-36.6 Normal waveform Pattern

Impression: - Single live Intrauterine gestation corresponding to a gestational age of 11 Wks 4 days. Gestational age assigned as per biometry (CRL)

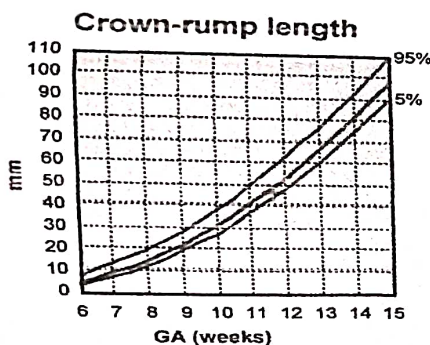

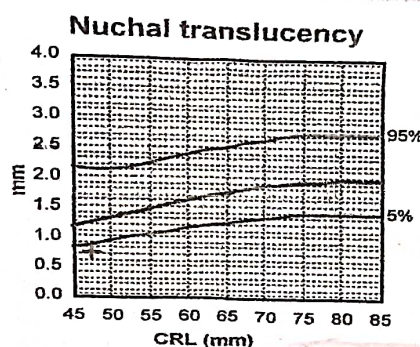

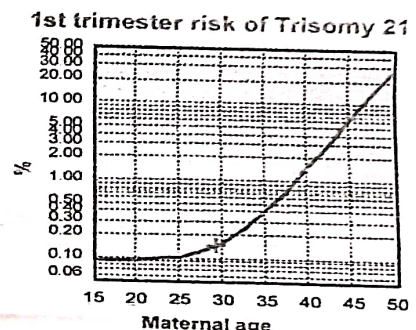

Please note that all anomalies can not be detected all the times due to various technical and circumstantial reasons like gestation period, fetal position, quantity of liquor etc. The present study can not completely confirm presence or absence of any or all the congenital anomalies in the fetus which may be detected on post natal period. Growth parameters mentioned herein are based on International Data and may vary from Indian standards. Date of delivery (at 40 weeks) is calculated as per the present sonographic growth of fetus and may not correspond with period of gestation by L.M.P. or by actual date of delivery. As with any other diagnostic modality, the present study should be correlated with clinical features for proper management. Except in cases of Fetal Demise or Missed Abortion, sonography at 20-22 weeks should always be advised for better fetal evaluation and also for base line study for future reference.

Declaration of Doctor/Person conducting ultrasonography/image scanning

I, **DR SUPRIYA MAHESHWARI** declare that while conducting sonography on **MRS VINITA RAGHUWANSHI**, I have neither detected nor disclosed the sex of the fetus to anybody in any manner.

DR SUPRIYA MAHESHWARI
MD, RADIOLOGY
CONSULTANT RADIOLOGIST
Reg No : 11111



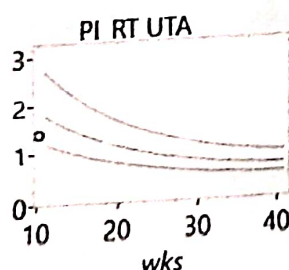

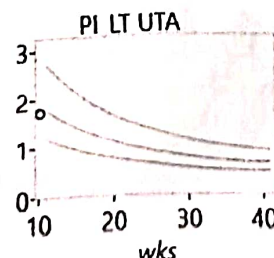

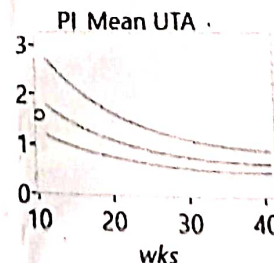

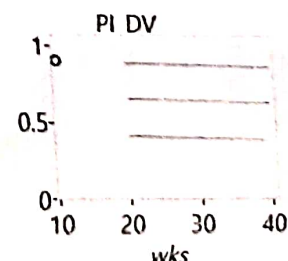

70:07 8707/90746

हेल्थ केयर क्लिनिक

DR SINGH ~ 8
REDM NOTE 8 PRO

शरमीन आलम

म. बी. बी. एस
डी. जी. ओ. (स्त्री रोग विशेषज्ञ) महाराष्ट्र

सुबह 10 बजे से दोपहर 1 बजे तक



» EX-RESIDENT IN
DATTA MEGHAE INSTITUTE OF MEDICAL
SCIENCE [DMIMS] WARDHA, MAHARASHTRA)
» EX-RESIDENT IN
SHALINITAI MEGHE HOSPITAL & RESEARCH
CENTER NAGPUR (MAHARASHTRA))

रविवार अवकाश मो. 9111735817

Name Vinita Age/Sex.....

R/o Date... 15/4/2023

फीस 200 रुपये
केवल 7 दिन के लिए मान्य

go - ANC - 2 months - 1. cold -

Wynne - 45 kg

LMP - 16/2/2023

EOD - 23/11/2023

POG - 8.2 mls

BP - 112/70 mmHg

Go - 13.6 kg

Gr - 13.6 kg

PS - 13.6 kg

RS - 13.6 kg

AG - 13.6 kg

HW, Hg, Ag, Wore

Double molar

WH, T₃, T₄

TSH 0.037

↓ 67000/ai

Cp Pituitary - 0.00 x 5

Re Uterus - 10 x 10

Cp Ovary - 1/2 10 x 5

Syr Uterus - 10 x 10

Re Pituitary - 0.00 x 5

Ado
USG - 10
for
fetal and
egg

MP-15009

27/4/2023

Re Uterus - 10 x 10

Re Vagina - 6.00 x 10

भारत सरकार
Government of India

विनीता

Vineeta

जन्म तिथि/DOB: 04/05/1990

महिला/ FEMALE



5680 1943 6342

मेरा आधार, मेरी पहचान