



NIMISHKA X-RAY, SONOGRAPHY & COLOUR DOPPLER CENTRE

Dr. (Mrs.) Kshama Shende (Bahile)

MBBS, DMRD

MMC Reg. No. 88947

PCPNDT Reg. No. 415/2012

G-3, Kamala Towers,
Beside Tuli Inox,
Indora Square,
NAGPUR - 440 017

Name	: Mrs. Bobby Lokhande	Date	: 11/05/2023
Ref. By	: Pachpaoli Womens Hospital NMC	Age / Sex	: 32 / F
Patient ID	: 1105202302		

OBSTETRIC SONOGRAPHY (ANOMALY SCAN)

LMP : 06-01-2023 = 17 wks 6 days.
EDD : 13-10-2023

There is a single, live, intrauterine fetus with vertex presentation, longitudinal lie, Spine facing anteriorly.

Fetal cardiac activity regular, FHR - 165 b/min

Liquor is adequate for GA.

Placenta is located on fundoposterior wall, grade II maturity, not low lying, Cervix -3.2cm. Internal os is closed.

Fetal movements well appreciated.

Right uterine A PI -- 0.67. ; Left uterine A PI -- 0.88. ; Mean uterine A PI -- 0.77

FETAL PARAMETERS :

B.P.D. : 42.5 mm = 18 weeks 6 days.
Femur : 29.8 mm = 19 weeks 1 days
Humerus : 26.7 mm = 18 weeks 3 days.
Head Circumference : 163.1 mm = 19 weeks.
Abdominal Circumference : 135.4 mm = 19 weeks.
Avg .GA(US) = 19 weeks.
EDD : 05-10-2023
Estimated Foetal Weight : 273 +/- 41 gms.

EVALUATION OF FETAL ANOMALIES;

HEAD: No obvious intra cranial lesion noted. Cerebellum is normal. TCD --18.1 mm. Cisterna magna -- 4.5 mm.

SPINE: CVJ and spine are normal.

FACE: Both orbits, nose and mouth are normal. No e/o cleft lip. Nasal bones are normal.

THORAX: Heart is central in position. Normal cardiac situs. Four chambered view seen. No space occupying lesion in thorax. No e/o pleural or pericardial effusion.

ABDOMEN: Abdominal situs normal. Both kidneys, bladder and stomach bubble are normal. No e/o fetal ascitis. Abdominal wall intact. Insertion of cord on abdominal wall is normal.

EXTREMITIES: All fetal long bones visualised. No abnormality seen.
Three vesseled cord seen.

ME
 ce of Delivery : Home /
 genital Malformation if
 Natal Problems if any

ENTIAL VAC

Vaccine	Due Date
BCG + OPV	
DPT10PV1+HEPB, + HIB1	
DPT20PV1+HEPB2, + HIB2	
DPT30PV3+HEPB3, + HIB3	
MEASLES + Aq.	
MMR + Aq.	
1st Booster OVP+DPT+Hib	
Typhoid	
MMR (Booster)	
2nd Booster OPV + DPT	
Typhoid	
Typhoid	
Lowdose D.PT.	
Hepatitis B + Cervical Cancer	

GENETIC MARKER SCREENING :

Findings	Remarks	Findings	Remarks
Mega Cisterna Magna	No	Ventriculomegaly	No
Three vessel cord	Yes	Nasal Bone ossification	Yes
Nuchal fold Thickness	Normal	Choroid plexus cyst	No
Proximal limb length shortening	No	Pelviectasis	No
Echogenic bowel	No	Echogenic cardiac focus	No

IMPRESSION : SINGLE, LIVE, NORMAL, INTRAUTERINE GESTATION OF 19 WKS.

NO OBVIOUS CONGENITAL ANOMALY SEEN.
 Not all congenital anomalies can be ruled out by ultrasound examination.

I HAVE NEITHER DETECTED NOR DISCLOSED THE SEX OF FETUS TO ANYBODY IN ANY MANNER.

Shende
 Dr.Kshama Shende,DMR

SHIKA XRAY S
 Mrs Bobby Lokhande
 Y : Dr.Kshama Shende



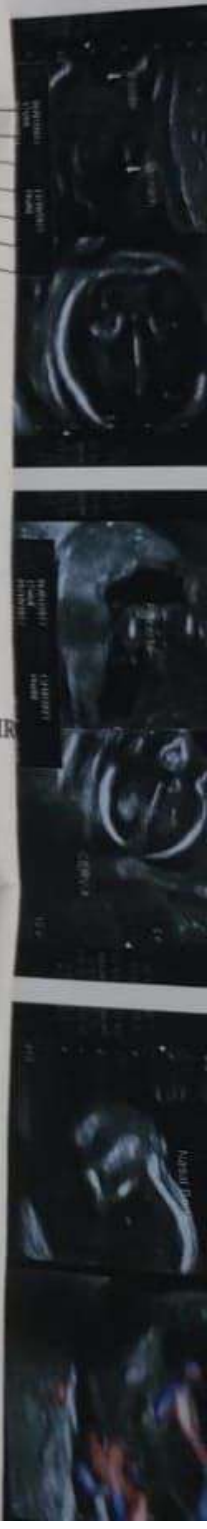

दिल्यानंतर :
 इंजेक्शन दिल्यानंतर जागेवर हो
 वा काखेत आली तर डॉक्टरांना
 इंजेक्शन दिल्यावर बाळाला किंवा
 ते आणव्या गाठ येते दोन दिवस
 एम.आर. लस दिल्यानंतर ८-९
 घेतावे.

USHKA XRAY SONOGRAPHY CENTER, INDORA Sq., NAGPUR

Pat ID : Mrs. Bobby Lokhande

AGE : 32

SEX : F

DATE : 11/05/2023

REF. BY : Dr. Kashama Shende, DMRD

REF. BY : Pachpaoli Womens Hospital NMC



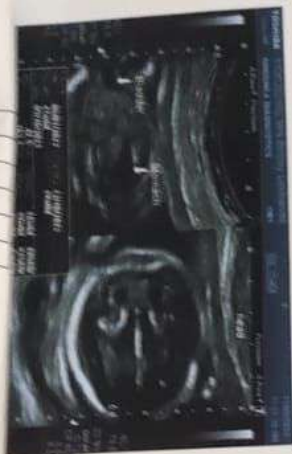

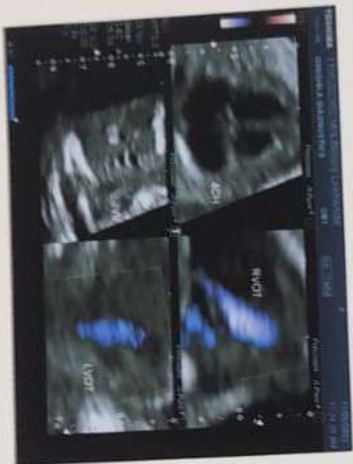

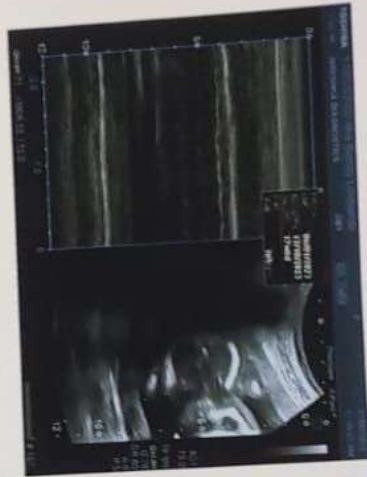

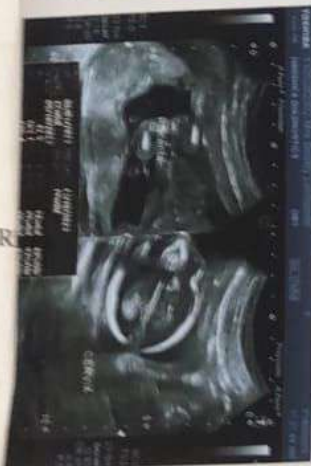

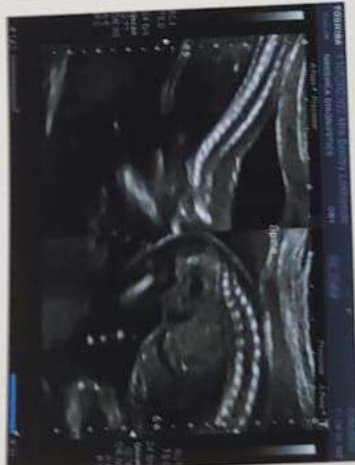

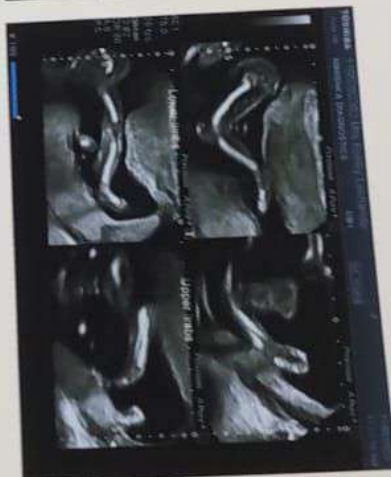

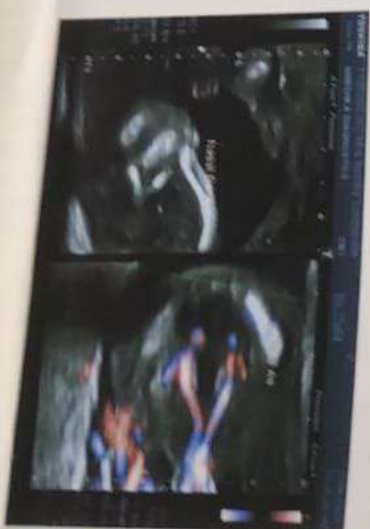

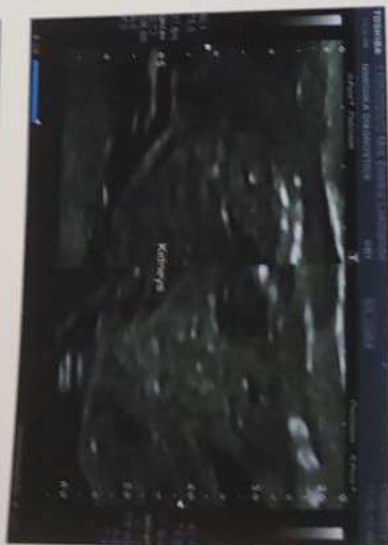

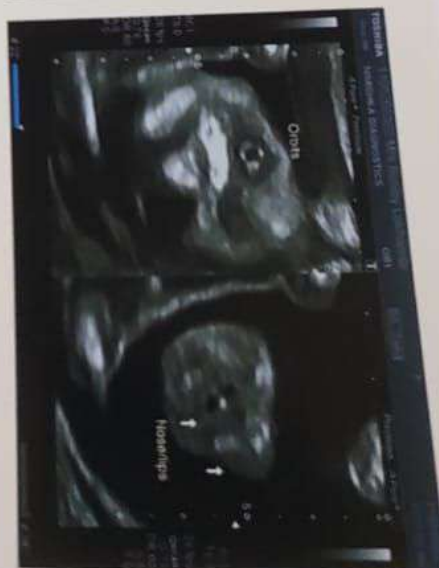

Remarks

No

Yes

No

No

No

NER

a Shende, DMRD