



త్రివేణి హాస్పిటల్

TRIVENI HOSPITAL



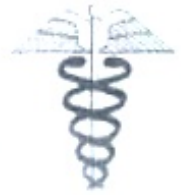

గ్రీన్లాండ్ హాస్పిటల్ గేటు ఎదురుగా, డాక్టర్స్ కాలనీ, నల్లగొండ.

Dr. G. TRIVENI

M.B.B.S., M.S.(Obgy.)

Obstetrician & Gynaecologist

Infertility Specialist

Regd. No. 52814

సంప్రదించు వేళలు :
ప్రసవోత్తర డి. గె. 10-00 నుండి రాత్రి గె. 7-00 వరకు
అనివారం డి. గె. 10-00 నుండి మే. గె. 2-00 వరకు

Cell: 7569550452, 6302900950

డా॥ జి. త్రివేణి

M.B.B.S., M.S.(Obgy.)

ప్రసూతి మరియు స్త్రీల వ్యాధి నివారణ

Regd. No. 52814

Pt.'s Name Mrs. Amala w/o Nagulu Vill Chityala Age 20 Sex F

GPLAD

Date: 15/05/23

Valid Upto: 29/05/23

Wt : 44 kgs
Temp : N
PR : 80/min
BP : 110/70 mmHg
Heart : S1S2
Lungs : NAD
DOB: 20-03-2001

clo Mixed person
O/G Acc: Trau
Afebr
Pallor +
PR 80 u
P/A 110/70
Muc
PR 44 Bulky

LMP : 16/2/23
EDD : 23/11/23
S.EDD : 24/11/23
ML : 3 months
Consanguinity Yes/No
Menstrual Periods : 5 days
Reg/Irregular
J-P.P

Adv
VPT
ANC
TSH profile
Scar
Doublemark
Brave

3 HUCOA 5 K/100
T. Divastone 15d
110mg
T. Algeston SR
200mg
15d
T. Monof 200mg
7d
T. Tutat
17d

R
1. T. ParvDS
15d
2. T. Trest DH2
11d
3. T. Zensu
15d

PRIME SCAN CENTRE

DIAGNOSTICS & POLY CLINIC

* Beside Kadimi Hospital,
Doctor's Colony,
NALGONDA-508 001 (TS)
primediagnosics.nlg@gmail.com
www.primescancentre.com
Ph: 93465 06085, 9705344683

PT. NAME: MRS. P. AMALA

AGE/SEX: 20 YRS/F

REF BY: DR. TRIVENI MS

DATE: 15-May-23

REAL TIME ULTRASONOGRAPHY OF GRAVID UTERUS

UTERUS: Enlarged in size.

E/o a well defined, regular gestational sac with fetal pole in it.

Fetal cardiac activity seen & regular (145 bpm).

Crown to rump length is 68 mm corresponding to 12 weeks 3 days of gestational age.

NT: 2.1 mm.

Nasal bone visualized

No e/o TR

Placenta seen posteriorly upper segment grade '0'

E/o 43x16 mm subamniotic hemorrhage noted at lower end of placenta

Cervical length: 3.2 cm.

EDD(CGA): 24-11-2023.

Ductus venosus shows normal wave form,
no e/o decrease / absent / reversal of diastolic flow

	PI	RI	S/D
Ductus venosus	1.1	0.5	2.2

IMPRESSION:

SINGLE LIVE INTRAUTERINE GESTATION OF 12 WEEKS 3 DAYS

SUBAMNIOTIC HEMORRHAGE

Repeat scan at 20 weeks

FOR EXACT EVALUATION OF SUSPECTED LGR SERIAL SCANS ARE HELPFUL
IN SPT OF SINGLE SCANS. ABNORMALITIES CAN BE MISSED DUE TO TECHNICAL FACTORS.
FOR DETECTING HEARTY FORMATIONS, EARLY SCANS FROM 10 WEEKS ARE NECESSARY.
DETERMINATION OF FETAL SEX IS ILLEGAL [SECTION 497 1994].
IN SPT WITH FTH, DOPPLER ISSUES ARE HELPFUL IN EVALUATING VARIETY.
THIRD TRIMESTER SCAN IS NOT FOR FETAL ANOMALIES.
CARDIAC ANOMALIES CAN NOT BE RULED OUT. SUGGESTED 20W SCAN FOR CARDIAC EVALUATION.
I HAVE NOT DISCLOSED THE SEX OF THE FETUS TO ANYBODY IN ANY MANNER.

(This is professional opinion, please correlate with other necessary investigation, clinical examination.)



DR. CH. PRAASHANTH REDDY
MBBS, DMRD
REGD NO: 83302
CONSULTANT RADIOLOGIST

**OUR FACILITIES: CT Scan, Ultrasound, Colour Doppler, Digital X-Ray,
Computerized Laboratory**