



॥ श्री ॐ ॥  
॥ श्रीकृष्ण ॥

॥ ॐ नमो भगवते वासुदेवाय ॥  
॥ श्री श्रीराधागोपीनाथ रोगचिकित्सा मंदिर ॥

डोळ्यांच्या मोतीबिंदू इ. ची शस्त्रक्रिया  
सोय  
उपलब्ध



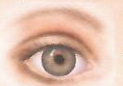

# बोरकर मल्टिस्पेशालिटी हॉस्पिटल

रजि.नं. 943 (N.M.C.)



डॉ. अतुल अनिल बोरकर

M.B.B.S. (जनरल प्रॅक्टिशनर)

D.O.M.S. (नेत्ररोग तज्ञ)

C.P.O.S. (तिरळेपना, बालनेत्र रोग तज्ञ)

- Ex. Ophthalmic Surgeon  
Civil Hospital. Wardha
- Ex. Register  
Mahatma Eye Bank & Eye Hospital, Nagpur
- Ex. Fellow in Paediatric Ophthalmology & Strabismology  
Anuradha Eye Hospital, Sangli (M.S.)  
Regd. No. 2001020975

डॉ. गायत्री अतुल बोरकर

M.B.B.S., D.G.O. (स्त्री व प्रसूती रोग तज्ञ)

- Ex. Consulting Gynaecologist  
Daga Hospital, Nagpur  
Matruseva Sangh, Mahal, Nagpur
- Ex. Gynaecologist  
Civil Hospital, Bhandara  
Reg. No. 2001020810

बोरकर हॉस्पिटल, 31 शिवांगी ले-आऊट, इंगोले चौक, मुडेंच्या शाळेजवळ, हुडकेश्वर रोड, नागपूर. मो. 09923817745

## उपलब्ध सुविधा

### स्त्री रोग:-

- नॉर्मल डिलीव्हरी
- सिझेरियन शस्त्रक्रिया
- गर्भाशयाची शस्त्रक्रिया

### नेत्र रोग:-

- बिनटाक्याची, बिना सुंधणीची  
मोतीबिंदू शस्त्रक्रिया (Phaco)  
व कृत्रिम लेन्स प्रत्यारोपण
- काचबिंदू उपचार व शस्त्रक्रिया
- तिरळेपणा शस्त्रक्रिया

### इतर :-

- जनरल सर्जरी
- अस्थिरोग उपचार व शस्त्रक्रिया
- उच्चरक्तदाब
- मधुमेह
- हृदयरोग
- दमा
- टि.बी. उपचार
- एक्स-रे
- रक्त तपासणी
- लसीकरण
- सोनोग्राफी

॥ श्रीहरि:शरणम् ॥

दिनांक :

Patel Kishor Hood

10/5/23

Dr. at Birth - 2/01/2000

L.M.P - 11/02/2023

Weight - 6.1 kg

Height - 157 cm

No. of children in house

USG - Pelvic Ultrasound - NT - (0.14 cm)

Adv

10/5/23

Tripal marker bear

-23611285

GAZ



NAME: MRS. PAYAL HOOD  
REF BY: DR. G. BORKAR

DATED: 10 May 2023  
AGE/SEX: 23 Y/F

**OBSTETRIC SONOGRAPHY REPORT**

LMP: 02/02/2023

GEST AGE: 13WKS 6DAYS

EDD: 09/11/2023

- Uterus is bulky and shows Single live intrauterine gestation.
  - The CRL measures 7.81cm and corresponds to the gestational age of 13wks 6days.
  - Fetal cardiac activity is appreciated (143bpm). Yolk sac is seen.
  - Normal blood flow in ductus venosus and tricuspid valve seen.
  - Nasal bone is visualized. Nuchal translucency is normal in size (0.16cm).
  - Intracranial translucency appears normal.
  - Calvarium is seen in present scan.
  - Placenta is developing globally. No retro chorionic hematoma/collection.
  - Cervix measures 2.9cm and is normal in length.
  - On Doppler study, mean PI of uterine artery is 1.05 and is normal for gestation.
- To rule out foetal anomalies, scan at 18-22 wks is advisable.

**OPINION:**

SINGLE LIVE INTRAUTERINE FOETUS WITH SONIC MATURITY OF 13-14WKS.  
SONIC EDD - 09/11/2023

| CRL  | NT   | PERCENTILE |
|------|------|------------|
| 7.81 | 0.16 | 14         |

(Ref - FMF calculator)

All measurements including estimated foetal weight, are subject to statistical variations.  
Not all anomalies can be detected on sonography. Much of them depends on fetal position at the time of sonography.  
I have neither detected nor disclosed sex of fetus to anybody in any manner.

Thanks for referral!!!

**FACILITIES:**

Whole Body Multi slice CT Scan, Whole Body Digital X-Ray, All Procedures, Digital Mammography, 3D-4D Ultra Sonography, Color Doppler, 2D ECHO/TMT/ECG/PFT/EMG, Pathology, 2nd Opinion

DR. SNEHAL VAIDYA JIBHAKATE  
MBBS, MD, BCFRG