

ASHA BHAVAN NURSING HOME

SIRASPETH, NAGPUR. Ph. : 2701958

OBSTETRICAL ULTRA SONOGRAPHY

Name	Mrs. Neha Sachin Bagde	22.05.2023
REF. BY	DR. Kastoori Prasad MBBS DGO	

-: OBSTETRICAL ULTRASOUND :-

Gestational age by LMP is 12 weeks 4 days

Single live foetus is seen in uterus.

Cardiac activity is noted. Heart rates 160 b/mt.

CRL is 5.8 cm and is corresponding to 12 weeks 3 days

Both ovaries are normal in shape and size.

No adnexal mass is seen.

EDD by USG -01.12.23

NT = 1.4mm

Nasal bone Appreciated at the time of USG .



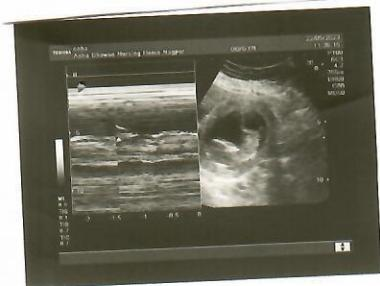

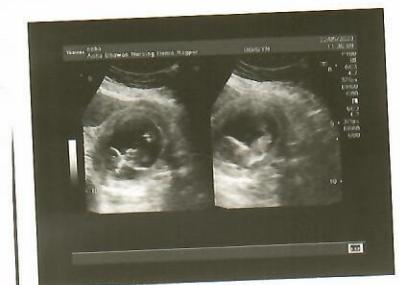

IMPRESSION

➤ Single live intrauterine pregnancy of 12 weeks 3 days gestation.

- I have neither detected nor disclosed the sex of her foetus to anybody in any manner.

Dr. Jeetendra H. Vidhani

M.B.B.S. (Nagp.), D.M.R.E (Mumbai)

M.M.C. Reg. No. : 078357 SONOLOGIST

(Detailed Scan is suggested for Anomalies)