

# TEST REQUISITION FORM (TRF)



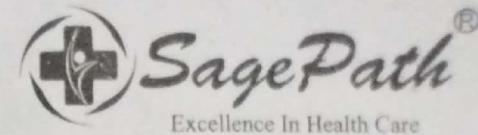

## Patient Details (PLEASE FILL IN CAPITAL LETTERS ONLY):

Name : MRS. JAYA AYAM

Age : 29 Yrs : \_\_\_\_\_ Months \_\_\_\_\_ Days

Sex : Male  Female  Date of Birth : 01 01 1992

Ph : \_\_\_\_\_

## Client Details :

SPP Code SPLUG020

Customer Name msp pathology

Customer Contact No \_\_\_\_\_

Ref Doctor Name B. DUBEY MD

Ref Doctor Contact No \_\_\_\_\_

## Specimen Details:

Sample Collection date :	Specimen Temperature :	Sent	Frozen (<-20°C) <input type="checkbox"/>	Refrigerator (2-8°C) <input type="checkbox"/>	Ambient(18-22°C) <input type="checkbox"/>
Sample Collection Time :		Received	Frozen (<-20°C) <input type="checkbox"/>	Refrigerator(2-8°C) <input type="checkbox"/>	Ambient (18-22°C) <input type="checkbox"/>

Test Name / Test Code	Sample Type	SPL Barcode No
<u>Triple markers</u>	<u>Serum</u>	<u>24132624</u>
<u>D.OB - 08/10/1992</u>		

Clinical History: Lmp - 15/02/2023, weight, 41KG

Height, 5'0ft

Note: Attach duly filled respective forms viz. Maternal Screening form(for Dual, Triple & Quad markers), HIV consent form, Karyotyping History form, IHC form, HLA Typing form along with TRF.

No. of Samples Received: 0 /

Received by:

CERVIX UTERII IS 3.3 CM LONG. INTERNAL OS OF CERVIX IS CLOSED.  
CERVIX AND PELVIC ADNEXAE ARE WITHIN NORMAL LIMITS.

NAME: SMT. JAYA AYAM  
REF. BY: DR (MRS) B. DUBEY  
LMP : 15/02/2023 EDD: 22/11/2023  
INDICATION : NO. 1 ( CONFIRM CONCEPTION AND VIABILITY)  
REAL-TIME B-MODE PELVIC SCANNING REVEALS :

AGE/SEX: 29YRS/F  
DATE: 04/05/2023  
LMP GUIDED GA : 11.1 WEEKS

ANTEVERTED GRAVID UTERUS IN MIDLINE MEASURING 11CMX6.7CMX8CM.  
MYOMETRIAL ECHOES ARE HOMOGENOUS.

A SINGLE GESTATIONAL SAC IS SEEN IN INTRAUTERINE LOCATION.  
IT HAS FAIRLY WELL-DEFINED OUTLINE AND REGULAR MARGINS.  
MEAN SAC DIAMETER IS 5.10 CM, CORRESPONDING TO 10.5 WEEKS GESTATION.  
IMPLANTATION IS IN FUNDAL PORTION OF CAVITY.  
TURIGIDITY OF THE SAC IS WELL MAINTAINED.

EMBRYONIC POLE AND SECONDARY YOLK SAC ARE SEEN WITHIN THE SAC.  
EMBRYONIC CARDIAC ACTIVITY IS PRESENT; FHR : 174 /MIN. REGULAR.  
CRL IS 3.43CM CORRESPONDING TO 10.2 WKS GESTATION.

CHORIO-DECIDUAL REACTION APPEARED ADEQUATE.  
THERE IS NO E/O SUB-CHORIONIC COLLECTION AT THE TIME OF EXAMINATION.

CERVIX UTERII IS 3.3 CM LONG. INTERNAL OS OF CERVIX IS CLOSED.  
URINARY BLADDER AND PELVIC ADNEXAE ARE WITHIN NORMAL LIMITS.  
BOTH OVARIES ARE NORMAL IN SIZE AND APPEARANCE.  
NO FREE FLUID SEEN IN PELVIC CAVITY.

MATERNAL ABDOMINAL SCANNING REVEALS NORMAL SIZED LIVER, GALL-BLADDER, KIDNEYS,  
PANCREAS AND SPLEEN. NO FREE FLUID OR ABDOMINAL LYMPHADENOPATHY VISUALISED.  
NO EVIDENCE OF OBSTRUCTIVE UROPATHY SEEN ON EITHER SIDE.

USG GUIDED EDD : 28/11/2023 .

**IMP: 1) NORMALLY SITED LIVE INTRA-UTERINE GESTATION.  
CGA: 10.2 WEEKS (DELAYED CONCEPTION).  
2) PELVIC SCAN IS WITHIN NORMAL LIMITS.**

**(REVIEW SUGGESTED BETWEEN 11.6-13.6 WEEKS FOR EARLY ANOMALY  
AND NT/NB SCAN....17/05/2023 TO 01/06/2023).**

I, DR. SHAILAJA GHOSH, DECLARE THAT WHILE CONDUCTING ULTRASOUND SCANNING ON  
MRS. JAYA AYAM, I HAVE NEITHER DETECTED NOR DISCLOSED THE SEX OF HER FOETUS TO  
ANYBODY IN ANY MANNER.

**DR. SHAILAJA GHOSH  
(SONOLOGIST)**

- THANKS FOR REFERENCE.
- PRE-NATAL SEX-DETERMINATION TEST IS NOT DONE HERE.

Dr. Shailaja Ghosh  
HNO. 1019  
C.G.  
Reg. No. CGMC/883/2007  
PCPNNDT REG. No. BILA1019