



DR. SANDIP MAHAJAN MBBS DMRD
CONSULTING RADIOLOGIST
AND SONOLOGIST



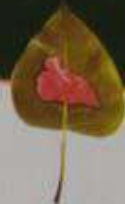

MAHAJAN

DIGITAL X-RAY & ULTRASOUND,
COLOUR DOPPLER,
AND 4D SONOGRAPHY CLINIC

PATIENT NAME: MRS DARSHANI DUDHBARWE
REF BY: DR ADITI GULHANE

26-MAY-23

NUCHAL TRANSLUCENCY SCAN

- Bladder well distended appears normal.
- Uterus is enlarge in size and shows intrauterine single gestational sac with normal decidual reaction.
- Single viable fetus and cardiac activity seen
- CRL measures 62 mm corresponds to gestational age of 12 wk 4 days
- BPD, AC, FL correspond to 12 wk 6 days
- Gestation age by LMP is 13 wk 2 days
- Placenta Posterior extensive, cord insertion on placenta, cord three vessel
- Both renal artery seen
- Heart four chamber
- Stomach bobble seen
- Both lower and upper limb with both foot and hand seen finger and toe anomaly not possible to demonstrate
- Spine well visualized appears normal
- Anterior abdominal wall intact
- Nuchal translucence is 1.03 mm [13TH percentile]
- No evidence of tricuspid regurgitation seen
- Nasal bone seen
- Ductus venous flow is normal
- No evidence of retrochorionic collection seen.
- No evidence of collection seen in cul di sac
- Internal os closed, cx measure 3.4 cm.
- Approximate date of delivery is 02 DEC 2023

RT UT ART PI	LT UT ART PI	PERCENTILE	AVERAGE PI	RESULT
1.86	1.87	73	1.86	NORMAL

- I declare that while undergoing ultrasonography/image scanning on patient neither detected nor disclosed the sex of foetus to anybody in any manner

Signed By
Dr. Sandeep Mahajan

