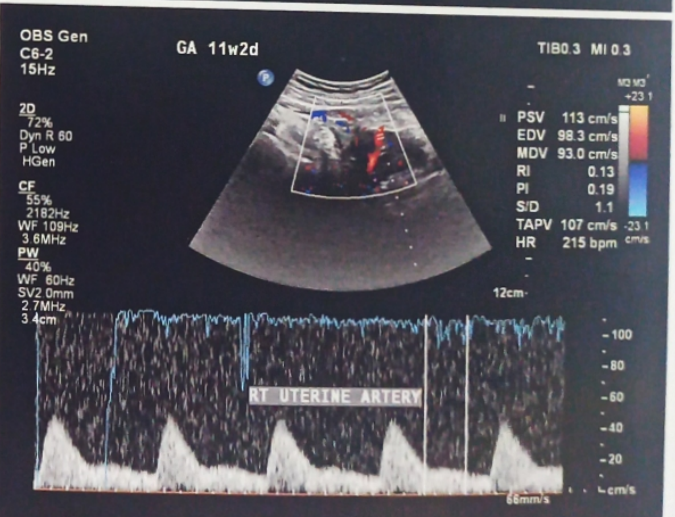
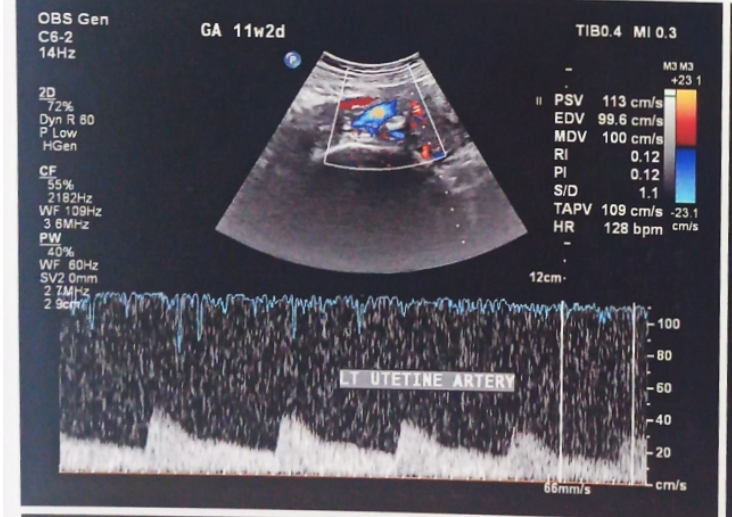






नवोदय सोनोग्राफी सेंटर

102, मोतिया तालाब रोड, भोपाल कैंसर हॉस्पिटल के पास, भोपाल
7067289510, 7999021321

Dr. C.P. Singh

MBBS, DMRD (Radiodiagnosis)

Reg. No.: MP-8474

✉ navodaya.usg@gmail.com

NAME	MRS. ANJALI	AGE/SEX	31Y/F
REF.BY	AIIMS	DATE	30/05/2023

NT/NB SCAN

LMP:12/03/2023

Intra uterine single live pregnancy seen.

Gestation age by LMP: 11Wks 02day. EDD by LMP: 17/12/2023.

Gestation age by USG: 11Wks 04day. EDD by USG: 15/12/2023.

Placenta position :Circumferential, Grade 0.

FETAL PARAMETERS:

CRL : 4.73 11Weeks 4Days.

Liquor : Adequate in all four quadrants.

Fetal stomach, bladder, hands, limbs, umbilical arteries seen.

Spine is normal.

Foetal heart rate :169bts/min, regular

Foetal moments :Present, Normal.

Fetal intracranial structures are normal.

Nuchal translucency is within normal range. (1.3mm)

Internal OS is closed. Interorbital distance is normal.

Nasal bone seen normally. Chin is normal.

No abdominal wall defect.

Vessels	S/D	RI	PI	Remarks
Right Uterine Artery	1.1	0.19	0.19	No early diastolic notch seen
Left Uterine Artery	1.1	0.12	0.12	No early diastolic notch seen

IMPRESSION:

NT-NB scan reveals no gross abnormality.

Single live intrauterine fetus of mean gestation age 11 wks 04day.

Declaration of the doctor/person conducting ultrasound/image scanning:

I, Dr. Chandrapratap Singh (name of the doctor conducting ultrasound) declare that while conducting ultrasound/image scanning on Mrs ANJALI, I have neither detected nor disclosed the sex of fetus to anyone in any manner

[Signature]

Dr. ChandraPratap Singh
Consultant Radiologist
Dr. Chandrapratap Singh
M.B.B.S., D.M.R.D.
Reg. No MP-8474

