

SHIVNANDAN HOSPITAL & TEST TUBE BABY CENTER

Dr. Supriya Tushar Gadade

M.B.B.S. D.A.
Anaesthetist
Reg. No. 2008/08/3162



Dr. Tushar Govind Gadade

M.B.B.S. MS
(Obstetric & Gynecology)
Reg. No. 2005/01/0330

Harikrupa Nagar, Opposite M.E.S. English Medium School, Indapur Road, Baramati, Dist. Pune-413102 Ph. 9158992829

Name of Patient: Mrs. Pooja Rangit Lave

Date: 08/05/23

Address: A/P - Baburdi

Age: 29 years Sex: Female Wt. 73.1 kg Ht. 162 cm BP. 150/100 mmHg

Diagnosis:

■ मी संमती देते की माझी शारिरीक तपासणी, तसेच निदानासाठी लागणारी प्रक्रिया आणि उपचार डॉक्टरांनी व स्टाफ, शिवनंदन हॉस्पिटल यांनी करावी हि संमती देते. ■ कोणत्या औषधाची अॅलर्जी आहे का ? होय ☐ नाही ☒

सही / अंगठा

Lmp. not known

UPP +ve done
at home

Rx

primigravida

ADV

Double
marker

AUCPRM

Tus day fol

30

Tus CCROO

30

Dr. Tushar Govind Gadade
MS (Obstetric & Gynecology)

SHIVNANDAN HOSPITAL & TEST TUBE BABY CENTER

Deshpande Estate, Opposite M.E.S. English Medium School,
Indapur Road, Baramati, Dist. Pune-413102 Ph. 9158992829, 9607992829



Dr. Tushar Govind Gadade

M.B.B.S. MS
(Obstetric & Gynecology)
(Endoscopy & I.V.F. Consultant)

Dr. Supriya Tushar Gadade

M.B.B.S. D.A.
Anaesthetist

Date : 08/05/2023

ULTRA SONOGRAPHY REPORT

Patient Name Mrs. Lave Pooja Ranjit

OPD No : 20233972

Age : 22 Yrs. Sex : Female

Referred By : Dr. Tushar Gadade

L.M.P. : 16/02/2023

E.D.D by L.M.P. : 23/11/2023

GA by L.M.P. : 11 wks 3 days

Indication : Detection and Viability

Uterus is gravid and bulky showing Single Intrauterine gestational sac with surrounding good decidual reaction.

A single normal live fetus with CRL measuring 47 mm mm corresponding to 11 wks 4 days

Fetal cardiac activity is well seen.

No retrochorionic haematoma.

Both OVARIES are normal.

Internal OS is Closed

EDD by calculated gestational age 23/11/2023

IMPRESSION : Single live intrauterine pregnancy of 11 wks 4 days

good decidual reaction

interval growth satisfactory

NT scan normal

Nasal bone seen

NT 1.2 mm

Adv. : F/U for Target scan at 20 cwns

Comments : This sonography is mainly done for screening purpose. All congenital anomalies are not detected on sonography. Some may remain undetected for some cases second opinion is needed for expert sonologist. All measurements subject to statistical variations. Because of foetal position during sonography some foetal part may get hidden and may not be seen. I have neither detected nor disclosed the sex of her foetus to anybody in any manner.


Dr. Tushar Gadade, M.B.B.S.M.S.

मी Lave Pooja Ranjit असे घोषित करते कि अल्ट्रा - सोनोग्राफी / प्रतिमा स्कॅनींग करून मी माझ्या गर्भाचे लिंग जाणून घेऊ इच्छित नाही

I Lave Pooja Ranjit declare that my undergoing ultrasonography / image scanning etc. I do not want to know that sex of my foetus.

Save Girl Child



करणार, या व्दारे असे नमूद करीत आहे की मला प्रसूतिपूर्व निदान चाचण्यांती
ना समजावून देण्यात आली आहे. माझ्या गरोदावस्थेतील
बंधी मी माझी प्रसूतिपूर्व निदान चाचणी करून
आणि प्रसूतिपूर्व चाचण्या
झ्या गरोदावस्थेतील



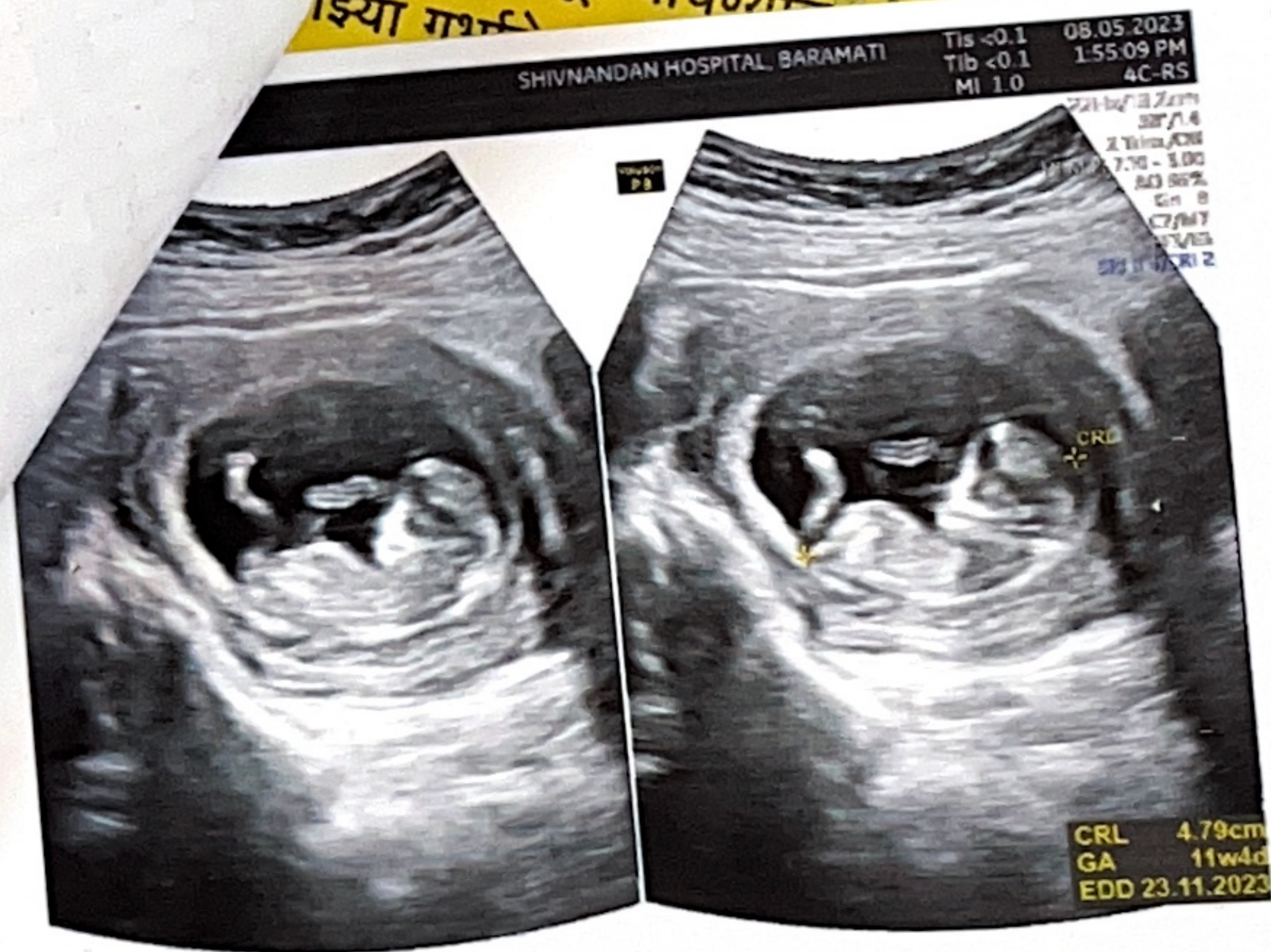

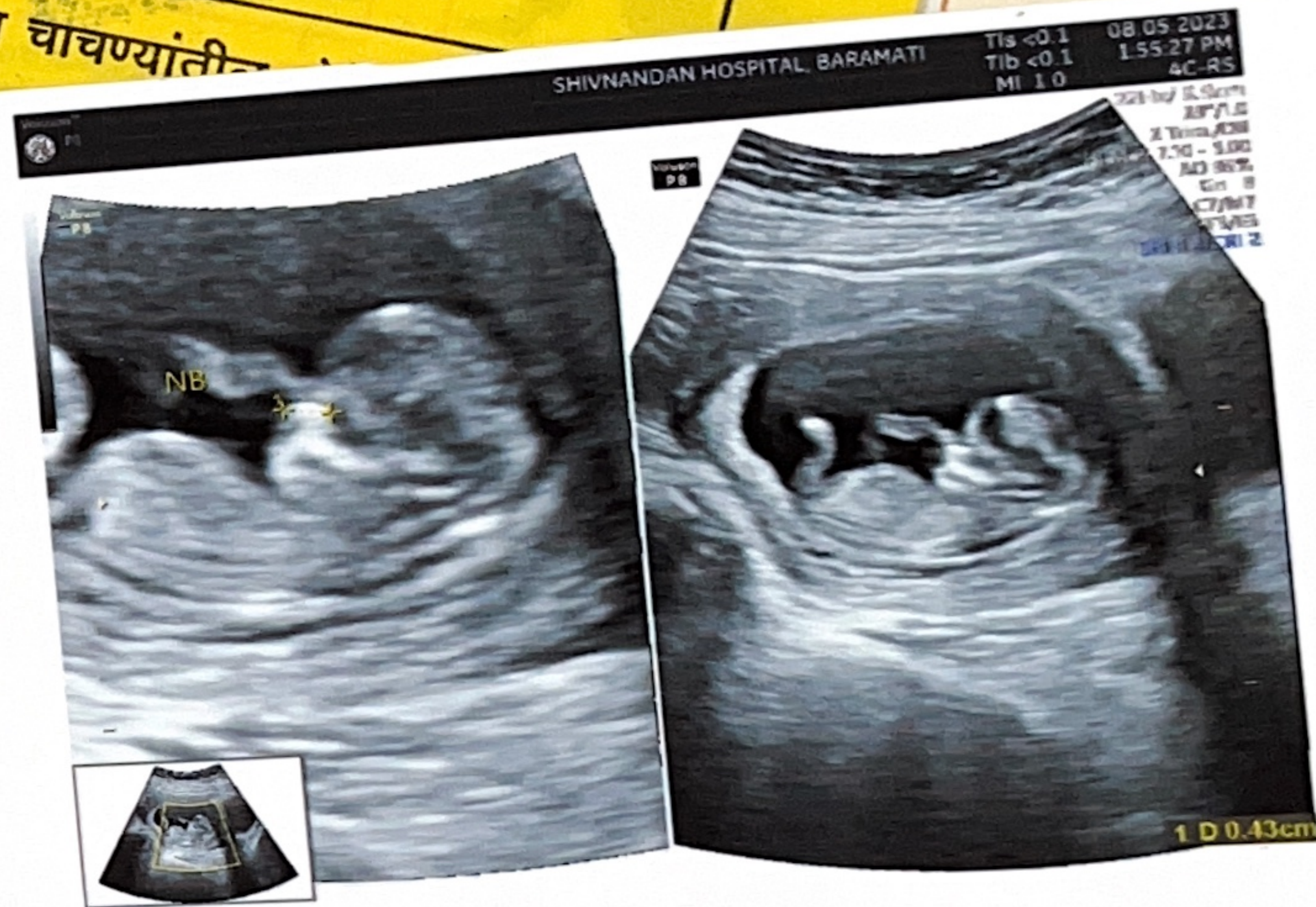

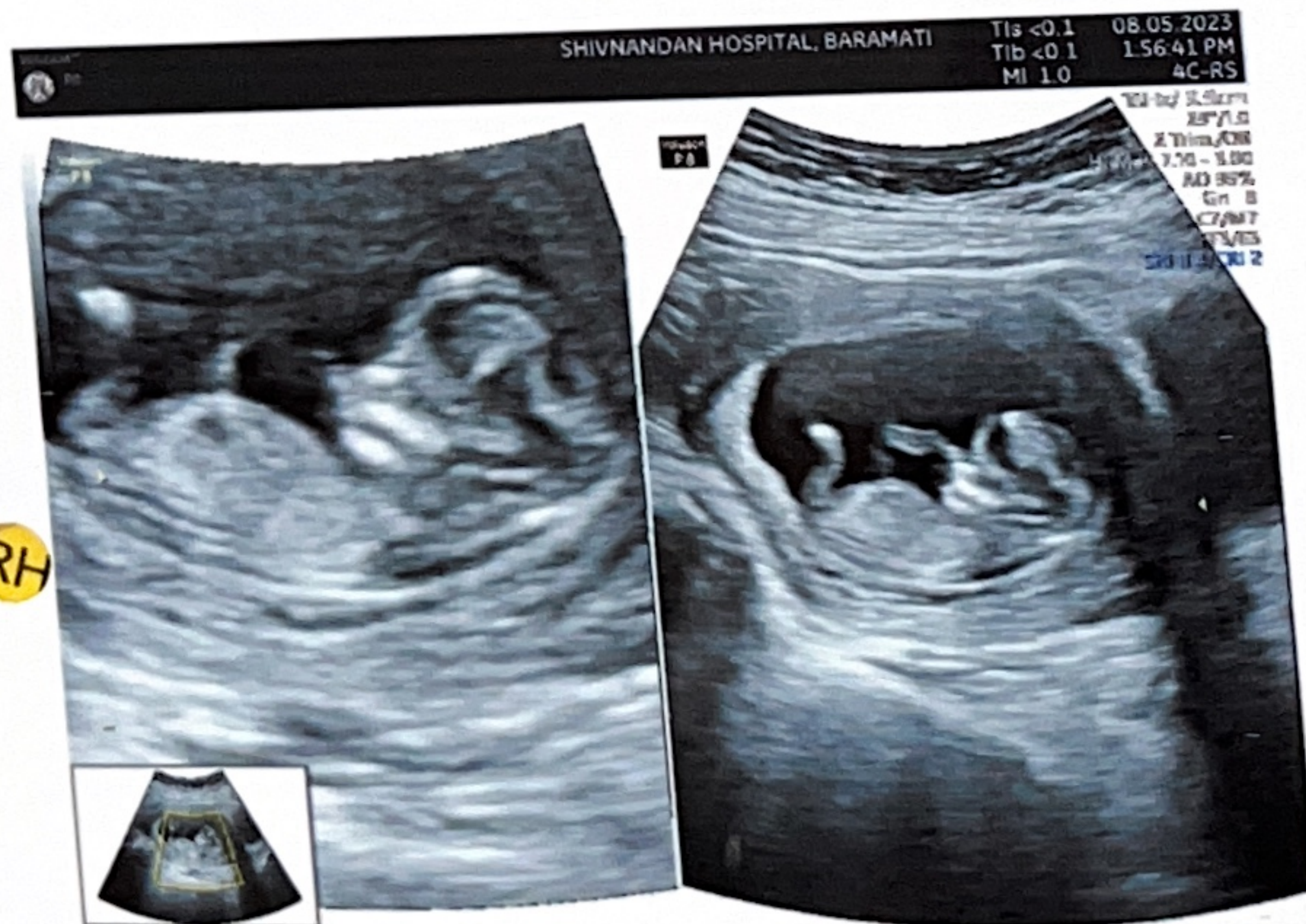

SHIVNANDAN HOSPITAL, BARAMATI

Date of Exam: 08.05.2023 Page: 1 / 10

Exam Type:

Name: LAVHE, POOJA RANJEET DOB: Sex: Female

Pat. ID: VP8802797-23-05-08-12

Perf. Phys. Ref. Phys. Sonogr.

Indication:

LMP	GA(LMP)	11w4d	EDD(LMP)	23.11.2023	G	1	Ab
DOC	GA(AUA)	11w4d	EDD(AUA)	23.11.2023	P		Ec

EFW(Badlock)	Value	Range	Age	Range	GP	Williams
AC/BPD/FL/MC						N/A

2D Measurements	AUA	EFW	Value	mL	m2	m3	Meth.	GP	Age
CRL (Hadlock)			4.79 cm	4.79			avg		28.0% 11w4d

* स्त्री बीज तरा